



# ANIMAL WELFARE COMPLAINT

Complaint No.	Date Entered:		Processe		
AC22-667	May 10, 2022		Robert E	2003 S. (1993 S. (193	20
Referred To:					Due:
TANESHA WILK		Dense Com	Istant Ethed		9, 2022
Norma	Facility o	r Person Comp			License No.:
Name: University of Was	hington		Custome 1016	er No.:	License No.:
Address:	mington		1010	Email Add	ress:
Box 357160					
City:		State:	P	hone No.:	
Seattle			(	206) 543-22	11
		Complainant In	formation		
Name: (b) (6), (b) (7)(C), (b)	(7)(D)		Organiza	ation:	
Address:				Email Add	ress:
City:		State:	(b) (	6), (b) (7)(C), (b)	) (7)(D)
How was the Com	plaint received?				
Email	51				
Details of Compla					
See attached. Rela	ted to complaint AC	22-668.			
Results:					
	conducted at three fac	cilities to addres	s the issues	alleged in th	e complaint. Inspections
					UN 2022, the University
					-29 JUN and 21 JUL
2022. No non-com	pliant items were id	entified. Recom	mend the co	mplaint be c	losed.
Application Kit Pr	ovided.				
Yes: No:	orrada.				
Inspector:					Date:
DIANE FORBES					August 2, 2022
Reviewed By:					Date:
TANESHA WILK	INS				August 3, 2022



**Inspection Report** 

University of Washington	Customer ID: 1016
Box 357160	Certificate: 91-R-0001
Seattle, WA 98195	Site: 002
	UNIVERSITY OF WASHINGTON
	Type: FOCUSED INSPECTION
	Date: 22-JUN-2022

No non-compliant items identified during this inspection.

This inspection and exit interview were conducted with facility representatives.

Prepared By:	TAMILA STOTT		Date:
161 367 1		USDA, APHIS, Animal Care	08-JUL-2022
Title:	VETERINARY MEDICAL OFFICER		
eceived by Title:	Facility Representative		Date:



United States Department of Agriculture Animal and Plant Health Inspection Service Customer: 1016 Inspection Date: 22-Jun-2022

## **Species Inspected**

Cust No	Cert No	Site	Site Name	Inspection
1016	91-R-0001	002	UNIVERSITY OF WASHINGTON	22-JUN-2022

Count	Scientific Name	Common Name
000000	NONE	NONE
000000	Total	

# Research Facility Protocol Selection Worksheet

Legal Name:	University of	Washington
-------------	---------------	------------

Customer Number: <sup>1016</sup>	Certificate Number: <sup>91-R-0001</sup>	Site Number: <sup>002</sup>

Inspection Date: 22JUN2022

Inspection Type: Routine Focused (list areas inspected)

Inspector: Tamila Stott

Reason	as Protocols Were Selected for Review :	How Many Protocols Were Selected
1.	Protocols identified during inspection of concern (select all)	0
2.	Column E protocols ( select all)	0
3.	Protocols with IACUC-approved exemptions/exceptions (select all)	0
4.	Protocols cited as noncompliant and not corrected during the last inspection (select all)	0
5.	<ul> <li>Additional Protocols Selected:</li> <li>a. If &lt;5 remaining protocols, select all remaining:</li> <li>b. If &gt;5 remaining protocols, select 5 additional protocols: <ol> <li>Protocol for each regulated species and/or,</li> <li>Protocols involving high risk procedures (see Chapter 7, Animal Welfare Inspection Guide for guidance):</li> </ol> </li> </ul>	0
Т	otal Protocols Selected and Reviewed	This inspection focused only on animal health records in response to a complaint.

\*Note: Protocol selection guidance applies to protocols which have been initially approved, or have had significant changes approved, since the last inspection. For protocols reviewed by an Animal Care Veterinary Medical Officer within the last year, professional judgment should be used in determining whether another review is necessary.

Version 2/11/19



# **Inspection Report**

University of Washington Customer ID: 1016 Box 357160 Certificate: 91-R-0001 Seattle, WA 98195 Site: 001 UNIVERSITY OF WASHINGTON Type: FOCUSED INSPECTION Date: 28-JUN-2022

No non-compliant items identified during this inspection.

This inspection and exit interview were conducted with Facility Representatives.

Prepared By:	MICHAEL SCHNELL		Date:
Title:	VETERINARY MEDICAL OFFICER	USDA, APHIS, Animal Care	28-JUL-2022
Received by Title:	Attending Veterinarian	Page 1 of 1	Date: 28-JUL-2022

Page 1 of 1

Obtained by Rise for Animals. Uploaded to Animal Research Laboratory Overview (ARLO) on 01/09/2023



United States Department of Agriculture Animal and Plant Health Inspection Service

Customer: 1016 Inspection Date: 28-Jun-2022

## **Species Inspected**

Cust No	Cert No	Site	Site Name	Inspection
1016	91-R-0001	001	UNIVERSITY OF WASHINGTON	28-JUN-2022

Count	Scientific Name
000000	NONE
000000	Total

Common Name NONE



Animal and Plant Health Inspection Service

**Animal Care** 

Fort Collins Office 2150 Centre Avenue Building B, 3W11 Fort Collins, CO 80526 Phone: 970-494-7478 May 10, 2022

Dear Complainant,

Thank you for your correspondence dated May 10, 2022. We are reviewing your concerns and assigned tracking number AC22-667. Please allow us enough time (30 to 60 days) to thoroughly look into your concerns. You may submit a request to the Animal and Plant Health Inspection Service (APHIS) Freedom of Information Act (FOIA) office to obtain any publicly available information regarding our review.

FOIA Requests can be submitted three ways:

- 1. Web Request Form: https://efoia-pal.usda.gov/App/Home.aspx
- 2. Fax: 301-734-5941
- 3. US Mail:

USDA- APHIS- FOIA 4700 River Road, Unit 50 Riverdale, MD 20737

Should you have any questions regarding the APHIS FOIA process or need assistance using the Web Request Form please contact the APHIS FOIA office at 301-851-4102.

Animal Care is a program within the U.S. Department of Agriculture (USDA) that directs activities to ensure compliance with and enforcement of the Animal Welfare Act and the Horse Protection Act. Animal Care establishes standards of humane treatment for regulated animals and monitors and achieves compliance through inspections, enforcement, education, and cooperative efforts under the Acts.

Please be assured that we will look into your concern(s) and take appropriate action(s).

Thank you for your interest into the humane treatment of these animals.

Sincerely,

Elizabeth Goldentyer, D.V.M. Deputy Administrator USDA, APHIS, Animal Care

AN INTERNATIONAL ORGANIZATION DEDICATED TO PROTECTING THE RIGHTS OF ALL ANIMALS.

May 10, 2022

Betty J. Goldentyer, D.V.M. Deputy Administrator USDA-APHIS-Animal Care 4700 River Rd. Riverdale, MD 20737

Robert M. Gibbens, DVM Director, Animal Welfare Operations USDA, APHIS, Animal Care 2150 Centre Avenue, Bldg. B Ft. Collins, CO 80526

Via e-mail: <u>Betty.J.Goldentyer@usda.gov</u>; <u>robert.m.gibbens@usda.gov</u>

Dear Drs. Goldentyer and Gibbens:

I am writing on behalf of People for the Ethical Treatment of Animals to request that the U.S. Department of Agriculture (USDA) Animal and Plant Health Inspection Service (APHIS) investigate possible violations of the Animal Welfare Act (AWA) related to the treatment of monkeys held in colonies managed by the University of Washington (UW; 91-R-0001) and the affiliated Washington National Primate Research Center (WaNPRC). It appears that monkeys were mistreated at both WaNPRC sites—Seattle, Wash. (Site 001) and Mesa, Ariz. (Site 002); and that monkeys who were held in WaNPRC's Specific Pathogen Free (SPF) colony at the New Iberia Research Center (NIRC), which is part of the University of Louisiana at Lafayette (ULL; 72-R-0007) also suffered as a result of noncompliance with federal animal welfare regulations.

In response to a Washington public records request submitted to the University of Washington in October 2021, requesting all WaNPRC final necropsy and pathology reports for primates for a period of four years, PETA received nearly 800 necropsy reports. A review of these documents revealed that husbandry and veterinary staff failed to act in accordance with current established veterinary procedures or even demonstrate a basic level of competence; pathologists failed to adequately pursue diagnoses in experimental and colony animals; and investigators failed to probe underlying, undetected, and/or unintended infections which could impact the scientific integrity of the experimental model and have broader repercussions for the research and breeding colonies. It appears to us that the practices evident in the necropsy reports may constitute violations of Animal Welfare Regulations (AWRs), including:

- Failure to maintain a program of adequate veterinary care [9 C.F.R. §2.33];
- 2. Failure to ensure that monkeys are adequately fed [9 C.F.R. §3.82(b)]; and

PEOPLE FOR THE ETHICAL TREATMENT OF ANIMALS

PCTA

### Washington

1536 16th St. N.W. Washington, DC 20036 202-483-PETA

### Los Angeles

2154 W. Sunset Blvd. Los Angeles, CA 90026 323-644-PETA

Norfalk 501 Front St. Norfalk, VA 23510 757-622-PETA

Info@peta.org PETA.org

### Entities:

- \* PETA Asic
- PETA India
- PETA France
- \* PETA Australia
- · PETA Germany
- · PETA Switzerland
- · PETA Netherlands
- · PETA Foundation (U.K.)

3. Failure to ensure that only compatible monkeys are caged together [9 C.F.R. §3.81(a)(3)].

Section 2.33(b) of the AWRs states: "Each research facility shall establish and maintain programs of adequate veterinary care." The regulation further specifies that adequate care includes the "availability of appropriate facilities, personnel, equipment, and services," "use of appropriate methods to prevent, control, diagnose, and treat diseases and injuries," "[d]aily observation of all animals to assess their health and well-being," "a mechanism of direct and frequent communication [to veterinary staff] ... on problems of animal health, behavior, and well-being," and "adequate pre-procedural and post-procedural care in accordance with current established veterinary medical and nursing procedures."

Also, Section 3.82(a) of the AWRs states: "The diet for nonhuman primates must be appropriate for the species, size, age, and condition of the animal, and for the conditions in which the nonhuman primate is maintained, according to generally accepted professional and husbandry practices and nutritional standards. The food must be clean, wholesome, and palatable to the animals. It must be of sufficient quantity and have sufficient nutritive value to maintain a healthful condition and weight range of the animal and to meet its normal daily nutritional requirements." And Section 3.82(b) of the AWRs states: "Nonhuman primates must be fed at least once each day except as otherwise might be required to provide adequate veterinary care. Infant and juvenile nonhuman primates must be fed as often as necessary in accordance with generally accepted professional and husbandry practices and nutritional standards, based upon the animals' age and condition."

However, WaNPRC has consistently failed to ensure that the environment that their infants are born into is safe and healthy. Infant pigtailed macaques born in the WaNPRC SPF colonies suffered with poor body condition, diarrhea, lethargy, dehydration and ultimately death. Despite the well-known consequences that diarrhea and diseases of the gastrointestinal tract present for animal health and scientific rigor,<sup>1</sup> there is no indication that WaNPRC took meaningful measures to prevent, control or diagnose the etiology of illnesses that caused severe suffering and death among the most vulnerable monkeys in the WaNPRC colonies. A recent award-winning expose of the WaNPRC breeding facility (Site 002) in Mesa documented 47 pigtailed macaque deaths, including multiple infants in this facility.<sup>2</sup>

# A. Pathology reports attribute 25 infant monkey deaths to starvation, diarrhea, hypoglycemia, pneumonia and/or failure to nurse

 On January 3, 2018, at WaNPRC's SPF colony at NIRC, a 27-day-old female pigtailed macaque identified as Z17324 was found dead with poor body condition, malnourished, and possibly immunocompromised. The necropsy report stated that abscesses in her colon were likely bacterial in origin and could be attributed to *Shigella, Campylobacter, Salmonella, Yersinia sp* and others. However, no definitive identification of an etiologic agent was undertaken.<sup>3</sup>

<sup>&</sup>lt;sup>1</sup> Johnson AL, Keesler RI, Lewis AD, Reader JR, Laing ST. Common and Not-So-Common Pathologic Findings of the Gastrointestinal Tract of Rhesus and Cynomolgus Macaques [published online ahead of print, 2022 Apr 1]. *Toxicol Pathol*. 2022;1926233221084634. doi:10.1177/01926233221084634

<sup>&</sup>lt;sup>2</sup> Arizona Republic wins National Headliner Award for monkey farm series (azcentral.com)

<sup>&</sup>lt;sup>3</sup> Ex. 1

- 2. On June 15, 2018, at WaNPRC Site 002, a five-day-old male pigtailed macaque identified as Z18123 and with a body condition score of 1.5/5 was found dead in his mother's arms. The mother was housed in a breeding group compound that had been receiving Fluconazole treatments since 2016 as part of an effort to mitigate Coccidioidomycosis infections that were rampaging through the colony. Necropsy report states that the infant died due to "severe ... pneumonia" "that almost certainly was of bacterial origin." No definitive identification of an etiologic agent was made.<sup>4</sup>
- 3. On August 23, 2018, at WaNPRC's SPF colony at NIRC, a six-day-old newborn male pigtailed macaque identified as Z18160 was noted to be lethargic; clinical notes on the necropsy do not indicate whether treatment was offered. The infant was found dead the next day. The suggested cause of death was "inadequate nursing." No attempt at identifying an etiological agent was made.<sup>5</sup>
- 4. On August 24, 2018, at WaNPRC's SPF colony at NIRC, a two-day-old newborn male pigtailed macaque identified as Z18146 was noted to be dehydrated. The infant was found dead the next day. The suggested cause of death was "hypoglycemia from inadequate nursing." The newborn's body was severely autolyzed, precluding a comprehensive necropsy.<sup>6</sup>
- 5. On November 7, 2018, at NIRC, a female pigtailed macaque newborn identified as Z18205 was abandoned by her mother and moved to the nursery. An attempted reintroduction failed and the infant was returned to the nursery. By day 4 the infant, presumably being maintained in the nursery, was dead. The cause of death was noted as inanition. No definitive identification of an etiologic agent was made.<sup>7</sup>
- 6. On November 29, 2018, at WaNPRC Site 002, a less than one month-old infant pigtailed macaque identified as Z18197 was found dead in the nursery. Two days after birth the infant had been removed from his mother and found to be positive for *Enteropathogenic E.coli*. Over the next three weeks, the infant was shuffled back and forth between the nursery and his mother as his physical condition fluctuated. On November 29, 2018, he was again removed from his mother and placed in a nursery cage with a self-feeding bottle. He was found dead that evening after consuming 62 ml of formula. The necropsy report concluded, "Proximal cause of death was acute, severe aspiration pneumonia," and histology also found severe pancreatitis, likely from "a past adenoviral infection." No definitive identification of an etiologic agent was made.<sup>8</sup>
- 7. On January 2, 2019, at WaNPRC's SPF colony at NIRC, a six-day-old male pigtailed macaque identified as Z18230 was found dead in the SPF enclosure. The necropsy report identified pyogranulomatous colitis (severe inflammatory bowel disease) and inanition. The differential diagnosis included *Shigella, Campylobacter, Salmonella, Yersinia sp* and others as possible sources, but no definitive identification of an etiologic agent was made.<sup>9</sup>
- 8. On January 5, 2019, at WaNPRC's SPF colony at NIRC, a three-week-old male pigtailed macaque identified as Z18226 was found dead in the WaNPRC SPF enclosure. The necropsy report suggests that inanition and hypoglycemia led to the infant's death, and the presence of hypoplastic lymph nodes was indicative of developing secondary

- <sup>7</sup> Ex. 5
- <sup>8</sup> Ex. 6

<sup>&</sup>lt;sup>4</sup> Ex. 2

<sup>&</sup>lt;sup>5</sup> Ex. 3

<sup>&</sup>lt;sup>6</sup> Ex. 4

<sup>&</sup>lt;sup>9</sup> Ex. 7

immunosuppression. The infant's body was severely autolyzed, precluding a histological evaluation of the gastrointestinal tract.<sup>10</sup>

- 9. On January 14, 2019, at WaNPRC's SPF colony at NIRC, a newborn male pigtailed macaque identified as Z19030 was found dead in the SPF enclosure. No cause of death was provided for this monkey who lived for less than 24 hours—although the necropsy report simply speculated that the infant's large size suggested a difficult delivery that could "result in a weak infant unable to suckle properly."<sup>11</sup>
- 10. On February 24, 2019, at WaNPRC's SPF colony at NIRC, a newborn infant pigtailed macaque identified as Z18231 was found dead in the SPF colony. The necropsy report speculated, "Hypoglycemia from inadequate nursing is a possible cause of demise and is common in this age group." However, no definitive cause of death was provided for this 900-gram neonate.<sup>12</sup>
- 11. On February 26, 2019, at WaNPRC Site 002, a 2.5-week-old infant pigtailed macaque identified as Z19049 was found dead in the enclosure with multiple wounds. The necropsy did not definitively determine whether the wounding was pre- or post-mortem. The histological findings at necropsy included necrotizing pneumonia due to "acute aspiration pneumonia" associated with "foreign material and mixed bacteria." However, no definitive identification of an etiologic agent was made.<sup>13</sup>
- 12. On May 5, 2019, at WaNPRC Site 002, a one-week-old male pigtailed macaque identified as Z19106 was found dead in a group enclosure. The clinical history notes that three days prior to the infant's death he and his mother were examined. The infant was noted to be nursing and gripping well. The mother's exam revealed "no evidence of dehydration and excellent milk production." On the day of the exam (5/2) the infant was treated with SQ fluids to correct an estimated 3% dehydration. Mother and infant were observed over the next two days (5/3 and 5/4). The infant was nursing and the clinical history notes that both mother and infant "appeared normal during treatments for that social group". On the morning of May 5<sup>th</sup> the infant was found dead in the enclosure and the mother was noted as lethargic with sunken eyes and had diarrhea. A fecal from the mother was sent for Biofire screening but results were not noted in the necropsy report. The necropsy report concluded that gross and histological findings from the infant were "consistent with developing inanition" and cause of death for the infant was listed as "hypoglycemia and dehydration, due to inadequate suckling." Inanition is not an acute process-but this infant went from "appeared normal" to dead in less than 12 hours. There is an apparent lack of diagnostic rigor, particularly given that this infant was part of a group that was "receiving treatment" for an unspecified condition and the infant's mother experienced a sudden decompensation.14
- 13. On July 16, 2019, at WaNPRC's SPF colony at NIRC, a one-week-old male pigtailed macaque identified as Z19187 was found lethargic in the enclosure. He was removed to the nursery for supportive care, but was found dead the next day. The necropsy report indicated severe, pyogranulomatous infiltrates in the infant's lungs. Coccobacilli are noted, but no definitive identification of an etiologic agent was made.<sup>15</sup>

<sup>&</sup>lt;sup>10</sup> Ex. 8

<sup>&</sup>lt;sup>11</sup> Ex. 9

<sup>&</sup>lt;sup>12</sup> Ex. 10

<sup>&</sup>lt;sup>13</sup> Ex. 11

<sup>&</sup>lt;sup>14</sup> Ex. 12

<sup>&</sup>lt;sup>15</sup> Ex. 13

- 14. On August 4, 2019, at WaNPRC's SPF colony at NIRC, a three-day-old male pigtailed macaque identified as Z19202 was found dead. The necropsy report determined that the infant's lungs had "severe, multifocal and coalescing, effacing suppurative infiltrate in all airways." Coccobacilli bacteria were also noted, but not typed. Death was attributed to "pneumonia that was of bacterial origin."<sup>16</sup>
- 15. On August 27, 2019, at WaNPRC's SPF colony at NIRC, a two-day-old male pigtailed macaque identified as Z19214 was abandoned by his mother. Staff removed him to the nursery, but he died during the night. The necropsy report documented "umbilical abscess with rod to mixed bacteria." However, the cause of death was inconclusive with "hypoglycemia secondary to abandonment [being] suspect." No definitive identification of an etiologic agent was made.<sup>17</sup>
- 16. On October 22, 2019, at WaNPRC Site 002, a four-day-old infant pigtailed macaque identified as Z19260 was moved with his mother from their breeding group enclosure to a single cage for monitoring after the infant was noted to be thin. Eight days later on October 30, 2019, the infant's body condition score was 1/5, he had superficial wounds, fecal staining, and was 10% dehydrated. The infant was moved to the nursery, but his condition deteriorated and he died the next day. The necropsy report indicated that the infant died due to typhlocolitis. The differential diagnosis included *Shigella, Campylobacter, Salmonella, Yersinia sp* and others as possible sources, but no definitive identification of an etiologic agent was made.<sup>18</sup>
- 17. On February 9, 2020, at WaNPRC's SPF colony at NIRC, a newborn (sex unknown) pigtailed macaque identified as Z20022 was found dead. Necropsy significant findings suggest inanition with evidence of immunosuppression that likely was secondary to inanition. No attempt at identifying an etiological agent was made.<sup>19</sup>
- 18. On December 31, 2020, at WaNPRC Site 002, a 1.5-month-old female pigtailed macaque identified as Z20186 was noted with chronic weight loss, dehydration and diarrhea; she died following cardiac arrest. At death her body condition score was 1.5/5. Necropsy notes that the proximal cause of death was "likely fluid and electrolyte loss and toxemia/septicemia due to the severe colitis." The differential diagnosis included *Shigella, Campylobacter, Salmonella, Yersinia sp* and others as possible sources, but no definitive identification of an etiologic agent was made.<sup>20</sup>
- 19. On January 21, 2021, at WaNPRC Site 002, 3-day-old female pigtailed macaque identified as Z21003, was found dead in her mother's arms. Gross necropsy notes: "Suspect cause of death was due to failure to nurse and resultant hypoglycemia. Dam is doing well. Tissues/organs will not be evaluated histologically unless the dam develops clinical signs." [Emphasis added.] There is an apparent lack of diagnostic rigor. No attempt at identifying an etiological agent was made.<sup>21</sup>
- 20. On May 11, 2021, at WaNPRC Site 002, a 1-month-old female pigtailed macaque identified Z20158 who was noted to have a history of difficulty breathing was euthanized following significant decompensation and seizure. Necropsy notes: "Severe, multifocal, suppurative to pyogranulomatous pneumonia" "of probable bacterial etiology" and moderate, multifocal, suppurative colitis, also of "likely bacterial" origin. The differential diagnosis included

<sup>&</sup>lt;sup>16</sup> Ex. 14

<sup>&</sup>lt;sup>17</sup> Ex. 15

<sup>&</sup>lt;sup>18</sup> Ex. 16

<sup>&</sup>lt;sup>19</sup> Ex. 17

<sup>&</sup>lt;sup>20</sup> Ex. 18

<sup>&</sup>lt;sup>21</sup> Ex. 19

*Streptococcus pneumoniae* or other agents such as *Klebsiella pneumoniae* as possible sources of for the severe pneumonia and *Shigella, Campylobacter, Salmonella, Yersinia sp* and others as possible sources for the colitis, but no definitive identification of an etiologic agent was made.<sup>22</sup>

- 21. On May 27, 2021, at WaNPRC Site 002, an infant male pigtailed macaque, identified as Z21094, was found dead in a nursery isolette. The infant had been delivered by C-section less than 48 hours earlier and was rejected by his mother and surrogates. Necropsy notes severe, multifocal, fibrinosuppurative to pyogranulomatous pneumonia and vasculitis which the pathologists attribute to bacterial sepsis. No definitive identification of an etiologic agent was made.<sup>23</sup>
- 22. On June 2, 2021, at WaNPRC Site 002, 20-day-old female pigtailed macaque identified as Z21088, was observed seizing in a breeding group enclosure in which she was held with her mother. The infant was removed and treatment was attempted following the observation of severe abdominal bloat and foul-smelling, liquid feces. The infant was euthanized that evening after another seizure was observed. Necropsy noted pneumonia, colonic crypt abscesses and severe diarrhea. The cause of the seizures could not be determined histologically. No definitive identification of an etiologic agent was made.<sup>24</sup>
- 23. On June 28, 2021, at WaNPRC Site 002, a newborn male pigtailed infant less than 12 hours old and identified as Z21109 was discovered dead in the enclosure with his mother. External injuries to the infant's head, chest, and genitals were noted on gross exam and hypothesized to have occurred after death. The pathologist concluded: "Lack of lesions in concert with history and gross findings suggest hypoglycemia (secondary to inadequate suckling) as cause of demise." in this neonate who was less than 12 hours old.<sup>25</sup>
- 24. On July 1, 2021, at WaNPRC Site 002, 5-day-old female pigtailed macaque identified as Z21108, with poor maternal handling and care was moved to the nursery after developing diarrhea and dehydration. In the nursery the animal deteriorated rapidly. Necropsy notes pyogranulomatous pneumonia "of probable bacterial etiology" and pyogranulomatous colitis. The differential diagnosis included *Shigella, Campylobacter, Salmonella, Yersinia sp* and others as possible sources, but no definitive identification of an etiologic agent was made. **This was the fifth dead infant at Site 002 within seven weeks.**<sup>26</sup>
- 25. On August 17, 2021, at WaNPRC Site 002, a newborn male pigtailed macaque identified as Z21145, who was less than 12 hours old was found dead; listed cause of death was hypoglycemia. No attempt at identifying an etiological agent was made. Inanition is not an acute process. There is an apparent lack of diagnostic rigor, particularly given that during the last three months multiple infants in this colony had died unexpectedly.<sup>27</sup>

These 25 incidents of infant pigtailed macaques found dead in enclosures, cages and/or nurseries detail a pattern of WaNPRC veterinarians/pathologists failing to determine what etiological agents and/or environmental factors were contributing to the wasting, inanition, diarrhea and death ravaging the WaNPRC SPF pigtailed macaque colonies. The frequent copy and paste diagnoses of "inanition, dehydration and hypoglycemia from inadequate nursing" and infections which "were probably bacterial in origin," with common agents including *Shigella, Campylobacter, Salmonella,* 

<sup>&</sup>lt;sup>22</sup> Ex. 20

<sup>&</sup>lt;sup>23</sup> Ex. 21

<sup>&</sup>lt;sup>24</sup> Ex. 22

<sup>&</sup>lt;sup>25</sup> Ex. 23

<sup>&</sup>lt;sup>26</sup> Ex. 24

<sup>&</sup>lt;sup>27</sup> Ex. 25

*Yersinia* sp and others represents a lack of diagnostic rigor and common sense. In particular, infants less than 24 hours old are unlikely to die from dehydration, hypoglycemia and inanition UNLESS there is an underlying condition that prevented the infant from nursing.

As the USDA is aware, Coccidiodiomycosis has been detected in WaNPRC monkeys.<sup>28</sup> Additionally, a recent OLAW investigation revealed that WaNPRC claims monkeys at Site 002 routinely undergo screening for *Coccidioides* and if its research or breeding monkeys "*show clinical signs of a possible infectious disease, they may be tested for Campylobacter, Shigella, Salmonella, Cryptosporidium and Vibrio by multiplex PCR or culture and treated as appropriate.*"<sup>29</sup> That WaNPRC acknowledges the presence of pathogens in its colonies and in some of the necropsies above either explicitly or implicitly indicate that Coccidiodiomycosis is impacting the infants' dam—see #2 (Z18123: "*This particular group has been on fluconazole treated feed since March 2016*"); #12 (Z19106: "*The dam and infant appeared normal during treatments for that social group on 5/3/19 and 5/4/19*"); and #19 (Z21003: "*Tissues/organs will not be evaluated histologically unless the dam develops clinical signs*")—yet fail to conduct comprehensive necropsies/histopatholgies, PCR, cultures, and/or strain typing which would allow them to make a definitive identification of the etiologic agent is inconceivable. This is not only a violation of AWR 9 C.F.R. §2.33; the failure to identify and control these infections increases the risk to public health and further undermines the reliability and utility of these monkeys as biomedical models.

*Coccidioides, Shigella, Campylobacter, Salmonella, and Yersinia* sp were not the only infectious agents that were circulating in the WaNPRC colonies during the first 7 months of 2021 during which multiple infants died. On June 20, 2021, at WaNPRC Site 002, a 14 year-old female pigtailed macaque, J06251, was found collapsed in her enclosure; emergency treatment failed to improve her condition and she was euthanized.<sup>30</sup> Gross necropsy revealed severe bacterial gastroenteritis with sepsis and toxemia, granulomatous myocarditis and cancer in her lungs. Histology comments suggest that the myocarditis could be related to undetected Chagas disease or some other unknown process. A gram stain was done and copious gram positive cocci in clusters and chains were observed. Strikingly, another pigtail, Z20164, who was less than a year old and in poor body condition—*and who shared the enclosure with J06251*—died ten days later.<sup>31</sup> She also "succumbed to a similar process with a severe meningitis with similar cocci bacteria and with growth from heart blood of 4+ *Staphylococcus aureus* and 2+ growth of viridans group *Streptococcus* sp. S. *aureus* is the suspect pathogen in both of these cases with less likely the pathogen being *Streptococcus* sp." **However, there is no indication that a definitive etiologic agent was identified in either monkey.** 

The necropsy reports produced by WaNPRC do not provide enclosure identification information. Therefore, it is not possible to know if there are epizootiological patterns of disease in the WaNPRC colonies, despite WaNPRC's claim to OLAW that "...no trends related to cause of death have been identified."<sup>32</sup>

<sup>30</sup> Ex. 28

<sup>32</sup> Ex. 30

<sup>&</sup>lt;sup>28</sup> Ex. 26

<sup>&</sup>lt;sup>29</sup> Ex. 27

<sup>&</sup>lt;sup>31</sup> Ex. 29

Arguably, infants are the **most vulnerable** monkeys in the WaNPRC colonies. Certainly, within the WaNPRC breeding colonies, infants are the **most valuable**. WaNPRC has two NIH grants— P51OD010425 and U42OD011123—that support the production of SPF pigtailed macaques who are then sold to experimenters. WaNPRC has stated that it costs approximately \$15,000 to produce a pigtailed macaque and they are sold for approximately \$13,000. Despite both the financial incentive and regulations, WaNPRC has consistently failed to ensure that the environment that their infants are born into is safe and healthy.

## B. Failure to fully investigate cause of death

Dozens of the 2018-2021 necropsy reports that PETA received and reviewed stated explicitly that histological evaluation of the monkey's tissues was not conducted—precluding WaNPRC's ability to properly diagnose underlying conditions, identify pathogens that could be interfering with experiments, and prevent any such pathogens from running rampant through the monkey populations at the facility. Below we have included just 10 examples, highlighting that multiple investigators, multiple studies and multiple excuses are listed in the necropsy reports. We trust that your investigation will document all instances in which histology is not conducted at the WaNPRC.

- On March 14, 2018, at WaNPRC Site 001, a 13-year-old female pigtailed macaque identified as T04352 and assigned to investigator (b) (6), (b) (7)(C) protocol, "Mn model development: Gonorrhea and Chlamydia infection and URT imaging by PET"—died. However, the cause of death was not determined. The necropsy report simply offered: "Histology was not requested due to lack of funding."<sup>33</sup>
- 2. On June 14, 2018, at WaNPRC Site 001, a seven-year-old rhesus macaque—identified as A16236 and assigned to investigator (b) (6). (b) (7)(C) protocol, "Optimization of a therapeutic HIV/SIV multi-antigen DNA vaccine"—died. The monkey had been inoculated with SIV Delta 8670 in November 2016. The necropsy report noted generalized lymphadenomegaly. Initially it was noted that histology was pending on representative tissues/organs preserved in formalin. However, on June 18, 2018, histology was canceled and the report was finalized.<sup>34</sup>
- 3. On August 23, 2018, at WaNPRC Site 001, a rhesus macaque —identified as Z17122 and assigned to **b** (6). (b) (7)(C) protocol, "Probiotic use as an adjuvant in HIV vaccine"—died. This animal had been challenged repeatedly intrarectally with SHIV.C.CH505.375H.dCT beginning in March 2018. The necropsy report stated that "there was no gross evidence of significant disease." Also: "Tissues/organs acquired as per research protocol. Histology not requested."<sup>35</sup>
- 4. On March 28, 2019, at WaNPRC Site 001, a seven-year-old pigtailed macaque—identified as A11230 and assigned to investigato (b) (6). (b) (7)(6) protocol, "Evaluation of SIV co-infection on ZIKV pathogenesis in pig-tailed macaques"—died. The monkey had been inoculated with Zika virus on March 4, 2019. The necropsy report noted that histology was pending; this was later cancelled.<sup>36</sup>
- 5. On April 24, 2019, at WaNPRC Site 001, a macaque—identified as Z15384 and assigned to (b) (6), (b) (7)(C) protocol, "Prophylactic SHIV vaccine in NHP"—died. This animal had been

<sup>&</sup>lt;sup>33</sup> Ex. 31

<sup>&</sup>lt;sup>34</sup> Ex. 32

<sup>&</sup>lt;sup>35</sup> Ex. 33

<sup>&</sup>lt;sup>36</sup> Ex. 34

inoculated intrarectally with SHIV in March 2019. The necropsy report indicated that "tissues/organs [were] acquired as per research protocol." However, the report also states: "Histology is declined."<sup>37</sup>

- On April 30, 2019, at WaNPRC Site 001, a five-year-old rhesus macaque—identified as Z13327 and assigned to (b) (6). (b) (7)(C) protocol, "Prophylactic SHIV vaccine in NHP"—died. The monkey had been inoculated intrarectally with SHIV in March 2019. However, the necropsy report stated: "Histology is declined."<sup>38</sup>
- 7. On October 30, 2019, at WaNPRC Site 001, a 2.6-year-old long-tailed macaque— identified as Z17071 and assigned to investigator (b) (6). (b) (7)(C) protocol, "Developmental neurotoxicity of domoic acid"—died. The necropsy report noted that the monkey's lungs were mildly erythematous and congested. However, histopathology was not requested.<sup>39</sup>
- 8. On May 7, 2020, at WaNPRC Site 001, a five-year-old female rhesus macaque—identified as A19122 and assigned to (6). (6). (7)(C) protocol, "Prophylactic SIV Vaccines and Optimization of different Adjuvant combinations in NHP"—died. The macaque had been vaccinated multiple times and then challenged intrarectally four times with SIV starting in January 2020. The animal's clinical history noted that she had developed moderate reduction in CD4+ lymphocytes. However, the necropsy report stated: "Histology is not requested."<sup>40</sup>
- 9. On June 15, 2020, at WaNPRC Site 001, a rhesus macaque—identified as Z12209 and assigned to investigator (b) (6), (b) (7)(C) "Donor Pool" project—died. The animal's clinical history noted abnormal blood, and the necropsy report noted moderate, bilateral, caudal hydrocephalus. However, histology was not requested.<sup>41</sup>
- 10. On June 16, 2020, at WaNPRC Site 001, a five-year-old rhesus macaque—identified as A19120 and assigned to investigator protocol, "Prophylactic SIV Vaccines and Optimization of different Adjuvant combinations in NHP"—died. The monkey had been vaccinated multiple times and then challenged intrarectally six times with SIV starting in February 2020. The necropsy report stated that the monkey had "multiple missing digits that are healed over." Histology was not performed.<sup>42</sup>

# C. Failure to observe during surgeries or procedures that foreign objects were being left in monkeys

Many of the necropsy reports reviewed by PETA documented the discovery—during necropsy—of surgical sponges, syringe needles, and catheters that had been left in monkeys' bodies during procedures. WaNPRC's failure to identify these items while the monkeys were alive suggests that employees failed to conduct careful daily observations to ensure the health and well-being of monkeys. These failures would have contributed to the pain, discomfort, and distress experienced by the monkeys.

1. On December 12, 2019, at WaNPRC Site 001, a three-year-old female rhesus macaque identified as A19109 and assigned to investigator (b) (6), (b) (7)(C) "amfAR" protocol—

- <sup>39</sup> Ex. 37
- <sup>40</sup> Ex. 38

<sup>&</sup>lt;sup>37</sup> Ex. 35

<sup>&</sup>lt;sup>38</sup> Ex. 36

<sup>&</sup>lt;sup>41</sup> Ex. 39

<sup>&</sup>lt;sup>42</sup> Ex. 40

died. Gross necropsy revealed that a tuberculin syringe needle was embedded in the tissue of the monkey's left thigh; and there was a 10 cm scar on the same hip.<sup>43</sup>

- 2. On January 29, 2020, at WaNPRC Site 001, a three-year-old male pigtailed macaque identified as Z16047 and assigned to investigator (b) (6), (b) (7)(C) chemical marrow ablation and transplantation "UCLA CIRM" protocol—died. Gross necropsy was listed as "unremarkable." Histopathology revealed that a foreign object was present in the arterioles of a section taken from the lung and contributed to pulmonary arteriolar occlusion and inflammation. The pathologist noted that the finding was emphasized because "if large amounts of foreign material enter the pulmonary vasculature then there can be significant clinical consequences. The foreign material ... was in the vascular system and lodged in the small vessel described. Likely the material was either inadvertently injected or is a catheter fragment that embolized."<sup>44</sup>
- 3. On December 21, 2020, at WaNPRC Site 001, a five-year-old female rhesus macaque identified as A18128 and assigned to investigator (b) (6). (b) (7)(C) protocol, "Cell and gene therapy for HIV cure"—died. The monkey had been inoculated with SHIV in February 2019. Gross necropsy was unremarkable. Histopathology revealed that the inflammation on the monkey's spleen was likely associated with fragments of a surgical gauze sponge.<sup>45</sup>
- 4. On February 1, 2021, at WaNPRC Site 001, a seven-year-old female pigtail macaque identified as Z13108 and assigned to investigator (b) (c) (c) protocol, "Optimizing a model of *Mycoplasma genitalium* reproductive tra male Mn"—died. Gross necropsy revealed a mural mass in the urinary bladder and leiomyoma (fibroids) were suspected. Histopathology revealed that the bladder wall mass consisted of "necrotic debris, degenerate neutrophils and abundant monomorphic plant material (surgical gauze sponge." The pathologist concluded that the retained foreign object was likely a surgical sponge left during a C-section.<sup>46</sup>

# **D.** Failure to perform daily observations of animals to assess health and well-being and/or Failure to ensure that only monkeys who are compatible are caged together

Many of the necropsy reports reviewed by PETA documented the discovery—during necropsy that monkeys were missing digits, ears, or other parts of their bodies. There is no indication that these injuries had been previously observed by husbandry staff or addressed by veterinary staff. WaNPRC's failure to identify these conditions while the monkeys were alive suggests that employees failed to conduct careful daily observations to ensure the health and well-being of monkeys. These failures would have contributed to the pain, discomfort, and distress experienced by the monkeys.

## D.1. Mutilated adult monkeys on experimental protocols

1. On June 7, 2018, at WaNPRC Site 001, an eight-year-old male rhesus macaque—identified as A16144 and assigned to investigato (b) (6), (b) (7)(C) protocol, "Immunogenicity and protective efficacy of therapeutic SIV vaccines in NHPs"—died. This monkey had been

<sup>&</sup>lt;sup>43</sup> Ex. 41

<sup>&</sup>lt;sup>44</sup> Ex. 42

<sup>&</sup>lt;sup>45</sup> Ex. 43

<sup>&</sup>lt;sup>46</sup> Ex. 44

inoculated with SIV Delta 8670 in September 2016. Gross necropsy findings documented that this monkey was missing some fingertips and had moderate alopecia.<sup>47</sup>

- 2. On May 1, 2020, at WaNPRC Site 001, a four-year-old rhesus macaque—identified as A19139 and assigned to investigator (b) (6). (b) (7)(C) protocol, "Prophylactic SIV Vaccines and Optimization of different Adjuvant combinations in NHP"—died. This monkey had been vaccinated multiple times and was then challenged intrarectally three times with SIV in January 2020. Gross necropsy findings documented that this monkey's left ear was missing and healed over; and multiple digits on his hind leg were missing and healed over.<sup>48</sup>
- 3. On May 13, 2020, at WaNPRC Site 001, a five-year-old female rhesus macaque—identified as A19118 and assigned to investigator (b) (6), (b) (7)(C) protocol, "Prophylactic SIV Vaccines and Optimization of different Adjuvant combinations in NHP"—died. This monkey had been vaccinated multiple times and then challenged intrarectally twice with SIV in February 2020. Gross necropsy findings documented that this monkey had lost both ears and numerous digits.<sup>49</sup>
- 4. On May 14, 2020, at WaNPRC Site 001, a five-year-old male rhesus macaque—identified as A19138 and assigned to investigator for a protocol, "Prophylactic SIV Vaccines and Optimization of different Adjuvant combinations in NHP"—died. This monkey had been vaccinated multiple times and then challenged intrarectally four times with SIV in February 2020. Gross necropsy findings documented that this monkey's left ear was partially missing and healed over; and that multiple digits were missing and healed over.<sup>50</sup>
- 5. On June 4, 2020, at WaNPRC Site 001, a six-year-old male rhesus macaque—identified as A19135 and assigned to investigator (b) (6), (b) (7)(C) rotocol, "Prophylactic SIV Vaccines and Optimization of different Adjuvant combinations in NHP"—died. This monkey had been vaccinated multiple times and then challenged intrarectally six times with SIV in February 2020. Gross necropsy findings documented that this monkey's left ear was mostly missing and healed over. Additionally, there were moderate, chronic, bilateral lung infarcts. Histology was not requested.<sup>51</sup>
- 6. On June 4, 2020, at WaNPRC Site 001, a four-year-old female rhesus macaque—identified as A19130 and assigned to investigator (b) (c) (7)(c) protocol, "Prophylactic SIV Vaccines and Optimization of different Adjuvant combinations in NHP"—died. This monkey had been vaccinated multiple times and then challenged intrarectally eight times with SIV in February 2020. Gross necropsy findings documented that this monkey's left ear was mostly missing and healed over; and that multiple digits were missing and healed over.<sup>52</sup>
- 7. On June 20, 2020, at WaNPRC Site 001, a ten-year-old female rhesus macaque—identified as A15108 and assigned to investigator (0) (6) (0) (7)(0) protocol, "Kean SHIV Reservoir"— died. This monkey had been challenged with SHIV 1157ipd3N4 in November 2017. Gross necropsy findings documented that this monkey's ears were partially missing and healed over; and that the tips of three of her fingers were missing and healed over.<sup>53</sup>
- 8. On June 22, 2020, at WaNPRC Site 001, an eleven-year-old female rhesus macaque identified as A15106 and assigned to investigator (D) (6). (5) (7)(C) protocol, "Kean SHIV Reservoir"—died. This monkey had been challenged with SHIV 1157ipd3N4 in November

- <sup>51</sup> Ex. 49
- <sup>52</sup> Ex. 50
- <sup>53</sup> Ex. 51

<sup>&</sup>lt;sup>47</sup> Ex. 45

<sup>&</sup>lt;sup>48</sup> Ex. 46

<sup>&</sup>lt;sup>49</sup> Ex. 47

<sup>&</sup>lt;sup>50</sup> Ex. 48

2017. Gross necropsy findings documented that this monkey's ears were partially missing and healed over.  $^{\rm 54}$ 

## D.2. Mutilated infants in the breeding colony

Infants at WaNPRC are not only dying from inadequate veterinary care, they are also increasingly dying from traumatic injuries received in the breeding corrals and home cages. Section 3.81(a)(3) of the AWRs states: "Nonhuman primates may not be housed with other species of primates or animals unless they are compatible, do not prevent access to food, water, or shelter by individual animals, and are not known to be hazardous to the health and well-being of each other. Compatibility of nonhuman primates must be determined in accordance with generally accepted professional practices and actual observations, as directed by the attending veterinarian, to ensure that the nonhuman primates are in fact compatible."

- On February 21, 2018, at WaNPRC's SFP colony at NIRC, a four-week-old female pigtailed macaque identified as Z18047 was found "dead in cage." The necropsy findings included "severe, multicentric (head, chest, abdomen) trauma."<sup>55</sup>
- 2. On October 30, 2018, at WaNPRC Site 002, a one-day-old male pigtailed macaque identified as Z18198 was found dead in group enclosure. The histological findings at necropsy indicated that "death was due to cagemate trauma." Also: "The pulmonary aspiration suggests dystocia which could have resulted in a relatively weak infant. There was no other evidence of disease in sections examined although autolysis impedes microscopic evaluation."<sup>56</sup>
- 3. On December 25, 2018, at WaNPRC's SFP colony at NIRC, a one-day-old male pigtailed macaque identified as Z18229 was found dead in the nursery. This macaque had been abandoned on Christmas Eve and was moved to the nursery. The necropsy findings determined that he suffered a "traumatic puncture wound of [his] thorax with peri-renal hemorrhage."<sup>57</sup>
- 4. On January 12, 2019, at WaNPRC Site 002, a three-day-old male pigtailed macaque identified as Z19005 was found dead in the enclosure. The necropsy findings determined that his death was "due to severe, acute, cranial trauma from a cagemate." Notably, this monkey was the first birth in a new breeding group of animals—and the report stated, "The brain is visible through the hole and parts of it seem to be missing."<sup>58</sup>
- 5. On June 21, 2019, at WaNPRC Site 001, a five-day-old male pigtailed macaque identified as Z19169 was repeatedly bitten in the head by his mother. The mother, who had recently been removed from an experimental protocol, had multiple medical issues requiring repeated sedations shortly after the infant's birth. The infant was euthanized. The necropsy revealed "severe, subcutaneous hemorrhage of the cranium ..., numerous complete skull fractures ... and cerebral cortical tissue protruding through various holes in the skull."<sup>59</sup>

<sup>&</sup>lt;sup>54</sup> Ex. 52

<sup>&</sup>lt;sup>55</sup> Ex. 53

<sup>&</sup>lt;sup>56</sup> Ex. 54

<sup>&</sup>lt;sup>57</sup> Ex. 55

<sup>&</sup>lt;sup>58</sup> Ex. 56

<sup>&</sup>lt;sup>59</sup> Ex. 57

- 6. On October 6, 2019, at WaNPRC's SFP colony at NIRC, a newborn male pigtailed macaque identified as Z19256 was "found dead with a crushed skull." The necropsy findings were "consistent with cagemate trauma."<sup>60</sup>
- 7. On January 27, 2020, at WaNPRC Site 001, a 1.5-month-old female pigtailed macaque identified as Z19278 was "euthanized due to trauma." She had been assigned to the "breeding colony." The necropsy report documented an open "head wound, with penetration of skull bone fragments into the brain" as well as "frontal lobe and mild retrobulbar hemorrhage and brain injury."<sup>61</sup>
- 8. On October 14, 2020, at WaNPRC Site 002, a two-week-old male pigtailed macaque identified as Z20176 was found dead with his mother holding him. The necropsy report describes blunt trauma to the head as the likely cause of death, and post-mortem trauma includes wounds to the head, neck, and throat.<sup>62</sup>
- On April 17, 2021, a WaNPRC Site 002, a one-day-old newborn pigtailed macaque identified as Z21064 was found dead in the 212 enclosure. The necropsy report described multiple skull fractures and broken ribs, and the suspected cause of death was traumatic brain injury.<sup>63</sup>
- On May 7, 2021, at WaNPRC Site 002, a 20-day-old female pigtailed macaque identified as Z21065 was bitten by an adult male in a breeding enclosure. The necropsy report describes "acute, severe, skull fractures with hemorrhage and brain avulsion."<sup>64</sup>
- 11. On June 29, 2021, at WaNPRC Site 002, a newborn male pigtailed macaque identified as Z21111 was found dead in the cage, with bite wounds to his genitals, limbs, and tail. The necropsy report concluded: "Gross and histologic findings indicate cage mate induced trauma as cause of death."<sup>65</sup>
- 12. On November 29, 2021, at WaNPRC Site 002, a newborn female pigtailed macaque identified as Z21209, caged only with her mother, died from bite wounds to her head and face. The necropsy report also noted that the infant's eyes were missing.<sup>66</sup>

WaNPRC has consistently failed to ensure the stable social composition within the pigtailed macaque breeding enclosures and the consequences for the infants have been horrific.<sup>67</sup> In the wild, pigtailed macaques live in large multi-male, multi-female groups with strong female bonds and stable matrilines. The consequences of the failure to replicate this social structure in captive breeding colonies is undeniable. Unrelated females crammed into a fraction of the normal home range, a single adult male confined with them, the inability of females to choose who they mate with, the lack of a social system with the necessary checks and balances and the sheer deprivation of life in a 10 x 6 foot cage invariably results in aggression, injury and death.

## Conclusion

For more than 30 years, NIH has funneled hundreds of millions of taxpayer dollars to develop and maintain healthy monkey colonies around the U.S. PETA has uncovered thousands of pages of

<sup>&</sup>lt;sup>60</sup> Ex. 58

<sup>&</sup>lt;sup>61</sup> Ex. 59

<sup>&</sup>lt;sup>62</sup> Ex. 60

<sup>&</sup>lt;sup>63</sup> Ex. 61

<sup>&</sup>lt;sup>64</sup> Ex. 62 <sup>65</sup> Ex. 63

<sup>&</sup>lt;sup>66</sup> Ex. 64

<sup>&</sup>lt;sup>67</sup> Ex. 65

documents revealing that the University of Washington's pigtailed colonies are ravaged by diarrheal diseases, fungal infections, and parasites that are spread by assassin beetles and mosquitoes. Not only do these unintended infections make the monkeys very ill, it actually subverts WaNPRC's claims that these monkeys are appropriate and well characterized biomedical models for human diseases. The UW primate center has been selling these monkeys to experimenters around the country.

WaNPRC veterinarians, pathologists and investigators have failed to consistently identify the etiological agents that are killing monkeys in the breeding colony as well as those monkeys assigned to experimental protocols. Infants and adult monkeys are mauled and mutilated. Foreign objects have been left in monkeys.

We respectfully request a full investigation into the concerns that we have summarized here and any underlying issues that may be exposed. If noncompliance is found, we urge you to take swift and decisive action that includes assessing a civil penalty against the institution.

I look forward to hearing from you regarding this matter and am available to assist you in your investigation. I can be contacted at (0)(6)(0)(7)(0)(6)(7)(0) Thank you.

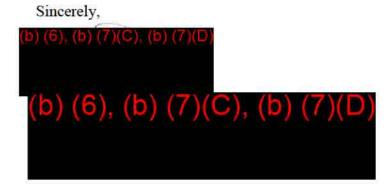

# **Exhibit 1**

University of Washington National Primate Research Center

### DIAGNOSTIC LABORATORY NECROPSY REPORT

Requester Species	Colony Mn	Requester's	stigator <u>Colo</u> Phone	ny Animal	ID # <u>Z17324</u>	
Date of Death	3 Jan 18	_ Date of Ne	cropsy <u>3 Jan</u>	18_Time	Patholog	ist NIRC
Nutritional Co	dition:	🗆 Adequa	ite 🗆 Margin	al 🛛 🖾 Poc	or 🗆 Obese	
Other Tests R	equired:	Sero	🗆 Micro	🗆 Parasit	Other	
Other Diagnos	stic Sample	s				

Clinical History and Gross Findings:

Twenty seven day old, 400 gm female infant found dead with no significant gross findings.

### Histological Findings:

Sections of adipose throughout the body exhibit extensive depletion/atrophy including peri-renal adipose. Lymph nodes and spleen have little to no follicular activity and scant to no lymphoid development/maturation. Pancreas has moderate zymogen depletion.

Degree of autolysis impedes evaluation of the GI tract. Large intestine has moderate numbers of multifocal dilated crypts with cellular debris, some of which are degenerate neutrophils. GI tract is otherwise unremarkable besides autolysis.

Sections of liver, kidneys, lungs, heart, esophagus, skin with mammary gland and muscle are unremarkable besides autolysis.

Final Principal Diagnosis(es):

- Extensive, multicentric adipose depletion and lymphoid hypoplasia and with moderate pancreatic zymogen depletion
- 2. Moderate, multifocal, colonic crypt dilation/abscessation

### Histology Comments:

With a history of a infant animal that has adipose depletion, lack of lymphoid development, and with an otherwise unremarkable gross exam, inanition and hypoglycemia as cause of death are suspect. The

Accession # 18-020 Submission Date 25 Jan 18 disseminated lymphoid hypoplasia, which likely occurred due to lack of sufficient caloric intake, suggests the possibility of immunosuppression, and the colonic crypt changes are suspect as being secondary to such.

The crypt abscesses were probably bacterial in origin, with common agents including Shigella, Campylobacter, Salmonella, Yersinia sp and others.

Please contact me with any questions, comments or concerns.

Pathologist RM

# Exhibit 2

Accession # <u>18-140</u> Submission Date <u>20 Jun 18</u>

University of Washington National Primate Research Center

### DIAGNOSTIC LABORATORY NECROPSY REPORT

Requester Species	Colony MN	Investigator <u>Colony</u> Animal ID # <u>Z18123</u> Requester's Phone <u>206.685.1842</u>
Date of Death_	6/15/18	Date of Necropsy 6/15/18 Time 1425-1505 hrs Pathologist TH
Nutritional Con	dition:	Adequate      Marginal      Poor      Obese
Other Tests Re	quired:	□ Sero □ Micro □ Parasit □ Other
Other Diagnost	ic Sample	BS

Clinical History:

M11051 (dam) gave birth to Z18123 on June 10<sup>th</sup> without any apparent difficulty in a breeding group compound. This particular group has been on fluconazole treated feed since March 2016. During afternoon observations on June 15th, the dam was discovered holding the deceased infant. Prior to this time, no abnormal behaviors of either the dam or infant were noted and they appeared well bonded. The infant had previously been observed nursing and appeared alert. On June 14<sup>th</sup>, the dam came up to the front of the housing complex for treats and the infant was nursing and grasping very well at this time.

### Gross Description:

Examined is a 0.44kg, 5 day old male pig-tail macaque in lean body condition (1.5/5). No fractures, bruising, or other signs of injury were identified. There were two very small abrasions on the right eyebrow and right forehead, measuring 2 x 1 mm and 4 x 2 mm, respectively with no swelling or bruising noted around the abrasions. It could not be definitively determined if these abrasions were ante or postmortem. The abrasions were not present on the June 14<sup>th</sup> visual inspection while the dam was taking treats. A single piece of moistened bedding was found in the oral cavity and measured about 11mm x 4 mm. There was no fluid present from either nasal passage. The distal tip (about 8 mm) of the tongue appeared dried out

The thoracic cavity did not contain any free fluid, and the heart and pericardium appeared normal with the diaphragm intact. The lungs were slightly mottled in color, ranging from light to dark pink in color and no exudate was present on cross section. All portions of lung submitted for histopathology floated in formalin. A swab from the trachea was collected and submitted for analysis.

There were minimal deposits of fat within the subcutaneous layer and minimal adipose tissue internally within the omentum and mesentery. The stomach contained a moderate amount of fluid digesta and the Gi tract contained mild to moderate amounts of digesta, predominantly in the small intestines. Several portions of the distal small intestine and proximal large intestine appeared lighter in color, almost translucent, relative to surrounding tissue with a moderate amount of gas present. No lymphadenopathy

was appreciated but multiple sections of gastrointestinal tract and lymph nodes were submitted for histopathology. A rectal swab was also collected and submitted. The adrenal glands appeared slightly enlarged and were submitted for histopathology along with sections from both kidneys, which appeared normal. The remaining internal organs appeared unremarkable.

Gross Diagnosis(es):

1. Spontaneous infant death

### Gross Comments:

The cause of death in this case is unclear at this time. The lean body condition and low body weight in combination with the visual changes noted in the gastrointestinal tract suggest either malnutrition and/or malabsorption. While the appearance of the distal tongue may have been due to portmortem changes, mild dehydration cannot be ruled out and may have contributed to a hypovolemic state.

### Histological Findings:

Lungs have severe, near diffuse, effacing suppurative to pyogranulomatous infiltrate of all airways.

Sections of brain, spleen, thymus, liver, heart, kidney, pancreas, salivary gland, muscle, skin, tongue, and GI tract (degree of autolysis of GI tract precludes accurate assessment but there are no overt lesions) are histologically unremarkable besides autolysis.

Final Principal Diagnosis(es):

1. Severe, diffuse, suppurative to pyogranulomatous pneumonia

Histology Comments:

Death was due to the pneumonia that almost certainly was of bacterial origin. Marginal nutritional condition (noted grossly)/inadequate nursing can predispose infants to pneumonia, and gross findings suggests this occurred in this case. The most common agent causing pneumonia in this age group is *Klebsiella* sp.

Please contact either of us with any questions, comments or concerns

Pathologist TH (gross)/RM (histo)

# Exhibit 3

University of Washington National Primate Research Center

### DIAGNOSTIC LABORATORY NECROPSY REPORT

Requester Species	Colony Investigator Colony Animal ID # 218160 Mn Requester's Phone	
Date of Deat	h 24 Aug 18 Date of Necropsy 24 Aug 18 Time Pathologist NII	RC
Nutritional Co	ondition: 🗆 Adequate 🗆 Marginal 🔅 Poor 🗆 Obese	
Other Tests I	Required: 🗇 Sero 🛛 Micro 🗇 Parasit 🗇 Other	
Other Diagno	ostic Samples	
Туре о	f report: Ø Final _26 Nov 18 D Preliminary D Amended	
Clinical Histo	ry and Gross Findings:	
	nale, 450 gm, from dam Z11173 from SPF colony at NIRC. Animal presented 23 Aug 1 was found dead the next day. No significant gross findings besides autolysis.	
Histological f	indings:	
	mph nodes, spleen, thymus, liver, heart, kidneys, lungs, adipose (essential adipose is kin with mammary gland, and muscle are unremarkable besides autolysis.	
	al Diagnosis(es): Open – suspect hypoglycemia	_
Histology Co	mments:	
	ause of demise is not identified, however lack of overt lesions and lethargic presentation oglycemia from inadequate nursing as the cause of death	
Please conta	ct me with any questions, comments or concerns.	
	Patholonist RM	

Accession # 18-223 Submission Date 2 Oct 18

# **Exhibit 4**

University of Washington National Primate Research Center

### DIAGNOSTIC LABORATORY NECROPSY REPORT

Requester Species	<u>Colony</u> Investigator <u>Colony</u> Animal ID # <u>Z18146</u> <u>Mn</u> Requester's Phone	
Date of Death	27 Jul 18 Date of Necropsy_27 Jul 18 TimePathologistN	IRC
Nutritional Co	ndition: 🗆 Adequate 🗆 Marginal 🔅 Poor 🖾 Obese	
Other Tests F	Required: 🗇 Sero 📄 Micro 🗇 Parasit 🗇 Other	
Other Diagno	stic Samples	
Туре с	freport. 🛛 Final _1 Oct 18 🗆 Preliminary 🗖 Amended	
Clinical Histor	y and Gross Findings:	
Two day old,	male, 470 gm, from dam Z14193 from SPF colony at NIRC. Animal presented 26 Jul inimal was treated, and died overnight. No significant gross findings.	
Histological F	Indings:	
muscle, panc	mph nodes, spleen, thymus, liver, heart, kidneys, lungs, adipose (adequate), skin with reas and GI tract are unremarkable besides autolysis, and degree of autolysis preclude valuation of the GI tract.	
	l Diagnosis(es): Ipen – suspect hypoglycemia	
		-
Histology Cor	nments	
	lesions (noting that degree of autolysis precludes accurate evaluation of the GI tract) a suggest hypoglycemia from inadequate nursing as the cause of death.	bne
Please conta	t me with any questions, comments or concerns.	
	Pathologist RM	

Accession # <u>18-201</u> Submission Date <u>28 Aug 18</u>

# Exhibit 5

University of Washington National Primate Research Center

### DIAGNOSTIC LABORATORY NECROPSY REPORT

Requester Species	Colony Mn	Requester	estigator <u>Col</u> s Phone	ony Animal	ID # <u>Z18205</u>	
Date of Death	7 Nov 18	Date of N	ecropsy 7 No	<u>w 18_</u> Time	Path clo	gist <u>NIRC</u>
Nutritional Co	ndition:	🗆 Adequ	ate 🗆 Margir	nal 🛛 🖾 Poo	or 🗆 Obese	
Other Tests R	equired:	🗆 Sero	D Micro	🗆 Parasit	D Other	
Other Diagno	stic Sample	es	_			

Clinical History and Gross Findings:

Four day old, 310 gm, female abandoned by dam (Z11356), sent to nursery, failed attempt at reuniting with dam, returned to nursery and found dead 7 Nov. Weight at delivery was 590 gm. No significant gross findings except small size.

Histological Findings:

Adipose has multicentric, extensive depletion including pericardial and perirenal adipose.

Sections of lymph nodes, thymus, spleen, liver, heart, kidneys, lungs (mild multifocal deep aspiration of amniotic cells and debris), muscle, GI tract (extensive autolysis) and skin with mammary gland are unremarkable besides autolysis.

Final Principal Diagnosis(es): 1. Extensive, multicentric adipose depletion

Histology Comments:

With the history provided and histologic changes, demise due to inanition and hypoglycemia (from lack of adequate nursing) is indicated.

Please contact me with any questions, comments or concerns.

Pathologist RM

Accession # 18-260 Submission Date 14 Nov 18

# **Exhibit** 6

Accession # <u>18-264</u> Submission Date <u>4 Dec 18</u>

University of Washington National Primate Research Center

### DIAGNOSTIC LABORATORY NECROPSY REPORT

Date of Death_	11/29/18	Date of Necropsy.	11/30/18	Time	0730	Path clogist	CMM

Nutritional Condition: X Adequate Marginal 

Poor 
Obese

Other Tests Required: Sero Micro Parasit Other\_

Other Diagnostic Samples

Type of report I Final \_9 Jan 19 \_\_\_ Preliminary \_\_\_ Gross \_\_\_ Amended

Clinical History:

~1 month old male Pigtail Macaque in adequate condition (BCS 2/5, 0.71kg at necropsy) was found dead at ~1845 on 11/29/18 in the ABC nursery.

At 2 days of age, the infant was pulled from the dam on 10/30/18 for for bilateral corneal ulcerations, bleeding gingival ulcers, and soft feces with frank blood. The animal was treated with fluids (LRS), dextrose, B vitamins, Azithromycin, Tylenol, and topical eye ointment (Neomycin). Biofire fecal results were positive for EPEC. Treatment was successful and the infant was returned to the Dam on 11/14/18. On 11/17/18, infant was noted to be lethargic and not grasping onto the dam well. The infant was pulled from the dam, returned to the nursery for further care, and received LRS, Tylenol, and B vitamins. On 11/19/18, while in the nursery, the infant was noted to be slightly dehydrated (5%) but otherwise doing well and received LRS. Tylenol, and B vitamins. On 11/26/18 the infant was returned to the dam and was noted to be grasping well and nursing. On 11/29/18, dehydration was noted in the infant. On further examination, the infant has lost 200g and was dehydrated (10%). The infant was pulled from the dam, treated with LRS, B vitamins, and bottle fed. A self-feeding bottle was provided in the infant enclosure along with a warming pad. The infant was BAR and active at the time. The infant was last checked at 1630 by an AHT and was slated for checks q4 hours overnight for formula changes and feeding.

The on call vet (CMM) received a call from the AHT at 1845 reporting that the infant was dead. Upon arrival, the on call vet discovered the infant has consumed 62ml of formula from the bottle. There was evidence of vomit and diarrhea in the enclosure and rigor mortis had set in. No obvious external causes of death were discernable.

### Gross Description:

Examined is a 0.71kg, male pig-tail macaque in adequate body condition. On external examination there were pinpoint bilateral opacities in the central ventral portion of the cornea (previous corneal ulceration), perianal staining was present, formula was present in the mouth, the abdomen was bloated, and there was a purple discoloration to the ventral skin surface most likely from post-mortem blood pooling.

Internal examination revealed yellowish-white severely dialted and distended intestines affecting all segments (including cecum and colon). The liver was slightly pale and diffusely mottled. The lungs (all lobes) did not deflate and were a tan color with diffuse dark red/purple mottling. The dorsal surfaces of all lung lobes had rib imprints on them. On cut surface, creamy colored bubbles foamed from the bronchioles and the surface appeared meaty in texture. No other apnormalitied were detected.

Gross Diagnosis(es):

1. Suspect pneumonia

Gross Comments: Histopathology is pending.

Histological Findings:

Lungs have multifocal, severe, deep aspiration of foreign material (consistent with formula) and with moderate to severe alveolar suppuration and histiocytosis with phagocytosis of the foreign material, and there also are moderate numbers of mixed bacteria in the foreign material.

Pancreas has diffuse, severe, effacing granulomatous (lymphocytes, macrophages and plasma cells) and fibrosing (reactive and mature fibrosis though mostly mature) inflammation Islets appear to be spared.

Sections of brain. lymph node, adipose (adequate), spleen, liver, gall bladder, heart, kidneys, skin with mammary gland, skeletal muscle and diaphragm, and GI tract are unremarkable besides autolysis.

Final Principal Diagnosis(es):

- Severe, multifocal, acute-suppurative and histiocytic pneumonia associated with foreign material (formula) and mixed bacteria: Acute aspiration pneumonia
- 2. Severe, diffuse, granulomatous and fibrosing pancreatitis

Histology Comments:

Proximal cause of death was acute, severe aspiration pneumonia.

An unexpected finding is the pancreatitis, which would have been of at least moderate clinical significance. The lesion was chronic and active with the underlying cause no longer evident. However considering age, species, presentation and overall findings, a past adenoviral infection is suspect.

Please contact either of us with any questions, comments or concerns.

Pathologist CMM (gross)/RM (histo)

Accession # <u>19-008</u> Submission Date <u>8 Jan 19</u>

University of Washington National Primate Research Center

## DIAGNOSTIC LABORATORY NECROPSY REPORT

Requester Species	Colony Mn	Requester's	stigator <u>Colo</u> Phone	ny Animal	ID #	
Date of Death	2 Jan 19	_ Date of Ne	cropsy <u>2 Jan</u>	<u>19_</u> Time	Path clogist	NIRC
Nutritional Cor	dition:	🗆 Adequa	ate 🗆 Margina	al 🛛 Poo	r 🗆 Obese	
Other Tests R	equired:	🗆 Sero	D Micro	Parasit	□ Other	2
Other Diagnos	tic Sample	s				

Clinical History and Gross Findings:

Six day old, 600 gm, intact male pig-tailed macaque part of SPF colony at NIRC. Animal was found dead in the enclosure (dam M03284). Postmortem was unremarkable.

Histological Findings:

Adipose has multicentric, extensive depletion including of pericardial and perirenal adipose.

Sections of lymph nodes, spleen, and thymus have moderate hypoplasia.

Gi tract is autolyzed, especially small intestine, impedeing evaluation. However, large intestine has moderate, lamina propria pyogranulmatous infiltrate with moderate numbers of abscessed crypts. The Gi tract is otherwise unremarkable besides autolysis.

Sections of heart, lungs (agonal congestion and edema and mild multifocal deep aspiration of amniotic cells and debris), kidneys, liver, muscle, pancreas, and skin with mammary gland are unremarkable besides stated changes and autolysis

Final Principal Diagnosis(es):

- 1 Extensive, multicentric adipose depletion
- 2. Moderate, multicentric lymphoid hypoplasia: lymph nodes, spleen and thymus
- 3. Moderate, diffuse, pyogranulomatous colitis with multifocal crypt abscessation

Histology Comments:

The scenario leading to demise is speculated as being primary inanition (inadequate suckling and represented as diagnosis #1) leading to secondary immunosuppression (evidenced by diagnosis #2) and finally with a bacterial colitis that may have been opportunistic. Other scenarios are feasible.

Common etiologic agents of the colitis include Campylobacter and Salmonella and Shigella sp and other species.

Please contact me with any questions, comments, concerns.

Pathologist RM

## DIAGNOSTIC LABORATORY NECROPSY REPORT

Requester Species	Colony Mn	Requester	esligator <u>Colo</u> 's Phone	<u>ny Animal</u>	ID # <u>Z18226</u>	_
Date of Death	n <u>5 Jan 19</u>	_ Date of N	ecropsy <u>5 Jan</u>	<u>19</u> Time	Patholo	gist <u>NIRC</u>
Nutritional Co	andition:	🗆 Adequ	ate 🗆 Margina	al 🛛 Poo	or 🗆 Obese	
Other Tests F	Required:	🗇 Sero	🗆 Micro	🗆 Parasit	Other	
Other Diagno	stic Sample	s				

Clinical History and Gross Findings:

Three week old, 500 gm, intact male pig-tailed macaque part of SPF colony at NIRC. Animal was found dead in the enclosure (dam Z13110). Postmortem was unremarkable besides poor body condition.

Histological Findings:

Adipose has multicentric, moderate to extensive depletion including perirenal adipose, whereas pericardial adipose is adequate.

Sections of lymph nodes, spleen, and thymus have moderate hypoplasia.

Pancreas has moderate diffuse zymogen depletion.

Sections of heart, lungs, kidneys, liver, muscle, GI tract (autolysis impedes accurate evaluation although there are no overt lesions) and skin are unremarkable besides stated changes and autolysis.

Final Principal Diagnosis(es):

- Moderate to extensive, multicentric adipose depletion and with diffuse, moderate, pancreatic zymogen depletion
- 2. Moderate, multicentric lymphoid hypoplasia: lymph nodes, spleen and thymus

Histology Comments:

The scenario leading to demise is speculated as being a combination of developing inanition (represented by diagnosis #1) and hypoglycemia, both from inadequate suckling. This is supported by

Accession # 19-015 Submission Date 1 Feb 19 the relatively small size (500 gm) of a 3+ week old infant. There also was likely developing secondary immunosuppression evidenced by diagnosis #2.

As per histologic description, autolysis impedes accurate evaluation of the GI tract.

Please contact me with any questions, comments, concerns,

Pathologist RM

# DIAGNOSTIC LABORATORY NECROPSY REPORT

Requester Species	<u>Colony</u> Investigator <u>Colony</u> Animal ID # <u>Z19030</u> <u>Mn</u> Requester's Phone
Date of Deat	th 14 Jan 19 Date of Necropsy 14 Jan 19 Time Pathologist NIRC
Nutritional Co	ondition: 🗵 Adequate 🗆 Marginal 🔅 Poor 🖾 Obese
Other Tests I	Required: 🗇 Sero 🔲 Micro 🗇 Parasit 🗇 Other
Other Diagno	ostic Samples
	of report: I Final21 Feb 19_ I Preliminary I Amended
Newborn, 60 enclosure the	00 gm, male pig-tailed macaque part of SPF colony at NIRC. Animal was found dead in the e day of birth (first birth for dam Z14029). Postmortem was unremarkable besides large fe ised face, and the lungs floated in formalin (expanded).
Histological F	Findings:
	spleen, thymus, adipose (adequate/abundant), heart, lungs (inflated), kidneys (scattered/ra

Final Principal Diagnosis(es): 1. Unremarkable tissues/organs

Histology Comments:

The most likely cause of death in a newborn with no gross or histologic lesions is hypoglycemia from inadequate suckling. The large size of the infant and bruised face in combination with a first-infant dem also suggests a difficult delivery that can result in a weak infant unable to suckle properly.

Please contact me with any questions, comments, concerns.

Pathologist RM

Accession # 19-017 Submission Date 1 Feb 19

# DIAGNOSTIC LABORATORY NECROPSY REPORT

Requester Species	Colony Mn		nvestiga ter's Pho	12.00	oriy_Anir	mal ID	# <u>Z182</u>	231	
Date of Death	_24 Feb 1	9	Date of	Necropsy	24 F	eb 19	_Time	Pathologist	NIRC
Nutritional Cor	ndition:	🗵 Ade	quate 🗆	Margina		Poor	Obese		
Other Tests R	equired:	🗆 Sero		Micro	🗆 Paras	sit E	] Other	_	_
Other Diagnos	stic Sample	s	-						
Type of rep	oort: 🛛 Fin	al _26	Apr 19	C	Prelimin	ary		Amended	
Clinical Histor	y and Gros	s Descri	otion:						

This animal was part of the SFP3 colony at NIRC and was found dead with no gross abnormalities. Dam was K07168. Animal weighed 900 gm.

Histological Findings:

Thymus, lymph nodes and spleen have mild to moderate hypoplasia. Sections of adipose (adequate), liver, heart, kidneys, lungs, skin, muscle and GI tract (autolysis impedes evaluation but there are no overt abnormalities) are histologically unremarkable besides autolysis.

Final Principal Diagnosis(es): 1. Neonatal death – undetermined

Histology Comments:

A cause of demise is not identified in submitted tissues/organs. Autolysis does impede evaluation of the GI tract. Hypoglycemia from inadequate nursing is a possible cause of demise and is common in this age group, while noting there were adequate adipose stores.

Please contact me with any questions, comments or concerns.

Pathologist \_\_\_\_\_RM\_\_\_\_

Accession # 19-043 Submission Date 21 Mar 19

Accession # 19-031 Submission Date 28 Feb 19

University of Washington National Primate Research Center

## DIAGNOSTIC LABORATORY NECROPSY REPORT

and the second	
Date of Death 02/26/19 Date of Necropsy 02/26/19 Time 0730 Pathologist	CMM
Nutritional Condition:   Adequate  Marginal  Poor  Obese	
Other Tests Required: 🗆 Sero 🗆 Micro 🗆 Parasit 🗇 Other	
Other Diagnostic Samples	

Clinical History:

Infant was found dead in the enclosure (112). No blocd was present in either the outside or inside enclosures.

Gross Description:

A 0.48 kg (BCS 2/5) 2.5-week old female Macaca nemestrina is presented for necropsy.

Externally there are signs of trauma to the right side of the face/neck/skull. A small ~0.2 cm round wound in skin on the left caudal side of the skull was present. There was bruising bilateraly around the eyes/lids. There was dried blood around the nares. Bruising was present rostral to the right ear. The right temporal region of the skull has multiple punctures (2) and the skull underneath the punctures was moveable. There were multiple (5) punctures along the right side of the face/cheek/neck. There was complete fracture of the symphysis in the mandible and disarticulation of the right temporomandibular joint. There was complete fracture of the right hard palate resulting in a moveable fragment ~0.5cm in diameter. There was a puncture near the medial canthus of the right eye. Bony structures ventral to the right eye were crushed.

Upon internal examination, there was mild subcutaneous bruising around the ventral neck. The left kidney was pale and friable. The pancreas was not able to be located. No digesta was present throughout the gastrointestinal teact. There was some gaseous distension of the intestines sporadically through the GIT. There was a black gelatinous mass (~1cm in diameter) adhered to the gastric mucosa at the greater curve of the stomach. The liver has a yellow/tan and dark red mottled appearance and was friable. The lungs were a tan/yellow and dark red mottled color and most of the lobes did not collapse. There was some foam present on cut section. Significant subcutaneous hemorrhage was present over the right and caudal skull. Hemorrhage was present along the lambdoidal and coronal skull suture lines. An ~1cm triangular fracture was present in the right frontal skull above the right eye.

# Gross Diagnosis(es):

1. Suspect pneumonia and anorexia as cause of death, followed by post-mortem trauma.

### Histological Findings:

Lungs have multifocal, moderate, deep aspiration of foreign material/debris (some consistent with milk), and with modeate to severe, alveolar and sometimes large airway suppuration, fibrin deposition, and necrosis, and there also are moderate numbers of mixed bacteria and areas of moderate alveolar histocytosis with phagocytosis of material.

Brain has moderate, multifocal, neuropil hemorrhage.

Sections of lymph node, adipose (adequate), spleen, liver, gall bladder, heart, kidneys, urinary bladder, skin, skeletal muscle, pancreas, salivary gland, and GI tract (extensive autolysis but no overt lesions) are unremarkable besides autolysis.

Final Principal Diagnosis(es):

 Moderate to severe, multifocal, acute to subacute – fibrinosuppurative and necrotizing pneumonia associated with foreign material and mixed bacteria: Acute aspiration pneumonia

# Histology Comments:

Cause of death was acute to subacute, moderate to severe aspiration pneumonia. As grossly suspect, the vast majority of the gross trauma was postmortem. The areas of relatively minor brain hemorrhage suggest some possible antemortem trauma as well although terminal sepsis/toxemia could also have caused the brain hemorrhage.

Please contact either of us with any questions, comments or concerns.

Pathologist CMM (gross)/RM (histo)

Accession # <u>19-098</u> Submission Date <u>8 May 19</u>

University of Washington National Primate Research Center

## DIAGNOSTIC LABORATORY NECROPSY REPORT

Date of Death 5	15/19 Date of	Necropsy 5/5/19	Time_1230	Pathologist	TH
-----------------	---------------	-----------------	-----------	-------------	----

Nutritional Condition: 🗆 Adequate 🛛 Marginal 🔲 Poor 🗆 Obese

Other Tests Required: Sero Micro Parasit Other\_

Other Diagnostic Samples

Type of report: Second Final 12 Jun 19 Preliminary Gross Amended

# **Clinical History:**

A one week old (born 4/28/19) male pigtail macaque was found dead in the group enclosure on the morning on 5/5/19. An exam had been performed on the infant on 5/2/19 and at that time the infant's weight was 0.50 kg, heart and lungs auscultated normally, the infant was nursing and grasping well, and a mild (3%) dehydration was noted. Subcutaneous fluids were administered that day to correct for the dehydration. The dam's exam on that date revealed no evidence of dehydration and excellent milk production. The dam and infant appeared normal during treatments for that social group on 5/3/19 and 5/4/19.

On the day the infant was discovered deceased, the dam (T01112) was noted to be lethargic and her eyes appeared sunken. She was sedated for an exam and found to be 10% dehydrated. Milk could be easily expressed from each mammary gland and appeared normal. Fecal output was not observed on her and intestinal loops palpated within normal limits. The uterus was normal on palpation for a postpartum uterus and no vaginal discharge was noted on exam. She was given both IV and subcutaneous fluids as well as NSAIDs, iron, and vitamin B supplementation. She was removed from the social group and started on gastrointestinal support. The following morning (5/6/19), tan fluid feces were observed in her pan and a sample submitted for a Biofire test.

The dam has a history of viable births in 2014 and 2017 and a nonviable birth in 2016.

## Gross Description:

Examined is a 0.44 kg, male pig-tail macaque in lean body condition. There is small abrasion on the ventral chin which is likely postmortern but no other signs of trauma. There is significant delay on skin turgor test. The umbilicus appears normal with no signs of erythema or swelling present. The liver, galibladder, spleen, pancreas, kidneys, adrenal glands, and bladder appear normal. The bladder was filled with a moderate amount of very concentrated urine. The stomach and small intestines contained scant colostrum; no palpable thickenening or lymphadenopathy of the mesenteric lymph nodes was appreciated and the stomach and intestines appeared on gross evaluation normal. The colon contained a small amount of formed fecal matter and the perineum contained a small amount of dried fecal matter.

The lung lobes were uniformly light pink in color and no exudate was noted on cut cross section. No free fluid was present in the thoracic cavity and all lung lobes floated in formalin. The diaphragm was intact. The heart, thymus, and brain appeared normal.

Gross Diagnosis(es): 1. Failure to thrive

Gross Comments:

The significant weight loss (0.05 kg from exam three days prior), delayed skin turgor test, and minimal colostrum in the stomach and small intestines suggest hypovolemic shock secondary to dehydration as likely cause of death. Histopathology is pending.

Histological Findings

Spleen, lymph nodes and GALT have moderate to extensive hypoplasia. Adipose throughout the body has moderate (pericardial) to extensive (elsewhere including perirenal) depletion.

Sections of brain, liver, gall bladder, heart, kidneys, urinary bladder, lungs, GI tract and pancreas, and skin with umbilicus are histologically unremarkable.

Final Principal Diagnosis(es):

1. Moderate to extensive, multicentric, adipose depletion and lymphoid hypoplasia

Histology Comments:

Findings are consistent with developing inanition. This with the history and lack of other histologic lesions indicates hypoglycemia and dehydration, due to inadequate suckling, as the cause of death.

Please contact either of us with any questions, comments or concerns.

Pathologist TH (gross)/RM (histo)

## DIAGNOSTIC LABORATORY NECROPSY REPORT

Requester Species	Colony Mn	Requester	esligator <u>Col</u> s Phone	ony Anima	I ID # <u>Z19187</u>	
Date of Death	17 Jul 1	9 Date of N	lecropsy 1	7 Jul 19	_Time	_Pathologist NIRC
Nutritional Con	dition:	🗆 Adequa	ate 🗆 Margir	ial 🖾 Po	or 🛛 Obese	
Other Tests Re	quired:	🗆 Sero	🗆 Micro	🗆 Parasit	Other	
	ic Sample					

Clinical History and Gross Findings:

One week old, 540 gm, male from Dam Z09128 presented 16 Jul for lethargy and brought to nursery for feeding and placed in incubator. Found dead the next day with no significant gross findings.

Histological Findings:

Lungs have severe, near diffuse, effacing suppurative to occasionally pyogranulomatous infiltrate of all airways with some sparing of larger airways, and there are multifocal aggregates of cocci to possibly coccobacill bacteria.

Adipose has multicentric, extensive depletion/atrophy.

Sections of lymph nodes, spleen, thymus, liver, heart, kidneys, pancreas, muscle, skin with mammary glands (mild focal ulceration with fibrinosuppurative crust), and GI tract (degree of autolysis of GI tract precludes accurate assessment but there are no overt lesions) are histologically unremarkable besides autolysis and stated minor lesion.

Final Principal Diagnosis(es):

- 1. Severe, diffuse, suppurative to pyogranulomatous pneumonia associated with bacteria
- 2 Extensive, multicentric adipose depletion

# Histology Comments:

Death was due to the pneumonia that was of bacterial origin. Poor nutritional condition (evidenced by diagnosis #2) associated with inadequate nursing can predispose infants to pneumonia, and it is suspect

Accession # 19-154 Submission Date 24 Jul 19 this occurred in this case. The most common agents causing pneumonia in this age group are Klebsiella pneumoniae and Streptococcus pneumoniae.

Please contact me with any questions, comments or concerns.

Pathologist RM

# DIAGNOSTIC LABORATORY NECROPSY REPORT

Requester Species	Colony Investigator Colony Animal ID # Z19202 Mn Requester's Phone
Date of Death	4 Aug 19 Date of Necropsy 4 Aug 19 Time Pathologist NIRC
Nutritional Co	ndition: 🗵 Adequate 🗆 Marginal 🔲 Poor 🗆 Obese
Other Tests R	equired: 🗇 Sero 📋 Micro 🗇 Parasit 🗇 Other
Other Diagnos	tic Samples
Type of r	eport. 🖾 Final _10 Sep 19 🗆 Preliminary 🖾 Amended
Clinical Histor	y and Gross Findings:
Three day old	500 gm, male from Dam M07175 found dead 4 Aug with no significant gross findings.
Histological Fi	ndings:
infiltrate is mo	evere, multifocal and coalescing, effacing suppurative infiltrate of all airways, though the stly alveolar with some sparing of larger airways, and there are multifocal aggregates of oly coccobacilli bacteria.
	leen, thymus, liver, heart, kidneys, adipose (adequate) and skin at umbilicus (mild to lifocal pyogranulomatous cellulitis) are histologically unremarkable besides autolysis and esion.
	Diagnosis(es): evere, multifocal and coalescing, suppurative pneumonia associated with bacteria
Histology Con	iments:
Death was du	e to the pneumonia that was of bacterial origin. The most common agents causing this age group are Klebsiella pneumoniae and Streptococcus pneumoniae.

Please contact me with any questions, comments or concerns.

Pathologist RM

Accession # <u>19-167</u> Submission Date <u>20 Aug 19</u>

# DIAGNOSTIC LABORATORY NECROPSY REPORT

Requester Species	Colony Mn	Requester	estigator <u>Co</u> s Phone	ony	Animal	ID #	Z19214	
Date of Death	27 Aug 1	9 Date of I	Necropsy_27	Aug 19	Time_		_Pathologist _	NIRC
Nutritional Co	ndition:	🗵 Adequ	ate 🗆 Margi	nal	Poo	r 🗆	Obese	
Other Tests R	equired:	🗇 Sero	D Micro		Parasit		ther	
Other Diamo	stic Sample							

Clinical History and Gross Findings:

Two day old, 280 gm male was abandoned by dam Z13031, brought to nursery and treated. Died during the night. No significant gross findings.

Histological Findings:

Skin with the umbilicus has a moderate sized, well-demarcated umbilical abscess with rod to mixed bacteria and with phagocytosis often of the bacteria.

Lungs are inflated and have mild to moderate, multifocal, deep aspiration of amniotic cells and debris.

Sections of lymph nodes, spleen, adipose (adequate), liver, gall bladder, kidneys, heart, muscle and Gl tract are unremarkable besides autolysis.

Final Principal Diagnosis(es)	
<ol> <li>Moderate, focal,</li> </ol>	well-demarcated umbilical abscess with rod to mixed bacteria

## Histology Comments:

A definitive cause of demise is not identified, however with the history and lack of other significant findings, hypoglycemia secondary to abandonment is suspect. The umbilical abscess may have contributed to demise (via sepsis/toxemia) however there was no strong evidence of such and the abscess was relatively small and well-demarcated.

Please contact me with any questions, comments or concerns.

Accession # 19-200 Submission Date 1 Oct 19

Palhologist RM

Accession # 19-225 Submission Date 1 Nov 19

University of Washington National Primate Research Center

## DIAGNOSTIC LABORATORY NECROPSY REPORT

Mn	Contraction of the State of the	ligator_ Phone_	Hotch 60501		_Anima	110 m_	<u>Z19260</u>	
0/31/19	Date	of Necr	opsy <u>10</u>	/31/19	_Time_	0700	_Pathologist _	CMM
tion:	Adequate	🗆 Ma	irginal		or 🗆	Obese		
uired:	Sero	🗆 Mi	cro 🗆	Parasit	0	ther		-2
Samples	5		-					
	0/31/19 tion: uired:	0/31/19 Date tion: Adequate	0/31/19 Date of Necro tion: Adequate 🗆 Ma uired: 🗇 Sero 🗇 Mi	0/31/19 Date of Necropsy <u>10</u> tion: Adequate D Marginal uired: D Sero D Micro D	0/31/19 Date of Necropsy <u>10/31/19</u> tion: Adequate □ Marginal ⊠ Poo uired: □ Sero □ Micro □ Parasit	0/31/19Date of Necropsy <u>10/31/19</u> Time tion: Adequate □ Marginal ⊠ Poor □ uired: □ Sero □ Micro □ Parasit □ O	0/31/19Date of Necropsy <u>10/31/19</u> Time <u>0700</u> tion: Adequate □ Marginal ⊠ Poor □ Obese uired: □ Sero □ Micro □ Parasit □ Other	0/31/19 _ Date of Necropsy <u>10/31/19 _</u> Time <u>0700</u> Pathologist _ tion: Adequate □ Marginal ⊠ Poor □ Obese uired: □ Sero □ Micro □ Parasit □ Other

Type of report: E Final \_7 Nov 19

Preliminary

Clinical History:

Male Macaca nemestrina born 10/18/19 to Dam Z14340.

At new infant exam on 10/22/19, the infant was noted to be thin/small weighting 390g. The Dam and Infant were moved into a single cage to allow monitoring of the infant and weight checks. A weight check was scheduled for 10/30/19. Prior to this weight check, the infant was noted to be grasping the dam and was observed nursing.

At the weight check on 10/30, the infant was in poor BCS (1/5) and had lost 20g. Fecal staining was noted in the perianal area, back legs, and tail. Small superficial wounds were present on the ventral tail. The infant was ~10% dehydrated by skin tent. Due to poor condition, the infant was pulled to the nursery for intensive care and bottle feeding.

Q2 hr bottle feeding commenced mid-morning on 10/30, the infant was consuming 2-5ml per feeding overnight. The infant was noted to have fluid feces and was started on pepto. The infant was struggling to maintain body temperature overnight with temps reading ~96.5-97 1F despite the isolette temperature being set at 86F.

At the 6am feeding, the infant had lost an additional 10g and was limp with no muscle tone present. The infant was given Tylenol and pepto. Feeding was attempted, occasional sucking was present, ~20 minutes into the feeding the infant began gasping. Oxygen therapy was initiated and thoracic auscultation revealed a very slow and uneven heart rate. Breathing progressed to agonal breaths. Chest compressions commenced to no avail and the heart stopped shortly after.

# Gross Description:

A 0.36g male Macaca nemestrina in poor BCS (1/5) was presented for gross necropsy.

The stomach was severely inflated with air, likely due to agonal breaths. There was milk present in the stomach. There was scant digesta present throughout the rest of the GIT. The kidneys appeared pale

and mottled with tiny dark spots. The lungs were mottled lite pink and dark purple. No other gross abnormalities were detected.

Gross Diagnosis(es): suspect acute aspiration pneumonia.

Histological Findings:

The distal ileum, cecum and colon have severe, multifocal ulcerations with fibrinosuppurative crusts/dipthenilic membranes, and underlying submucosa has pyogranulomatous to granulomatous to deeper fibrosing and granulomatous inflammation that is moderate to extensive. Non-ulcerated large intestinal mucosa has moderate, multifocal, pyogranulomatous inflammation with scattered to moderate numbers of crypt abscesses. Other areas of small intestine and stomach are unremarkable.

Pancreas has moderate zymogen depletion, and adipose has multicentric areas of moderate atrophy (essential adipose is present).

Sections of spleen, lymph nodes, liver, gall bladder, heart, kidneys, lungs, seminal vesicle and skin are unremarkable.

Final Principal Diagnosis(es):

 Severe, multifocal, ulcerative and fibrinosuppurative to granulomatous and fibrosing (chronicactive) typhylocolitis

Histology Comments:

Demise was due to the typhylocolitis primarily. Small size and poor body condition (from small birth weight and inadequate nursing) also could have easily predisposed the animal to the bacterial infection, and at least made the infection more clinically severe.

Common etiologic agents of the typhylocolitis include Shigella, Salmonella, Campylobacter and Yersinia sp.

There was no evidence of aspiration in the numerous samples of lung examined.

Please contact either of us with any questions or comments.

Pathologist CMM (gross)/RM (histo)

## DIAGNOSTIC LABORATORY NECROPSY REPORT

Requester Species	Colony Mn	Investigator <u>Colony</u> Animal I Requester's Phone	D #Z20022
Date of Death	9 Feb 20	_ Date of Necropsy <u>9 Feb 20</u> Time	Pathologist <u>NIRC</u>
Nutritional Con	dition:	🗆 Adequate 🗆 Marginal 🛛 🖾 Poor	□ Obese
Other Tests Re	equired:	🗆 Sero 🔲 Micro 🗐 Parasit	Other
Other Diagnos	tic Sample	s	

Clinical History and Gross Findings:

600 gram, neonatal, pig-tailed macaque part of SPF colony at NIRC, from dam J03187, found dead with no gross lesions.

Histological Findings:

Histologic appearance of many tissues/organs is consistent with a neonate.

Adipose has multicentric, extensive depletion including pericardial and perirenal adipose, and pancreas has moderate, diffuse zymogen depletion. Thymus is inactive/depleted with moderate necrosis/apoptosis and with minimal suppuration in areas of necrosis. Lymph nodes, GALT and spleen have inactive follicles/extensive depletion.

Sections of liver, heart, kidneys, lungs (expanded), GI tract (extensive autolysis and some ingesta evident), thyroid gland, muscle, and skin are unremarkable besides autolysis.

Final Principal Diagnosis(es):

 Extensive, multicentric adipose and lymphoid (lymph nodes, spleen, GALT and thymus) depletion, and with diffuse, moderate, pancreatic zymogen depletion

Histology Comments:

The most significant findings indicate inanition with evidence of immunosuppression that likely was secondary to inanition. It is suspect the animal was abandoned by the dam and had resultant inadequate suckling/hypoal/mentation.

Accession # 20-054 Submission Date 20 Mar 20 Please contact me with any questions, comments, or concerns,

Pathologist RM

Accession # 21-005 Submission Date 5 Jan 21

University of Washington National Primate Research Center

## DIAGNOSTIC LABORATORY NECROPSY REPORT

Date of Death_	12/312020	Date of N	vecropsy_	12/31/2020	Time 0900	Pathologist_	SY	_

X Poor

C Obese

Nutritional Condition: 

Adequate Marginal

Other Diagnostic Samples

Type of report I Final 8 Jan 21 I Preliminary Gross Amended

**Clinical History:** 

Z20186 (born 11/18/20, ear tattoo "S-I") was first examined on 11/24/20 and noted to be in marginal body condition (2/5 BCS), weighing 450g during her new infant exam. The dam (M01119) was noted to have one functional mammary gland. Dam/infant were moved to the hospital for monitoring. Subsequent weight checks showed weight gain on 11/30, 10g loss on 12/08, and a 10g loss on 12/15 with ~5% dehydration (treated with SQ LRS). One the following day (12/16), the infant was reported for dehydration. During the physical exam, it was noted that an additional 10g had been lost, dehydration was present (~5-7%), and the infant was weak. The decision was made to remove the infant from the dam for intensive care in the nursery. In the following 2 weeks (12/17-12/31) the infant was pale, had mid/moderate abnormal mentation, a weak suckle response, was unable to maintain hydration, and continued to lose/not gain weight despite treatments with steroids, antibiotics, antidiarrheal medications, subcutaneous fluids, and bottle feedings q2hrs (~10ml per feeding). On 12/27 the decision was made to switch from regular formula to soy formula to treat potential malabsorption/maldigestion issues. On 12/30, the animal was transitioned onto a high caloric soymilk diet. Radiographs taken on the same day revealed no significant abnormalities.

On the morning of 12/31, rectal temperature was 95.4F and active warming commenced until a temperature of 98.0F was achieved. Feeding proceeded as per normal. Cardiac arrest occurred shortly after feeding was discontinued.

Gross Description:

Examined is a 0.46 kg, intact, 43-day-old (1 month 13 day old), female pig-tail macaque in marginal body condition (BCS 1.5/5). Externally, the skin appears pale in coloration. The abdomen appears mildly bloated. The tongue has white material adhered to the dorsal surface, likely milk residue. The hard palate and skull fontanelle are closed and appear normal. There is mild yellow fecal staining around the perineum

Thoracic cavity: No free fluid is found in the thoracic cavity and the diaphragm is intact. The lungs appear pale in coloration with focal regions of red discoloration likely due to post-mortem congestion. All sections of collected lung float in formalin. The heart appears subjectively small in size. The heart and pericardial sac were submitted en bloc in formalin for further anatomic review of vasculature, valves, and chambers.

Abdominal cavity: No free fluid is present in the abdominal cavity. The liver appears normal in size and is normal in coloration; the texture appears normal. The liver and associated vasculature was submitted en bloc for anatomic evaluation. The gallbladder is minimally distended and intact. The spleen is normal in color and size. Both kidneys are normal in size and color. The adrenal glands appear normal. The urinary bladder is completely empty of urine. The GI tract is gas distended diffusely. The stomach appears large and distended with moderate amount of gas and liquid ingesta. The stomach wall appears thin and translucent. There is moderate digesta present throughout the length of the GI tract. The intestinal mucosa coloration ranges from yellow to tan intermittently along the entire length. The reproductive tract appears grossly normal.

Skull: The brain and pituitary appears WNL.

Gross Diagnosis(es):

- 1. Low adiposity
- 2. Microcardia
- 3. Gastric aerophagia and distension

### Histological Findings:

Multiple sections of large intestine have moderate to extensive and often widespread mucosal ulceration with fibrinosuppurative lining (diphtheritic membranes), and there is massive luminal bacterial proliferation, and suppurative to pyogranulomatous lamina propria to submucosal inflammation with reactive granulation tissue formation and submucosal vasculitis. Where mucosa is present there is similar lamina propria infiltrate and moderate to large numbers of crypt abscesses. Stomach and small intestine are unremarkable besides early villar blunting and fusion of small intestine.

Lymph nodes and spleen have extensive lymphoid hypoplasia. Adipose has disseminated and multicentric, moderate to extensive adipose depletion.

Sections of brain, liver, gall bladder, heart, kidneys, lungs, pancreas, muscle, and skin with mammary gland are histologically unremarkable.

Final Principal Diagnosis(es):

- Severe, multifocal to widespread, ulcerative, fibrinosuppurative to pyogranulomatous and fibrosing colitis with diphtheritic membranes
- 2. Severe, diffuse and multicentric lymphoid hypoplasia: spleen and lymph nodes
- 3. Moderate to severe, multicentric and disseminated adipose depletion

### Histology Comments:

Proximal cause of death was likely fluid and electrolyte loss and toxemia/septicemia due to the severe colitis. The causative agent was likely bacterial with common agents including *Shigella* (favored), *Salmonella.* Yersinia and possibly others. Notably, the multicentric lymphoid depletion and adipose depletion suggest predisposing factors of immunosuppression and marginal nutritional status respectively.

Please contact either of us with any questions, comments or concerns.

Pathologist SY (gross)/RM (histo)

## DIAGNOSTIC LABORATORY NECROPSY REPORT

Requester Species	Colony Mn		esligator <u>Colo</u> s Phone <u>(</u> 2		1.7 (1100 - Contraction of the C	3	
Date of Death	01/21/20	21_Date of	Necropsy_08/	20/2020_Time	0930	_Pathologist _	AF
Nutritional Con	dition	🗆 Adequ	ate 🗆 Margina	al 🛛 Poo	or 🗆 Obese		
Other Tests R	equired:	🗆 Sero	□ Micro	Parasit	D Other		
Other Diagnos	tic Sampli	es					

**Clinical History:** 

Z21003 presented as found deceased in enclosure in the AM with dam (L06185) still holding infant. Animal's birth date was 18Jan2021 and was reported for looking small but grasping and in the correct position for nursing.

Gross Description:

Examined is a 303 gram, intact, female pig-tail macaque in poor body condition (BCS 1.5/5). Externally, there is a small section of dried umbilicus attached, and there are no external wounds evident. There is mild to moderate autolysis present.

Thoracic cavity: No free fluid is found in the thoracic cavity and the diaphragm is intact. All sections of collected lung float in formalin. The remainder of the respiratory system is otherwise grossly unremarkable. The heart appears normal in size. No abnormalities are noted of the valves within the heart.

Abdominal cavity: No free fluid is present in the abdominal cavity. The reproductive tract appears grossly normal. The stomach and entire length of the GI tract are devoid of material. There is mild amounts of gas present within the intestines. Liver, kidney, spleen, and remainder of abdominal organs all appear grossly WNL.

Skull. The brain and pituitary appear grossly normal. The comeas are dry and wrinkled and both eyes were incidentally ruptured during attempted collection. Remainder of the skull organs appear grossly WNL.

Gross Diagnosis(es)

1. Malnutrition - probable hypoglycemia

Accession # 21-013 Submission Date 22 Jan 21

## Gross Comments:

Suspect cause of death was due to failure to nurse and resultant hypoglycemia. Dam is doing well. Tissues/organs will not be evaluated histologically unless the dam develops clinical signs.

Pathologist AF (gross)

University of Washington National Primate Research Center

### DIAGNOSTIC LABORATORY NECROPSY REPORT

Requester	Colony	Investigator	Colony	Animal ID #	Z20158
Species	MN	Requester's Phone	(206)	685-1842	

Date of Death 05/11/2	021 Date of Necropsy 05/11/2	021 Time 1730 Pathologis	stAF
Nutritional Condition	Adequate 🕅 Marginal	Poor D Obese	

Other Tests Required: Sero Micro Parasit Other

Other Diagnostic Samples

Type of report: S Final 18 May 21 Preliminary Gross Amended

**Clinical History:** 

Z20158 presented late afternoon 05May2021 for being reported with audible breathing and increased respiratory effort. On initial physical exam, the animal had audible respirations with slight increased effort, mucous membranes were pink, adequately hydrated, and was otherwise unremarkable. Radiographs performed showed mild pneumonia in the right caudal lung field, suspect due to aspiration. The animal was pulled to hospital and started on dexamethasone, aminophylline, and Naxcel. Respiratory condition was monitored overnight by staff and no further audible breathing or abnormal effort was reported. While in hospital, the animal was treated on the dam daily (dam under sedation). When there was a stressor in the room (cleaning, etc.) the infant was reported with mild audible breathing without abnormal effort, and respiratory sounds would return to normal soon after the stimulus ceased. 11May2021 late afternoon the animal was reported for labored breathing with severe audible respirations and effort. The animal was T: 101.1F (armpit temp), open-mouth breathing, there was significant audible sounds in the upper and lower respiratory tracts on inspiration and expiration, slight blue-coloration to lips, and significant abdominal effort observed. Emergency treatment was provided including flow-by oxygen. SPO2 readings were between 89% to 94% while on 100% oxygen. The animal briefly improved slightly in that it had closed-mouth breathing and a return to normal coloration. but otherwise the increased respiratory effort remained unchanged. The animal was placed in an isolate with flow-by O2 to serve as an oxygen chamber and the animal returned to open-mouth breathing with slight blue coloration to lips, with no change in the increased respiratory effort. The animal was then observed to have a seizure. Due to the lack of response to therapy, humane euthanasia was elected Necropsy was performed immediately following.

Gross Description:

Examined is a 0.65 kg, intact, 1 month old, female pig-tail macaque in marginal body condition (BCS 2/5). Externally, the haircoat has a greasy appearance and there is a scant amount of dark-red, liquid stools from rectum. There is a small superficial abrasion on the tip of the tongue.

Accession # 21-067 Submission Date 13 May 21 Thoracic cavity: No free fluid is found in the thoracic cavity and the diaphragm is intact. The left and right lung fields have focal areas of dark-red, consolidated areas near the main stem bronchi that make up about 5-7% of the entire lung fields. Cranial and caudal lung fields affected. The remainder of the lungs are pale-pink and remain mildly inflated when sectioned and texture WNL. There hilar lymph nodes are mild to moderately enlarged. All section of lung float in formalin. The heart appears normal in size. No abnormalities are noted of the valves within the heart. Sections of lung and hilar lymph nodes are collected in formalin and frozen.

Abdominal cavity: No free fluid is present in the abdominal cavity. The liver, kidneys, reproductive tract, and spleen were grossly WNL. The GI tract is gas distended diffusely and mostly devoid of digesta. The stomach is adequately sized and contains minimal amounts digesta. The cecum is dark red and is moderately distended with thick, liquid, dark-red material. The remainder of the large intestine is gas distended and unremarkable. Mesenteric lymph nodes were adequate in size.

Skull: There is a mild amount of CSF present when sectioning the skull. The cerebral hemispheres and cerebellum appear WNL. The pituitary appears WNL. There is a focal, superficial abrasion on the tip of the tongue (collected). Nasal cavities appear grossly normal. Remainder of the tissues in the skull appear WNL.

Gross Diagnosis(es):

- 1. Multifocal, locally extensive, acute pneumonia
- 2. Moderate, hemorrhagic enterocolitis

#### Gross Comments:

The pulmonary discoloration and congestion suggests pulmonary pathology; histology is required to further elucidate. The discoloration of the cecum suggests GI pathology and histology is required to further classify the findings. The abrasion on the tongue is likely secondary to the distressed respirations of the animal.

### Histological Findings:

Sections of lungs have multifocal, moderate to severe and multifocally effacing, primarily alveolar, suppurative to less often pyogranulomatous infiltrates, and with moderate, multifocal extension of inflammation into bronchioles and bronchi.

Sections of large intestine have mild to moderate, multifocal lamina propria suppuration, and also with increase in lymphocytes, plasma cells, macrophages and eosinophils. Submucosa has mild to moderate, perivascular inflammation that most often is granulomatous with rare neutrophils. There also are areas of moderate to extensive spirochetosis. Small intestine has early/mild to moderate, multifocal villar blunting and fusion, and small and large intestine have moderate increase in mucosal cell tumover/apoptosis. Sections of stomach are unremarkable.

Sections of brain, lymph node, spleen (added 28 May 2021), liver, gall bladder, heart, kidneys, tongue, skin and skeletal muscle are unremarkable.

Final Principal Diagnosis(es):

- 1. Severe, multifocal, suppurative to pyogranulomatous pneumonia
- 2. Moderate, multifocal, suppurative colitis

## Histology Comments:

Demise was due to the acute to subacute pneumonia of probable bacterial etiology. The most common causative agent in macaques is *Streptococcus pneumoniae* although other agents such as *Klebsiella pneumoniae* are possible as well.

The colitis also was likely bacterial, with common agents including *Shigella*. Yersinia, Salmonella and Campylobacter or others, and the colitis was contributing moderately to demise as well. The organisms described should be considered commensals.

Please contact either of us with any questions, comments or concerns.

Pathologist AF (gross)/RM (histo)

Accession # 21-077 Submission Date 3 Jun 21

University of Washington National Primate Research Center

## DIAGNOSTIC LABORATORY NECROPSY REPORT

Requester	Colony	Investigator	Colony	Animal ID #	Z21094
Species	MN	Requester's Phone	(206)	606.0501	

Date of Death_	05/27/2021	Date of Necropsy_	05/27/2021	Time 1100	Pathologist	CMM
					2	

Nutritional Condition: Adequate X Marginal XPoor Dobese

Other Tests Required: 
Sero Micro Parasit Other\_

Other Diagnostic Samples

Type of report: Second Final \_10 Jun 21 \_\_\_ Preliminary \_\_\_ Gross \_\_\_ D Amended \_\_\_

Clinical History:

Z21094 was delivered by emergency c-section on 5/25/21 after it was discovered that the fetal heart rate was 60 bpm during a semiannual exam. Estimated delivery date for the infant was ~June 8<sup>th</sup> based on previous biparietal diameter measurements. He was ~380g on delivery. The dam did not accept the infant and surrogate attempts were not successful. No rooting behavior was observed on the surrogate. The infant was found deceased in the isolette at the 10pm bottle feeding on 5/27/21.

Gross Description:

Examined is a 340g, 2-day old, intact, male pigtail macaque in marginal to poor condition (BCS 2/5). Externally, there is thick black feces present in the perianal area.

Thoracic cavity: The diaphragm is intact and there is no free fluid in the thoracic cavity. There are several purple areas on several lung lobes on the dorsal surfaces. All lobes appear inflated. There are visible rib imprints on the ventral surface of the right caudal lung lobe. All sections of collected lung float in formalin. The heart appears normal in size.

Abdominal cavity. No free fluid is present in the abdominal cavity. The reproductive tract appears grossly normal, The stomach and intestinal tract have adequate amounts of normal digesta present. Liver, kidney, spleen, and remainder of abdominal organs all appear grossly WNL.

The brain appears normal with no gross abnormalities.

Gross Diagnosis(es):

1. Pulmonary edema

Histological Findings:

Lungs have severe, multifocal, sometimes effacing suppurative to pyogranulomatous and fibrinous inflammation primarily in alveoli and sometimes extending into bronchioles, and also with vasculitis, and there are rare possible bacteria.

Sections of brain, spleen and lymph nodes (inactive), adipose (moderate multicentric depletion), liver gall bladder, heart, kidneys (mild multifocal tubular protein deposition), pancreas and GI tract are histologically unremarkable besides autolysis.

Final Principal Diagnosis(es):

- 1. Severe, multifocal, fibrinosuppurative to pyogranulomatous pneumonia and vasculitis
- 2. Moderate, multicentric adipose depletion

Histology Comments:

Demise was due to pneumonia that likely was bacterial. The distribution of lesions and vasculitis suggest bacterial sepsis rather than inhalation. Grossly noted body condition and moderate adipose depletion multicentrically suggests hypoalimentation (reduced nursing)/hypoglycemia may have predisposed the animal to infection.

Please contact either of us with any questions, comments or concerns.

Pathologist CMM (gross)/RM (gross)

University of Washington National Primate Research Center

### DIAGNOSTIC LABORATORY NECROPSY REPORT

Requester Species	Colony MN			ny Anima 206) 606.050	1 ID # <u>Z21088</u> 1	
Date of Death	06/02/20	)21 Date of	Necropsy <u>06</u>	/02/2021_Tim	e <u>1830</u> Path clogist	CMM
Nutritional Co	ndition:	X Adequat	te Marginal	Poor	🗆 Obese	
Other Tests F	Required:	🗆 Sero	□ Micro	Parasit	🗇 Other	_
Other Diagno	stic Sampl	es				

**Clinical History:** 

Z21088 was observed having a seizure (status elipticus) in group enclosure while on the dam at ~1100 on 6/2/21. The animal was pulled immediately for emergency medical treatment. The seizure ceased with the administration of midazolam. On physical exam the following was noted: ~10 dehydration by skin tent, severe abdominal boat, pale mucous membranes. The following treatments were administered: Ceftiofur, Dexamethasone, LRS/B comp. Iron, Ondansetron, and Dextrose. Flow by Oxygen and warming therapy commenced. Blood glucose was WNL and PLRs were intact. Initial xrays indicated severe gas distension of the stomach, transverse and descending colon. Follow up xrays revealed movement of gas distension towards the lower colon and metoclopramide was administered to help with gas passage, resulting in the passage of large amounts of yellow, foul-smelling, liquid feces. The animal never regained appropriate mentation and eyes remained unfocused and do not track objects/light. The respiratory pattern deteriorated throughout monitoring with alternating slow and fast/panting breathing patterns, with occasional bouts of apnea. Small milk feedings were slowly provided. At ~6pm, focal seizures began in the left arm, followed shortly by facial twitching, at which point midezolam was administered. Seizures progressed to include the left leg and additional midazolam was administered. The decision for human euthanasia was made based on poor clinical response and poor prognosis. Euthanasia solution was injected both IP and IC.

#### Gross Description:

Examined is a 630g, 20-day old, intact, female pigtail macaque in adequate condition (BCS 2,5/5). Externally, there is yellow liquid feces in the perianal area.

Thoracic cavity: The diaphragm is intact and there is no free fluid in the thoracic cavity. All lung lobes remain inflated with a foamy external appearance. All lobes are lite tan in color with diffuse brown patches.

Abdominal cavity. No free fluid is present in the abdominal cavity. The reproductive tract and bladder appear grossly normal. The stomach has undigested liquid milk present. The large intestine is severely

Accession # 21-078 Submission Date 4 Jun 21 distended with orange/red discoloration, distended vasculature, and is full of yellow fluid feces. The ileocecal junction and cecum are white in color. Liver, kidney, spleen, and remainder of abdominal organs all appear grossly WNL.

The brain appears normal with no gross abnormalities.

Gross Diagnosis(es):

- 1. Pneumonia
- 2. Severe distension of the large intestine
- 3. Severe diarrhea

Histological Findings.

Large intestine has moderate, multifocal crypt abscesses. Stomach and small intestine are unremarkable.

Sections of brain, lymph nodes, spleen (reactive endothelium), liver, gall bladder, adipose (adequate), heart, kidneys, lungs and pancreas are unremarkable.

Final Principal Diagnosis(es):

1. Moderate, multifocal, colonic crypt abscessation

Histology Comments:

A cause of the seizures is not identified histologically. This indirectly supports a congenital or genetic cause.

The large intestinal lesions were only moderate and of limited clinical significance.

Please contact either of us with any questions, comments or concerns

Pathologist CMM (gross)/RM (histo)

University of Washington National Primate Research Center

### DIAGNOSTIC LABORATORY NECROPSY REPORT

Requester Species	Colony MN			1yAnimal 06) 606.050	ID # 1
Date of Death	06/28/2	021 Date of N	ecropsy <u>06/</u>	2182021 Tim	e 0930_Path clogistCMM
Nutritional Co	ndition:	Adequate	XMarginal	Poor	🗆 Obese
Other Tests F	Required:	🗆 Sero	□ Micro	🗆 Parasit	Other
CT 20122 / 1 2 2 2 2 2 2					

**Clinical History:** 

Z21109 was born overnight/early morning on 6/27-6/28. The infant was noted as deceased during morning checks (~630AM). This was the Dam's (Z16193) first pregnancy/birth.

Gross Description:

Examined is a 390g, intact male pigtail macaque in marginal condition (BCS 2.5/5). Externally, the tip of the left ear was chewed, the penis/scrotal area is dark purple/black color and the penis is missing, there is a moderate bruise on the left side of the ventral thorax, the umbilicus is gone with dark purple bruising in the surrounding area, there is a dark bruise on the chin and the upper left lip, and the tail tip is black and appears necrotic (~1cm distally) followed by an area of dark purple coloration in the immediate proximal ~1cm area.

Thoracic cavity: The diaphragm is intact and there is no free fluid in the thoracic cavity. The lungs were normal pink in color and floated in formalin. The heart appears normal in size,

Abdominal cavity: No free fluid is present in the abdominal cavity. The reproductive tract appears grossly normal. The stomach is empty with no evidence of nursing and the intestinal tract is full of a dark firm material (assume meconium). The cecum is firm and full of dark firm material (assume meconium). Liver, kidney, spleen, and remainder of abdominal organs all appear grossly WNL.

Gross Diagnosis(es).

1. Open

Gross Comments:

The external lesions noted likely occurred after death.

Accession # 21-105 Submission Date 29 Jun 21 Histological Findings:

Sections of spleen, lymph nodes, adipose (adequate), liver, gall bladder, heart, kidneys, lungs (expanded), pancreas, GI tract, skin, muscle and testicle with epididymis are unremarkable besides autolysis.

Final Principal Diagnosis(es): 1. Unremarkable tissues/organs

Histology Comments:

Significant lesions are not identified histologically. Lack of lesions in concert with history and gross findings suggest hypoglycemia (secondary to inadequate suckling) as cause of demise.

Please contact either of us with any questions, comments or concerns

Pathologist CMM (gross)/RM (histo)

Accession # 21-116 Submission Date 8 Jul 21

University of Washington National Primate Research Center

### DIAGNOSTIC LABORATORY NECROPSY REPORT

Date of Death 07/01/2	021 Date of N	ecropsy_07/	01/2021_Time	0830 Path clogist	CMM
Nutritional Condition:	Adequate	Marginal	XPoor	Obese	
Other Tests Required:	🗆 Sero	□ Micro	Parasit	D Other	

Other Diagnostic Samples \_

Type of report: Second Final 23 Aug 21 Preliminary Gross Amended

**Clinical History:** 

Z21108 was born overnight/early morning on 6/25-6/26. On 6/27 the dam (Z16205) was noted for holding the infant awkwardly throughout the day. The dam/infant were pulled to the hospital for maternal/infant bonding that day per on call vet/BMS recommendations. On 6/28 the dam/infant were joined in the nospital by another dam/infant social partner from the same group enclosure to promote maternal bonding. BMS commenced camera monitoring of the situation with no nursing observed throughout the day despite dam holding infant normally. The infant was moved to the nursery for overnight feeding/care and a reintroduction to the dam was done on 6/29 with camera monitoring by BMS. Nursing was sporadically noted throughout the day and the infant subsequently became dehydrated with diarrhea. A clinical decision was made to move the infant to the nursery with treatment for diarrhea/dehydration/overnight and feeding. On 6/30 the infant was evaluated by veterinary and BMS, with the decision to discontinue reintroduction efforts due to the clinical condition of the infant. BMS noted that the infant was not gaze tracking, opisthotonus was present, the infant did not orient towards sounds, and the MRO reflex was absent. Clinical treatments were added for diarrhea and analgesic management. The infant died overnight between 10pm-12am.

Gross Description:

Examined is a 430g, 5 day old, intact female pigtail macaque in poor/marginal nutritional condition (BCS 2/5). Externally there is fecal staining and dried blood in the perianal area. Formula is present in the mouth and around the mouth. There is postmortem subcutaneous blood pooling on the ventral surface.

Thoracic cavity: The diaphragm is intact and there is no free fluid in the thoracic cavity. The lungs were normal pink in color and has a slightly foamy external appearance with some foam present on cut section. The heart appears elongated in size and pale in coloration. The thymus is undersized for animal age.

Abdominal cavity. No free fluid is present in the abdominal cavity. The reproductive tract appears grossly normal. There is formula present in the stomach and dark/mucoid (likely due to treatment with bismuth

for diarrhea) feces in the lower GI tract. Liver, kidney, spleen, and remainder of abdominal organs all appear grossly WNL.

### Histological Findings:

Sections of large intestine have moderate to massive, multifocal ulceration of mucosa with fibrinosuppurative crusts, and submucosa has moderate to extensive mixed (pyogranulomatous) inflammation with vasculitis. Sections of stomach and small intestine are unremarkable.

Sections of lungs have multifocal, moderate to severe and multifocally effacing, alveolar, suppurative to pyogranulomatous infiltrates, and associated with areas of debris and mixed bacteria.

Adipose has moderate to extensive depletion, except for essential adipose which is adequate. Pancreas has diffuse, extensive zymogen depletion.

Sections of brain, lymph nodes and spleen (inactive with moderate to low cellularity/hypoplastic), liver, gall bladder, heart, kidneys, urinary bladder, salivary gland, skin with umbilicus (umbilicus has superficial mixed inflammation with ulceration, and limited to no deeper inflammation) and skeletal muscle are unremarkable besides stated changes.

Final Principal Diagnosis(es):

- Severe to massive, multifocal, ulcerative, fibrinosuppurative to pyogranulomatous colitis with submucosal vasculitis
- Severe, multifocal, suppurative to pyogranulomatous pneumonia associated with debris and mixed bacteria
- Moderate lymphoid hypoplasia: spleen and lymph nodes: with moderate to extensive, nonessential adipose depletion

Histology Comments:

Demise was likely due to a combination of factors, and with the history and overall findings the favored scenario is an infant with chronic hypoalimentation leading to a weak animal with a poorly developing immune system, secondary colitis, and aspiration pneumonia.

The colitis was likely bacterial, with common agents including Shigella, Yersinia, Salmonella and Campylobacter or others, and the colitis contributed significantly to demise.

The acute to subacute pneumonia also is of probable bacterial etiology, and the presence of debris and mixed bacteria suggests aspiration pneumonia. The pneumonia also contributed significantly to demise.

Please contact either of us with any questions, comments or concerns.

Pathologist CMM (gross)/RM (histo)

Accession # 21-122 Submission Date 18 Aug 21

University of Washington National Primate Research Center

## DIAGNOSTIC LABORATORY NECROPSY REPORT

Requester Species	<u>Colony</u> Investigator <u>Colony</u> Animal ID # <u>Z21145</u> <u>MN</u> Requester's Phone <u>(</u> 206) 606.0501
Date of Deat	n <u>08/17/2021</u> Date of Necropsy <u>08/17/2021</u> Time <u>0900</u> Pathologist <u>CMM</u>
Nutritional Co	ondition: XAdequate Marginal Poor 🗆 Obese
Other Tests F	Required: 🗆 Sero 🛛 Micro 🗇 Parasit 🖾 Other
Other Diagno	ostic Samples
Type of repo	rt: ⊠ Final _31 Aug 21 □ PreliminaryGross □ Amended
Clinical Histo	cA::
	born overnight/early morning on 8/16-8/17. The infant was noted as deceased during ks (~630AM). This was the Dam's (Z14335) second pregnancy/birth.
Gross Descri	ption:
Examined is a abnormalities	a 530g, intact male pigtail macaque in good condition (BCS 3/5). Externally, there were no s detected.
	ity: The diaphragm is intact and there is no free fluid in the thoracic cavity. The lungs were a with diffuse mottling and all sections floated in formalin. The heart appears subjectively
The reproduc	avity: A moderate amount of clear straw-colored free fluid is present in the abdominal cavity, tive tract appears grossly normal. The stomach is empty with no evidence of nursing present throughout the intestinal tract. The remainder of abdominal organs appear grossly
Gross Comm	ents: Histology is pending.
Histological F	indings:
Lungs are ex	panded and have multifocal, moderate alveolar deposition of amniotic cells and debris.
kidneys, pane	rain, spleen, lymph nodes, adipose (adequate), liver (congested), gall bladder, heart creas, GI tract, skin with umbilicus and muscle, and umbilical cord are unremarkable of minor change.

Final Principal Diagnosis(es):

- 1. Moderate, multifocal, alveolar deposition of amniotic cells and debris
- 2. Otherwise unremarkable tissues/organs

Histology Comments:

Diagnosis #1 suggests dystocia with a live infant that may have been weakened with reduced ability to nurse. This in concert with history and gross findings, particularly lack of evidence of nursing, suggest hypoglycemia as cause of demise.

Please contact either of us with any questions, comments or concerns,

Pathologist CMM (gross)/RM (histo)

## WaNPRC Records Review

October 30, 2017 at 1pm Location: HSB I-421 Members present: WaNPRC: CH, JD, JW TB, IACUC: JFI, JPVH, LJE, JS, Support: STI, KSH

## 1. Protocol Reassignments:

- a. 153 assignments, 44 re-assignments
- b. Made comment to ask for more detail when they are re-assigned. What protocol are they coming from?
  - Update on 10/30: No change was made. WaNPRC will include this information for the next meeting in April 2018.

## 2. Adverse Events and Spontaneous Deaths:

- ABC:
  - a. In the last 6 months: 3 infants died of trauma, 16 total cases since 2013, 7 of 16 occurred when no male was present, deaths attributed to males=6. The only consistency seems to be seasonal, during storms in Arizona. Rate of trauma is .75%.
  - b. 3 spontaneous infant deaths from pneumonia, sepsis and intestinal disease.
  - c. 36 infants were born and 6 infants died between April 1 and September 30.
  - d. Valley Fever continues to be an issue. Discontinued medicated food due to newer FDA regulations, so it was difficult to obtain medicated food until recently. They have started the medicated food again.
  - e. ABC is using the nursery more often over the last few months.
- New Iberia had 2 trauma deaths around June/July 2017.

## 3. Clinical Cases (I-Wing):

- a. Kiem project: Z15204 found dead with bloat.
- b. Ho project: Z15033 died suddenly from thrombus in pulmonary trunk.
- c. Kean project A13226: Animal was sedated and while infusing red cells back into monkey it went into cardiac arrest. Researchers tried to do CPR. Assumed to be an idiopathic anesthetic death. Necropsy was unremarkable.
- d. Walton project A14221: Animal was ataxic after behavior testing, treated with dexamethasone and she was better. Her behavioral performance went down but her social partner had recently died. They continued to test her but she wasn't doing well. They stopped testing her and treated her for a possible infection. She was euthanized 05-05-17. At necropsy, they found infection. Her social partner also had an infection. This group is on vet monitoring now but no animals are currently assigned to the project. Both animals were MRSA positive.

## 4. Behavior Management:

- Behavioral Monitoring
  - a. 17 open behavioral cases = 1.8%
    - 7 non-injurious self-biting
    - 8 over-groom/hair-pluck
    - 2 locomotor stereotypy
  - b. We have conducted 19,818 behavioral observations recorded in ARMS in the last year
    - 13,170 in Seattle
    - 6,648 in Arizona
- Socialization
  - a. We have conducted introductions for 756 animals in Seattle in the last year
  - b. Percent of non-exempt animals socialized
  - c. Both Facilities 85%
  - d. Seattle 74%
- Socialization for Animals on Projects
  - a. 365 animals on projects (628 total in Seattle)
    - 138 Socialized in full contact
      - 70 protected contact
      - o 26 infants in periodic contact
  - b. 112 Project Exemptions
  - c. 85 Veterinary Exemptions
  - d. 31 In the Process of Being Socialized

## 5. Animal Observations noted during site visits:

- a. Z14095: Arizona one animal observed to be self-grasping. Socialized and is doing well.
- b. Z12048: Pregnant female with jacket, didn't adjust well. Jacket was removed. Reevaluating jacket training SOP.
- c. 2 pregnant animals with alopecia, probably transport stress, as they came up from ABC.
- d. Squirrel monkeys: They are older and have medical problems that are being monitored.
- e. A17212: Lesions on dorsal wrists. They've healed now. Animal is fine.
- f. Alopecia cases: A15112 was socialized, A15104 and A15108 are being socialized now. A social pair in ARCF have had alopecia for a long time and even social housing isn't helping it. Alopecia is very difficult to treat.

- SR buprenorphine injection site had severe reaction. Currently looking to switch to 10 mg/mL solution.
  - **Update on 10/30:** Since the last records review 568 administrations of SR buprenorphine have occurred. There were a handful of reactions, but most involved only transient swelling that resolved.
- Biscuit counting separation for eating and assessing food consumption. Implemented for monitoring of the nutritional status of the animals. Looking for a decrease in the number of obese animals and clinical disease related to overeating. Asked for update at the next records review meeting.
  - Update on 10/30: Discontinued unless animals are fat or skinny.



November 19, 2021

Jacquelyn Tubbs olawdco@od.nih.gov Office of Animal Welfare, NIH 6700B Rockledge Drive, Suite 2500, MSC 6910 Bethesda, MD 20892

Re: Animal Welfare Assurance A3464-01 [OLAW Case 11N]

Dear Dr. Tubbs,

Detailed below is our response to the request for further details as outlined in your letter dated October 28, 2021.

Please describe the biosecurity measures in place to identify and prevent the spread of the infectious pathogens identified on page 1 of 7 in the report provided by PETA.

WaNPRC performs routine screening for infectious pathogens and additional screening as warranted based on clinical signs. During semi-annual health assessments, NHPs undergo routine screening for MTBC (tuberculosis) by skin test with Mammalian Old Tuberculin; as well as serologic testing for multiple enzootic primate viruses (including SRV, STLV, SIV, and B virus); *Trypanosoma cruzi*; and *Coccidioides* if in Arizona or shipped from Arizona. All *Coccidioides* seropositive animals are treated with fluconazole. If requested by an investigator or if animals show clinical signs of a possible infectious disease, they may be tested for *Campylobacter*, *Shigella*, *Salmonella*, *Cryptosporidium and Vibrio* by multiplex PCR or culture and treated as appropriate. Animals are screened for West Nile virus antibodies or MRSA by culture if warranted by the study assignment.

Please describe current practices for assessing the health status of primates prior to their transfer/transport to other animal facilities.

Animals to be transferred/transported to other animal facilities undergo complete physical examination prior to shipment, and animals with clinical evidence of infectious disease are not shipped. All animals are screened for tuberculosis within 30 days of shipment. *T. cruzi* status is disclosed to any potential purchaser. Upon request, animals are screened for *Campylobacter, Salmonella, Shigella, Cryptosporidium, Vibrio*, and any other requested specific pathogens prior to shipment.

Please describe corrective measures implemented to ensure WaNPRC remains current and compliant with state and local regulations regarding the transfer/transportation of animals in these colonies.

In 2021, we received a Notice of Correction regarding errors we made in interstate transport of nonhuman primates. We took this situation very seriously and investigated thoroughly. We discussed our plans with the State Veterinarian and others and instituted the following corrective actions:

 We now have a Standard Operating Procedure (SOP) for animal shipments, including those from Arizona to Seattle. Records and Logistics personnel and Veterinarians receive this SOP as part of their training requirement to be reviewed annually.

> G80 Gerberding Hall Box 351202 Seattle, Washington 98195-10202 206.616.0804

University of Washington National Primate Research Center

### DIAGNOSTIC LABORATORY NECROPSY REPORT

Requester Species	MN		estigator <u>Col</u> 's Phone <u>(</u>		mal ID # 1842	#J06251	<u>-</u>	
Date of Death	06/20/20	21 Date of	Necropsy_06	5/20/2021	Time	1100	_Pathologist _	AF
Nutritional Co	ndition	🗆 Adequ	ate 🗆 Margi	nal 🗆	Poor	🛛 Obese		
Other Tests R	equired:	C Sero	□ Micro	🗆 Para	sit 🗆	Other		_
Other Diagnos	stic Sampli	85						

**Clinical History:** 

J06251 presented as found down in her enclosure and minimally responsive. Animal was QAR and vocalizing at time of sedation. PE findings: T:99.1F P:150, ~5-7% dehydrated, BCS 4-4.5/5, mildly harsh lung sounds on the left side with an abnormal thump sound intermittently at the completion of the inspiratory breath, mucous membranes pale to pale pink, pupils dilated, animal vocalized on abdominal palpation with no specific isolation in location, mild amount of yellow-liquid fluid expelled from the mouth and nose, remainder of PE was unremarkable. Animal was started on flow-by O2, emergency doses of IV steroids, fluids, buprenorphine and anti-emetics. Survey radiographs were obtained- lobar sign present in the caudal left lung field along with generalized interstitial pattern in all lung fields. Abdominal ultrasound showed the lining of stomach thickened and contrast of cortex to medulla in kidneys was subjectively decreased. CBC/Chem/electrolytes preformed and cocci collected with results showing increased ALT and bilirubin, mild hypoalbuminemia, and mildly low chloride. BP was initially 40/20 and SP02 ranged from 92% to 97%. The animal's vitals remained stable and BP increased to 60/25. Her mucous membranes would fluctuate from grey-pale to pale-pink. Following ~2 hours of emergency treatments, the animal had not recovered from sedation and a moderate amount of yellow-liquid again regurgitated from the mouth and nose. The animal abruptly went into cardiac arrest following the regurgitation event, IV epinephrine and chest compressions started and an irregular heart beat was recovered. Euthanasia was elected shortly following this event due to lack of response to treatment and poor prognosis. Necropsy was performed about one hour post-euthanasia.

### Gross Description:

Examined is a 12.12 kg, 14 year old, intact, female pig-tail macaque in obese body condition (BCS 4-4.5/5). Externally, there is an IV catheter in the left saphenous vein. There is mild yellow staining around the nares and mouth. There is mild autolysis present.

Thoracic cavity: No free fluid is found in the thoracic cavity and the diaphragm is intact. There are locally extensive areas of dark-purple, consolidated lung in both the left and right lung fields, more severely on the left side with approximately 30% of the lung field affected. The remaining lung lobes had a bubble-

Accession # 21-098 Submission Date 22 Jun 21 wrap texture and did not deflate entirely. All sections of collected lung float in formalin. The remainder of the respiratory system is otherwise grossly unremarkable. The heart appears normal in size. No abnormalities are noted of the valves within the heart.

Abdominal cavity. No free fluid is present in the abdominal cavity. The liver appears normal in size and color. The gallbladder is slightly distended and intact. The spleen is normal in color and size. Both kidneys subjectively have decreased contrast between the cortex and medulla, and are normal in size. Both adrenal glands were friable and difficult to collect. The urinary bladder is empty.

The stomach is adequately sized and is moderately full of yellow-liquid material. The walls are subjectively thickened and there are multifocal regions of the fundus with small, pinpoint, partial-thickness erosions and dark-red coloration. Multiple sections of stomach are collected. The duodenum, jejunum, and ileum are filled with dark red, thick, liquid material. There are multifocal sections of jejunum ranging from 1 to 5 cm in length where the mucosa is dark-red. Two sections of jejunum are collected and labeled in cassettes Jej and Jej 2. The cecum, colon, and rectum are normal in coloration and contain a small amount of formed stools. No mesenteric lymph node was able to be identified and collected due to the amount of fat present. The reproductive tract appears grossly normal.

Skull: The brain and pituitary appear grossly normal; remainder of the tissues in the head and skull appear grossly normal.

Gross Diagnosis(es):

- 1. Multifocal and locally extensive pneumonia
- 2. Gastritis with suspect ulceration
- 3. Hemorrhagic enteritis

#### Gross Comments:

Pulmonary discoloration and abnormal texture will need histopathology to further elucidate. The suspect gastric ulcerations will need histopathology to determine the extent of the damage to the mucosal lining (if any). The abnormal coloration of the contents of the small intestine will require histoapth to further identify the source of the suspect GI bleed.

### Histological Findings:

Sections of stomach and small intestine have severe, multifocal, mucosal to mural to transmural acute necrosis with suppuration and fibrin deposition to pyogranulomatous inflammation, there are regions of mucosal ulceration in the stomach, and numerous septic thrombi with copious rod bacteria in thrombi and vessels and some regions of vascular necrosis as well. There also are mild to moderate changes in stomach, small and large intestine consistent with IBD/food allergy/hypersensitivity/dietary intolerance.

Heart has mild to moderate, multicentric lymphohistiocytic infiltrate in myocardium and epicardium.

Sections of brain, lymph nodes, spleen, liver (mild to moderate fatty change, lobular collapse and lymphohistiocytic aggregates), gall bladder, kidneys (mild membranoproliferative glomerular change diffusely and multifocal lymphohistiocytic aggregates), lungs (small discrete nodular papillary proliferation of well-differentiated bronchiolar epithelium, and also mild pneumoconiosis and congestion), skin with mammary gland, and muscle are unremarkable besides stated lesions.

## Final Principal Diagnosis(es):

- Severe, multifocal, transmural, fibrinonecrotic to pyogranulomatous gastroenteritis with copious rod-bacterial proliferation and septic thrombi
- 2. Mild to moderate, multifocal, granulomatous myocarditis
- 3. Papillary bronchiolar adenoma

Histology Comments:

Demise was due to the bacterial gastroenteritis and resultant sepsis/toxemia. An agent such as *Clostridium* sp is suspect due to the massive bacterial proliferation. A gram stain is pending and an addendum will follow. Discussed case with clinicians, and a second opinion from AB concurred.

The myocarditis suggests the possibility of asymptomatic Chagas disease although other causes are possible for this clinically silent process. Likewise, the papillary adenoma was an incidental finding.

Please contact either of us with any questions, comments or concerns.

Pathologist AF (gross)/RM (histo)

## ADDENDUM 9 JUL 21 RM

Gram stain reveals the organisms are gram positive cocci in clusters and chains. Notably, another animal in the same enclosure (21-110 Z20164) succumbed to a similar process though with a severe meningitis with similar cocci bacteria and with growth from heart blood of 4+ *Staphylococcus aureus* and 2+ growth of viridans group *Streptococcus* sp. *S. aureus* is the suspect pathogen in both of these cases with less likely the pathogen being *Streptococcus* sp.

## AMENDED DIAGNOSIS #1:

Severe, multifocal, transmural, fibrinonecrotic to pyogranulomatous gastroenteritis with copious gram positive cocci bacterial proliferation and septic thrombi

Accession # 21-110 Submission Date 2 Jul 21

University of Washington National Primate Research Center

### DIAGNOSTIC LABORATORY NECROPSY REPORT

Requester Species	MN		stigator <u>Colc</u> Phone <u>(</u> 2	nyAnimal   206) 606-0501		
Date of Death_	06/30/20	021_Date of N	lecropsy_06	/30/2021_Time	1300 Pathologist	CMM
Nutritional Con	dition:	Adequate	Marginal	X Poor	🗇 Obese	
Other Tests Re	quired:	C Sero	🗆 Micro	Parasit	🗆 Other	
Other Diagnos	tic Sample	es_Swab of v	entricle for b	acterial culture		-

### **Clinical History:**

Z20164 was reported on the evening of 6/29 for being slow and uncoordinated in the group enclosure. The animal was immediately moved to the hospital and TX commenced (fluids, steroids, antibiotics, nutritional support). The following morning, the animal was hunched with moderate dehydrated and labored respirations in the hospital cage; clinical treatment commenced with SQ fluids and additional antibiotics. No abnormalities were detected in thoracic auscultation. An hour later, the animal was noted for lateral recumbency in the hospital cage with pale mucous membranes. Emergency treatment commenced with IV fluids/steroids/potassium, IM iron, PO glucose, gavaged nutrition, and active warming. The animal remained in lateral recumbency with an elevated respiratory rate (~60bpm) and mid harsh lung sounds that were attributed to the respiratory pattern. Heart rate and rhythm were WNL. Monitoring/warming commenced for ~2 hours during which mucous membrane color improved and the animal was responsive to stimuli. At ~1145 the animal stopped breathing and the heart stopped beating.

## Gross Description:

Examined is a 1.63 kg, 0.8 year old, intact female pigtail macaque in poor body condition (BCS 2/5). Externally there is an IV catheter present in the right saphenous vein.

Thoracic cavity: No free fluid is found in the thoracic cavity and the diaphragm is intact. The lungs appear grossly normal. There is a small amount of free slightly hemorrhagic fluid present in the pericardial sac. There is an ~1-1.5 cm dark lesion at the apex of the heart.

Abdominal cavity. There is no free fluid in the abdominal cavity. The surface of the spleen has sporadic pitting with a small pale <2mm nodular lesion at the free edge. There is a moderately hemorrhagic area present at the junction of the pylorus and the duodenum. There are pale rib imprints present on the surface of multiple liver lobes. There is moderate gas distension of the cecum and jejunum. The digestive tract is full of liquid digesta (yellow in cranial part, greenish in caudal tract). The reproductive tract appears grossly normal.

Skull: The brain and pituitary appear grossly normal; remainder of the tissues in the head and skull appear grossly normal.

#### Gross Diagnosis(es).

1. Hepatic edema

#### Histological Findings:

Brain has severe, multifocal fibrinosuppurative to pyogranulomatous infiltrate of leptomeninges with multifocal, copious, cocci bacterial proliferation; bacteria are in clusters and chains.

One section of stomach has moderate numbers of occlusive to near-occlusive, submucosal fibrinosuppurative thrombi with early organization. Another section of stomach has areas of florid cocci bacterial proliferation in crypts. Other sections of stomach, and sections of small and large intestine are unremarkable besides autolysis and mild to moderate, typical, lamina propria infiltrate of/increase in lymphocytes, plasma cells, macrophages and eosinophils.

Liver has moderate numbers of partially occlusive fibrinous thrombi with early organization in medium sized veins. Liver also has mild, multifocal, periportal lymphohisticcytic aggregates, and gall bladder is unremarkable besides autolysis. Sections of lung have few thrombi as per liver.

The heart interventricular septum has a focal, small region of myocellular necrosis with infiltrate of neutrophils, macrophages and lymphocytes. Other sections of heart are unremarkable.

Sections of lymph nodes and spleen (low follicular activity and spleen has reactive endothelium). pancreas, thyroid gland, skin with mammary gland, and muscle are unremarkable.

Final Principal Diagnosis(es):

- Severe, multifocal, fibrinosuppurative to pyogranulomatous leptomeningitis associate with copious cocci bacteria
- Severe, multifocal, submucosal, fibrinosuppurative (septic), venous thrombosis with early organization, and associated with regional, copious, crypt, cocci bacterial proliferation: stomach
- Moderate, multifocal, partially occlusive, hepatic and pulmonary, venous thrombosis with early organization
- 4. Focal, moderate, necrotizing and pyogranulomatous myocarditis
- 5. Low follicular activity: lymph nodes and spleen

#### Histology Comments:

Microbiology of heart blood swab sampled postmortem revealed heavy growth (4+) of Staphylococcus aureus and moderate growth (2+) of viridans group Streptococcus sp.

This case is similar to 21-098 (J06251). Preliminary report distributed to veterinarians 9 Jul 21.

Demise was due to the cocci bacterial meningitis, which likely originated from the stomach, with *S. aureus* being the suspect primary pathogen as per culture. Typically, the viridans group of *Streptococcus* sp are commensals, supporting this interpretation. The hepatic and pulmonary thrombosis and myocarditis were also due to the same process. The low lymphoid follicular activity suggests the possibility of immunosuppression as a predisposing factor.

A gram stain of brain is pending and an addendum will follow; confirmation of gram positive cocci is expected.

Please contact either of us with any questions, comments or concerns.

Pathologist: CMM(gross)/RM (histo)

ADDENDUM

27 JUL 21

RM

Gram stain of brain confirms the organisms are gram positive cocci in chains and clusters.

2) We registered with Global Vet Link to prepare Certificates of Veterinary Inspection (CVIs) for future shipments. We signed up with the office of the State Veterinarian to receive regulatory updates and will use group e-mails to ensure that we continue to receive the information particularly critical for staff turnover. We implemented a procedure for annual check-ins with the State Veterinarian to confirm compliance with regulations.

3) We reported all the animals that had positive titers for Valley Fever that were shipped from Arizona to Seattle in the Washington State portal. We will report any future cases as described in the SOP mentioned in Section 1.

4) We communicate regularly with the Washington State Veterinarian to ensure that ALL reportable pathogens that our animals are exposed to are properly reported and documented according to regulations and recommendations.

Please describe the water quality assurance and control processes that are performed to analyze the water that serves as a drinking source for the breeding colony. Please confirm the presence of a filtration system or describe the processes in place that ensure potable drinking water for animals.

The water consumed by our animals in Arizona is pre-treated with low levels of chlorine and is confirmed to be clean and potable. Professional quarterly testing of our well water that supplies our facility began in 2014. There were two instances of elevated perchlorate level detection, one in 2014 and one in 2016. In 2014 this sample was taken from a storage tank and a subsequent sample from the well that provides water to the Arizona Breeding Colony was tested and confirmed to be below the trigger level for our contingency plan. In 2016, there was an elevated level of perchlorate detected and there was prompt retesting of the well. A second test determined that carryover contamination in the lab of perchlorate occurred during the initial analysis and levels were in fact below the limit that would trigger our contingency plan of installing an ion exchange (reverse osmosis) filtration system to remove contaminants. The Environmental Protection Agency (EPA) confirmed that since 2016, quarterly groundwater monitoring has not detected concentrations that exceed the trigger level.

While no data is provided, the letter states "infant mortality rates at this breeding site have exceeded 25 percent." Regarding the Arizona breeding colony, please comment on infant mortality rates from 2018 to present and note if any trends have been identified among infant mortality rates.

At the Arizona breeding colony, infant mortality was 16% in 2018, 10% in 2019, 4% in 2020, and 11% in 2021. All deceased animals undergo necropsy, and no trends related to cause of death have been identified.

Please let us know if you need additional information.

Sincerely,

(0)(6)

Joe Giffels Institutional Official Senior Associate Vice Provost for Research Administration and Integrity



Accession #<u>18-121</u> Submission Date <u>14 Mar 2018</u>

University of Washington National Primate Research Center

### DIAGNOSTIC LABORATORY NECROPSY REPORT

Requester Species	DP Mn	In Requeste	vestigato er's Phon	_	DP	Anima	il ID #	T04352	
Date14 Mar	2018	Time			_Patholo	gist	AB		
Other Tests:	Sero	D	Micro		Parasit	Πo	ther		
Other Diagnost	ic Sample	s	-		-				

Clinical History: this animal was assigned to the "Mn model development: GC infection and URT imaging by PET" protocol.

Gross Description: oviduct and fimbria from a 9 kg, 13 year old female pig tail macaque are diffusely erythematous and edematous. The right fimbria display three small peritubal adhesions. There is focal left peritubal adhesion, an adhesion between the tube and fimbria and focal hydrosalpinx with mild thickening and opacity of the ligament.

Diagnosis(es):

Multifocal peritubal adhesions with focal hydrosalpinx and ligament thickening.

Comments: adhesions and thickening of the mesosalpinx may be related to chronic inflammation. Histopathology is not requested due to lack of funding.

Pathologist AB

### DIAGNOSTIC LABORATORY NECROPSY REPORT

Accession # 18-134 Submission Date 14 Jun 18

Requester Species	DF Mm	Requester	estigator_ s Phone_		Animal	ID #	A16236	
	_	i 18 Di	ate of Nei	cropsy_	14 Jun 18	<u>3_</u> Time_	1100_Pathologist_	RM
Nutritional Co	ondition	🖾 Adequa	ate 🗆 M	arginal	D Poo	or 🗆	Obese	
Other Tests F	Required:	🗆 Sero	ШM	icro	Parasit		her	
Other Diagon	stic Sampl	es						

### **Clinical History:**

Seven year old male rhesus macaque assigned to the project "Optimization of a therapeutic HIV/SIV multi-antigen DNA vaccine". The animal was inoculated with SIV Delta B670 in Nov 16. The animal has remained clinically normal, has had 2 jejunal resections, and has unremarkable bloodwork except for slight reduction in CD4+ lymphocytes. Euthanized at end of project.

### Gross Description:

A 7 year old, approximately 10 kg, intact male with active reproductive tract, rhesus macaque is presented euthanized in good postmortem and nutritional (adequate muscling and moderately excessive adipose stores) condition. There is slight tooth wear and tartar deposition, and the integumentary and musculoskeletal systems are otherwise grossly unremarkable besides scars from previous experimental surgeries.

There are mild to moderate, multifocal adhesions of bowel to mestenery and mesentery to body wall, and the jejuncectomy sites are well-healed though there are moderately extensive fibrous adhesions of jejunum to jejunum incorporating the resection sites. Lymph nodes are generally large to extremely large, and spleen is mottled white (follicular hyperplasia). The nervous, cardiovascular, respiratory, digestive, urogenital, hemic-lymphatic and endocrine systems are otherwise grossly unremarkable.

Gross Diagnosis(es):

- 1 Mild to moderately extensive, multifocal, fibrous abdominal adhesions
- 2. Extensive, generalized lymphadenomegaly

Gross Comments:

The adhesions from past jejunectomies and other surgeries were currently clinically insignificant, and there were no significant gross findings except for generalized lymphadenopathy indicating extensive antigenic stimulation. Samples acquired as per research protocol (copy of protocol in case folder). Histology is pending on representative tissues/organs preserved in formalin. 18 Jun 18: Histology has been cancelled, and this report is final.

Pathologist\_\_\_\_RM\_\_\_\_

### DIAGNOSTIC LABORATORY NECROPSY REPORT

Species	JM Investigator SH Animal ID # A17122 Mm Requester's Phone
Date of Deat	th_23 Aug 18 Date of Necropsy 23 Aug 18 0930 _Pathologist RM
Nutritional C	ondition: 🖾 Adequate 🗆 Marginal 🖾 Poor 🖾 Obese
Other Tests	Required: 🗇 Sero 🛛 Micro 🗆 Parasit 🖓 Other
Other Diagno	ostic Samples
Type of re	eport: 🗵 Final24 Aug 18 🗆 Preliminary 🗅 Amended
Clinical Histo	ory:
vaccine' and	old rhesus macaque was assigned to the project "Probiotic use as an adjuvant in HIV d was challenged repeatedly IR with SHIV.C.CH505.375H.dCT beginning Mar 18. The emained clinically normal with unremarkable bloodwork. Euthanized at end of project.
Gross Descr	iption:
in good post	, 9.4 kg, intact male with active reproductive tract, rhesus macaque is presented euthanized mortem and nutritional (adequate muscling and adipose stores) condition. There are no ons besides mild tartar deposition on the teeth, and the integumentary system is le.
	, cardiovascular, respiratory, digestive, urogenital, endocrine, hemic-lymphatic (lymph nodes nall to moderate size) and musculoskeletal systems are otherwise grossly unremarkable.
	al Diagnosis(es): emarkable tissues/organs
Comments:	
Comments: There was n (necropsy pr	o gross evidence of significant disease. Tissues/organs acquired as per research protocol otocol in case folder). Histology not requested.

Accession # <u>18-192</u> Submission Date <u>23 Aug 18</u>

### DIAGNOSTIC LABORATORY NECROPSY REPORT

Requester Species	MO Mn	Investigator DF Animal ID # A11230 Requester's Phone	
			ologist <u>RM</u>
Nutritional Co		Adequate  Marginal  Poor  Obese	
Other Tests R Other Diagnos		Sero Micro Parasit Other	

**Clinical History:** 

This pig-tailed macaque was assigned to the project "Evaluation of SIV co-infection on ZIKV pathogenesis in pig-tailed macaques". The animal was inoculated SQ with Zika virus 4 Mar '19. The animal has remained clinically normal with unremarkable bloodwork. Euthanized at end of project

### Gross Description:

A approximately 7 kg, 10 year old, intact female with active reproductive tract, pig-tailed macaque is presented euthanized in good postmortem and nutritional (adequate adipose stores and well-muscled) condition. There is mild to moderate, multifocal alopecia and moderate tartar deposition on the teeth. Otherwise there are no significant external lesions and the integumentary and musculoskeletal systems are otherwise grossly unremarkable.

The nervous, cardiovascular, respiratory (minimal multifocal fibrous pulmonary pleural adhesions, probably due to past pulmonary mite infection as the animal is of Indonesian origin), digestive, urogenital, endocrine and hemic-lymphatic (lymph nodes small to moderate sized) systems are grossly unremarkable.

Gross Diagnosis(es):

1. Unremarkable tissues/organs

### Gross Comments:

There are no gross lesions of clinical significance. Samples acquired as per research protocol (copy of protocol in case folder), and representative tissues and organs preserved in formalin. Histology is pending (later cancelled).

Accession # 19-047 Submission Date 28 Mar 19 Histological Findings:

Final Principal Diagnosis(es):

Histology Comments:

Pathologist\_\_\_\_RM\_\_\_\_\_

### DIAGNOSTIC LABORATORY NECROPSY REPORT

Requester Species	MO Mn	Requeste	vestigator r's Phone		Animal	ID #	Z15384	e
Date of Death	24 Apr	19C	Date of Ne	cropsy	24 Apr	<u>19_</u> Time	1000 Patholo	gist <u>RM</u>
Nutritional Con	dition:	🛛 Adeq	uate 🗆 N	arginal		or 🗆 O	bese	
Other Tests R	equired:	Sero		licro	Parasit	□ Oth	er	
Other Diagnos	tic Sample	es						

Clinical History:

This animal was assigned to the protocol "Prophylactic SHIV vaccine in NHP" and was inoculated IR with SHIV in Mar '19. The animal has remained clinically normal with unremarkable bloodwork.

Gross Description:

A 3 year old, approximately 4.5 kg, intact male with inactive reproductive tract, pig-tailed macaque is presented euthanized in good postmortem and nutritional (adequate muscling and adipose stores) condition. There is minimal tartar deposition on the teeth. Otherwise there are no significant external lesions and the integumentary and musculoskeletal systems are grossly unremarkable.

The nervous, cardiovascular, respiratory, digestive, urogenital, endocrine and hemic-lymphatic (lymph nodes are moderate to large size) systems are grossly unremarkable.

Gross Diagnosis(es):

1. Unremarkable tissues/organs

Gross Comments:

Changes of significance are not present. Tissues/organs acquired as per research protocol. Histology is declined.

Pathologist RM

Accession # 19-073 Submission Date 24 Apr 19

### DIAGNOSTIC LABORATORY NECROPSY REPORT

Requester Species	MO Mn		nvestigato ter's Phone		_Animal I	D #_	Z13327	
Date of Death_	30 Apr	19	Date of N	ecropsy	230 Apr	<u>19</u> T	ime 1000 Pathologist	RM
Nutritional Con-	dition:	🖾 Ade	quate 🗆 I	Marginal		-	] Obese	
Other Tests Re	quired:	Sero		Micro	Parasit		Other	_
Other Diagnost	ic Sample	s	-					

Clinical History:

This animal was assigned to the protocol "Prophylactic SHIV vaccine in NHP" and was inoculated IR with SHIV in Mar '19. The animal has remained clinically normal with unremarkable bloodwork.

Gross Description:

A 5 year old, approximately 7.1 kg, intact female with active reproductive tract, pig-tailed macaque is presented euthanized in good postmortem and nutritional (adequate muscling and adipose stores) condition. There is minimal tartar deposition on the teeth and there are no significant external lesions and the integumentary and musculoskeletal systems are grossly unremarkable.

The nervous, cardiovascular, respiratory, digestive, urogenital, endocrine and hemic-lymphatic (lymph nodes are moderate to large size) systems are grossly unremarkable.

Gross Diagnosis(es);

1. Unremarkable tissues/organs

Gross Comments:

Changes of significance are not present. Tissues/organs acquired as per research protocol. Histology is declined.

Pathologist RM

Accession # 19-078 Submission Date 30 Apr 19

### DIAGNOSTIC LABORATORY BIOPSY REPORT

Requester	TB	Inve	estigator	TB	Animal	ID #	Z1707	1	
Species	Mfi	Requesters						_	
Date of Death	130 Ser	ot 2019_Date	of Necrop	sy <u>30 S</u>	ept 2019	Time_		Pathologist	AB
Nutritional Co	on dition;	🖾 Adequa	ate 🗆 Mar	rginal	D Poo	r 🗆	Obese		
Other Tests F	Required	Sero	🗆 Mic	no 🗆	Parasit		ther	_	
Other Diagno	stic Samp	les	_	_					
Type of repo	rt 🛛 Fina	al _30 Sept 2	2019 🛛	Prelim	inary30	) Sept	2019	C Amended	
		imal was assi Inical abriorm						f domoic acid" nremarkable.	protocol.
	Ition is sul			the second se				nutritional and ed. Other orga	

Gross Diagnosis(es): Mild pulmonary congestion

Gross Comments, tissue samples were collected per extensive research protocol. Histopathology was not requested.

Histological Findings:

Final Principal Diagnosis(es):

Histology Comments:

Accession # <u>19-264</u> Submission Date <u>30 Sept 2019</u>

Pathologist	AB	

### DIAGNOSTIC LABORATORY NECROPSY REPORT

Requester Species	DF Mm	Requester	estigator_ r's Phone_	DF	Animal	ID #	A19122		
Date of Death	_7 May 2	20 D	ate of Necr	opsy_7	May 20_T	me_093	0	Pathologist _	RM
Nutritional Con	dition	🖾 Adequ	uate 🗆 Ma	rginal		r 🗆 O	bese		
Other Tests Re	equired:	🗇 Sero	D Mi	cro 🗆	Parasit	🗆 Oth	er		_
Other Diagnos	tic Sampl	es							

Clinical History:

This rhesus macaque was assigned to the project "Prophylactic SIV Vaccines and Optimization of different Adjuvant combinations in NHP". The animal was vaccinated multiple times and then challenged IR 4X with SIV starting in Jan '20. The animal has developed moderate reduction in CD4+ lymphocytes and has remained clinically normal with otherwise unremarkable bloodwork.

### Gross Description:

A 5 year old, 8.2 kg, intact female with active reproductive tract, rhesus macaque is presented euthanized in good postmortem and nutritional (adequate muscling and abundant adipose stores) condition. There is minimal tartar deposition on the teeth, and multiple digits are missing and healed over. There are are no other significant external lesions and the integumentary system is otherwise grossly unremarkable.

The musculoskeletal, nervous, cardiovascular, respiratory, digestive, urogenital, endocrine and hemiclymphatic (lymph nodes moderate to large sized) are grossly unremarkable.

Gross Diagnosis(es):

1 Unremarkable tissues/organs

### Gross Comments;

Changes of significance are not identified at gross exam. Tissues/organs harvested as per research protocol (copy of protocol in case folder). Histology is not requested.

Accession # 20-088 Submission Date 7 May 20

Pathologist	RM

### DIAGNOSTIC LABORATORY NECROPSY REPORT

Requester Species	VN Mm	Inve Requester's	2100 0100 -	нк	_Animal	ID #	Z12209	
Date of Death	1_15 Jun 2	20_ Date of Ne	cropsy	15 Jun	20	_Time	0930_Pathologist	RM
Nutritional Co	andition:	🛛 Adequa	te 🗆 Marg	inal		e 🗆	Obese	
Other Tests F	Required:	🗆 Sero	D Micro		Parasit		her	_
Other Diagno	stic Samp	les						

**Clinical History:** 

This animal was assigned to the project "Donor Pool". The animal has remained clinically normal with unremarkable bloodwork except for recent mild to moderate neutrophila and monocytosis.

### Gross Description:

A 7 year old, 5.9 kg, intact female with active reproductive tract, rhesus macaque is presented euthanized in good postmortem and nutritional (adequate muscling and adipose stores) condition. There are no significant external lesions and the integumentary and musculoskeletal systems are grossly unremarkable besides mild tartar deposition on the teeth.

The caudal portions of both lateral ventricles of the brain are moderately dilated with moderate thinning of overlying caudal portions of the parietal and temporal lobes of cerebral cortex and similar thinning of the overlying cortex of the occipital lobe diffusely. The nervous system is otherwise grossly unremarkable.

The cardiovascular, respiratory, digestive, urogenital, endocrine and hemic-lymphatic systems are grossly unremarkable.

Gross Diagnosis(es):

1. Moderate, bilateral, caudal hydrocephalus: caudal portions of lateral ventricles

### Gross Comments:

The hydrocephalus was likely congenital/developmental, and may have resulted in behavioral/cognitive disorders. This possibly would have been difficult to detect however.

Accession # 20-114 Submission Date 15 Jun 20 There are no other significant gross lesions. Samples acquired as per research protocol. Histology is not requested.

Pathologist RM

### DIAGNOSTIC LABORATORY NECROPSY REPORT

Requester Species	DF Mm	Inv Requester	esligator_ 's Phone_	DF	Animal	ID #	A19120		
Date of Death_	_16 Jun	20 D	ate of Nec	ropsy_1	6 Jun 20	Time_0	930	Pathologist _	RM
Nutritional Con	dition:	🛛 Adequ	ate 🗆 Ma	rginal		or 🗆 (	Obese		
Other Tests Re	quired:	🗇 Sero	D Mi	cro 🗆	Parasit	□ Ot	her		
Other Diagnost	tic Samp	es							

Clinical History:

This rhesus macaque was assigned to the project "Prophylactic SIV Vaccines and Optimization of different Adjuvant combinations in NHP". The animal was vaccinated multiple times and then challenged IR 6X with SIV starting in Feb '20. The animal has remained clinically normal with unremarkable bloodwork.

Gross Description:

A 5 year old, ~7.4 kg, intact female with active reproductive tract, rhesus macaque is presented euthanized in good postmortem and nutritional (adequate muscling and adipose stores) condition. There is minimal tartar deposition on the teeth, and multiple missing digits that are healed over. There are are no other significant external lesions and the integumentary system is otherwise grossly unremarkable.

The musculoskeletal, nervous, cardiovascular, respiratory, digestive, urogenital, endocrine and hemiclymphatic (lymph nodes moderate sized) are grossly unremarkable.

Gross Diagnosis(es):

1 Unremarkable tissues/organs

Gross Comments:

Changes of significance are not identified at gross exam. Tissues/organs harvested as per research protocol (copy of protocol in case folder). Histology is not requested.

Pathologist \_\_\_\_\_RM\_\_\_\_

Accession # 20-115 Submission Date 16 Jun 20

Accession # <u>19-248</u> Submission Date <u>12 Dec 19</u>

University of Washington National Primate Research Center

### DIAGNOSTIC LABORATORY NECROPSY REPORT

Requester Species	<u>VN</u> Mm	Requester	estigator_ 's Phone_	нк	_Animal	ID #	A19109		
Date of Death	7						<u>0930</u> P	athologist_	RM
Nutritional Con	dition	🛛 Adequ	ate 🗆 Ma	arginal	D Poo	x 🗆	Obese		
Other Tests Re	equired:	Sero	D M	cro 🗆	Parasit		ther		
Other Diagnos	tic Sample	es		4					

**Clinical History:** 

This animal was assigned to the project "amfAR" and was euthanized at the end of the study. The animal has remained clinically normal with minor bloodwork abnormalities. There is a tuberculin syringe needle in the subcutis of the left lateral hip that broke off during an injection.

### Gross Description:

A 3 year old, 5.1 kg, intact female with slightly active reproductive tract, rhesus macaque is presented in good postmortem and nutritional (adequate muscling and adequate adipose stores) condition. There is mild tartar deposition on the teeth, multifocal mild to moderate alopecia, and the left lateral high has a well-healed, approximately 10cm long scar. The subcutis of the left lateral hip has a tuberculin syringe needle embedded in fibrous tissue in the subcutis. There are no other significant external lesions and the integumentary system and musculoskeletal systems are otherwise grossly unremarkable.

The respiratory, digestive, cardiovascular, nervous, urogenital, endocrine and hemic-lymphatic (lymph nodes small to moderate sized) systems are grossly unremarkable

Gross Diagnosis(es):

1. Unremarkable gross exam (besides subcutaneous foreign body)

### Gross Comments;

The subcutaneous needle was clinically insignificant. Appropriate tissues/organs preserved in formaling Samples acquired as per research protocol. Histology is pending. Histological Findings:

Sections/blocks of lymph nodes are as follows: 5 is axillary, 6 is pulmonary hilar, 7 is iliac, 8 is inguinal, 9 is mesenteric, and 10 is submandibular.

One adrenal gland has a large, chronic thrombus at the corticomedullary junction with early organization/granulation tissue formation peripherally and with early peripheral fibrosis and mild histiocytic infiltrate. Both adrenal glands also have moderate, multifocal corticomedullary calcification, and moderate, multifocal nodular cortical hyperplasia.

Stomach, small intestine and large intestine have moderate lamina propria infiltrate of/increase in eosinophils, lymphocytes, plasma cells with scattered to large numbers (large numbers in the stomach sections) of Mott cells, and macrophages. The small intestine has moderate villar blunting and fusion, and scattered tortuous crypts. Large and small intestine have mild to moderate increase in mucosal cell turnover (apoptosis). Large intestine has multifocal, superficial mucosal, adherent prolifertation of curved to colled bacterial organisms (spirochetosis) and areas of mild crypt loss. Esophagus is unremarkable. GALT is unremarkable and moderately active.

Sections of brain, pituitary gland, eye, lymph nodes (inactive to low folicular activity), spleen (low to moderate folicular activity), thymus (moderate involution), liver (minimal fatty change of hepatocytes and multifocal lymphohistiocytic aggregates), gall bladder (minimal submucosal lymphohistiocytic infiltrates), kidneys (mild diffuse membranoproliferative change of glomeruli, and multifocal interstitial lymphohistiocytic aggregates), urinary bladder, heart, aorta, lungs (mild perivascular, peribronchial and peribronchiolar lymphohistiocytic aggregates, and minimal pneumoconiosis), trachea, pancreas, salivary gland, thyroid glands, tongue, skeletal muscle, ovaries (active and with moderate numbers of calcified ova), oviducts, uterus, cervix, bone with marrow, and skin with mammary gland are unremarkable besides stated minor changes.

Final Principal Diagnosis(es):

- 1. Focal, extensive, chronic infarct; adrenal gland corticomedullary junction
- Moderate, diffuse, eosinophilic, lymphoplasmacytic and histiocytic gastro-entero-colitis with enteric villar blunting and fusion, and with extensive, multifocal, large intestinal spirochetosis
- 3. Moderate, multifocal, corticomedullary calcification: adrenal glands

### Histology Comments:

A cause of the chronic adrenal infarct is not evident. The lesion likely was clinically insignificant particularly with lack of similar lesions elsewhere. Adrenal corticomedullary calcification (diagnosis #3) is a common, idiopathic, incidental lesion in aging rhesus. It is possible that these foci of calcification initially are infarcts, but this is considered somewhat unlikely as adrenal calcification of varying degrees is commonly seen whereas infarcts are not.

The inflammatory component of diagnosis #2, which can cause diarrhea and potentially other sequelae thereof, represents typical changes in this species in this colony, and they have been previously discussed. Inflammatory changes present are consistent with food allergy/hypersensitivity/dietary intolerance/IBD. The large intestinal organisms should be considered commensals although they are potential pathogens. Please contact me if you wish to discuss these changes further.

Please contact me with any questions, comments, concerns or desired changes/additions.

Pathologist\_\_\_\_RM\_\_\_\_

### DIAGNOSTIC LABORATORY NECROPSY REPORT

Requester Species	CP Mn	_ Requester	estigator_ s Phone_	нк	Anima	ID #	Z16047		
Date of Death	29 Ja	n 20 Di	ate of Nec	ropsy_2	9 Jan 20	_Time_	0930	_Pathologist _	RM
Nutritional Con	dition:	🗵 Adequ	ate 🗆 Ma	arginal	D Po	or 🗆	Obese		
Other Tests R	equired:	🗇 Sero		cro 🗆	Parasit		ther	-	
Other Diagnos	tic Samp	es							

**Clinical History:** 

This animal was assigned to the project "UCLA CIRM". The animal received chemical marrow ablation with marrow transplantation and has remained clinically normal with unremarkable bloodwork.

Gross Description:

A 3 year old, 4.6 kg, intact male with inactive reproductive tract pig-tailed macaque is presented euthanized in good postmortem and nutritional (adequate muscling and adipose stores) condition. There are no significant external lesions and the integumentary and musculoskeletal systems are unremarkable.

The nervous, cardiovascular, respiratory, digestive, urogenital, endocrine and hemic-lymphatic (lymph nodes moderate sized, and the spleen has multifocal moderate capsular irregular indentations and mild fibrosis with mild adhesions to omentum secondary to laparoscopic biopsies) systems are unremarkable besides stated changes.

Gross Diagnosis(es):

1. Unremarkable gross exam

Gross Comments:

Samples acquired as per research protocol (copy of protocol in case folder) and representative samples of all remaining available organs acquired for histology.

Histological Findings:

Accession # 20-020 Submission Date 29 Jan 20 Sections/blocks of lymph nodes are as follows: 5 is axillary, 6 is pulmonary hilar, 7 is iliac, 8 is inguinal, 9 is mesenteric, and 10 is submandibular.

Stomach, small intestine and large intestine have moderate lamina propria infiltrate of/increase in eosinophils, lymphocytes, plasma cells, and macrophages. The small intestine has moderate villar blunting and fusion and scattered tortuous crypts, and areas of moderate to extensive goblet cell hyperplasia. Large and small intestine have moderate increase in mucosal cell turnover (apoptosis). Large intestine has near-diffuse, superficial mucosal, adherent prolifertation of curved to coiled bacterial organisms (spirochetosis). Fundic stomach has extensive spiral bacteria infection GALT is unremarkable and moderately active.

One section of lung has two small arterioles partially (one) to completely (other) occluded by macrophages and giant cells with fewer eosinophils, and the one occluded arteriole has a luminal, semicircular, translucent, slightly refractile and granular foreign object that is approximately 50 x 25 micrometers. Lungs also have mild perivascular, peribronchiolar and peribronchial lymphohistiocytic aggregates.

Sections of brain, pituitary gland, eye, lymph nodes (moderate follicular activity, and the iliac node has moderate hemosiderosis from past blood draws), spleen (moderate follicular activity and reactive endothelium), thymus (active), liver (mild lymphohistiocytic aggregates, centrilobular to midzonal hydropic hepatocellular degeneration, and lobular collapse), gall bladder, kidneys (mild diffuse membranoproliferative change of glomeruli and scattered lymphohistiocytic aggregates), urinary bladder, heart, trachea (mild submucosal lymphohistiocytic aggregates), air sac (mild submucosal lymphohistiocytic aggregates), pancreas, salivary gland (minimal multifocal lymphohistiocytic aggregates) aggregates), thyroid glands, parathyroid glands, adrenal gland, tongue (mild submucosal lymphohistiocytic aggregates), skeletal muscle, testicle (inactive), epididymis, seminal vesicle, bone with marrow, and skin with mammary teat and duct are unremarkable besides stated minor changes.

Final Principal Diagnosis(es):

- Moderate, diffuse, eosinophilic, lymphoplasmacytic and histiocytic gastro-entero-colitis with enteric villar blunting and fusion, and with extensive, near-diffuse large intestinal spirochetosis and extensive, diffuse-fundic spiral bacteria infection
- Focal, pulmonary arteriolar vascular occlusion by foreign material with mild histiocytic and eosinophilic, regional arteriolitis

Histology Comments:

The inflammatory component of diagnosis #1, which can cause diarrhea and potentially other sequelae thereof, represents typical changes in this species in this colony, and they have been previously discussed. Inflammatory changes present are consistent with food allergy/hypersensitivity/dietary intolerance/IBD. The organisms diagnosed should be considered commensals although they are potential pathogens. Please contact me if you wish to discuss these changes further.

The pulmonary arteriolar foreign material with vascular occlusion and resultant inflammation consistent with foreign-body type inflammation and regional minor hypersensitivity was a clinically insignificant lesion. It is included as a diagnosis because if large amounts of foreign material enter the pulmonary vasculature then there can be significant clinical consequences. The foreign material, as stated above, was in the vascular system and lodged in the small vessel described. Likely the material was either inadvertently injected or is a catheter fragment that embolized.

Please contact me with any questions, comments, concerns or desired changes/additions.

Palhologist	RM

### DIAGNOSTIC LABORATORY NECROPSY REPORT

Requester Species	CP Mm	Requeste	estigator 's Phone	нк	Animal	ID #	A1812	8	
Date of Death	21 De	c 20 [	Date of Necr	opsy <u>2</u>	1 Dec 20	_Time_	1100	_Pathologist _	RM
Nutritional Con	dition:	🖾 Adequ	uate 🗆 Mar	ginal		x 🗆	Obese		
Other Tests R	equired:	Sero	I Mic	io I	Parasit		ther	-	_
Other Diagnos	tic Sampl	es	_	-					

Type of report. D Final \_8 Mar 21\_\_\_ D Preliminary \_21 Dec 20\_\_ D Amended \_\_\_12 Mar 21\_\_

Clinical History:

This animal was assigned to the project "Cell and gene therapy for HIV cure" and was inoculated with SHIV in Feb 19. The animal has been clinically normal with recent unremarkable bloodwork besides slightly decreased CD4+ cell count.

Gross Description:

A 5 year old, ~6.7 kg, Intact female with active reproductive tract rhesus macaque is presented euthanized in good postmortem and nutritional (adequate muscling and adipose stores) condition. There is minimal tartar deposition on the teeth, and otherwise there are no significant external lesions and the integumentary and musculoskeletal systems are unremarkable.

The nervous, cardiovascular, respiratory, digestive, urogenital, endocrine and hemic-lymphatic (lymph nodes small sized, and the spleen has multifocal capsular irregular indentations and fibrosis secondary to laparoscopic biopsies) systems are unremarkable besides stated changes.

Gross Diagnosis(es):

1. Unremarkable tissues/organs

Gross Comments:

Samples acquired as per research protocol (copy of protocol in case folder) and representative samples of all remaining available organs acquired for histology.

Histological Findings:

Accession # 20-207 Submission Date 21 Dec 20 Sections/blocks of lymph nodes are as follows: 5 is axillary, 6 is pulmonary hilar, 7 is iliac (and sacral), 8 is inguinal (not present – deeper levels are pending), 9 is mesenteric, and 10 is submandibular.

Kidneys have mild to occasionally moderate, multifocal, interstitial lymphohistiocytic aggregates, and one kidney has a mid-cortical, radially oriented, approximately 1mm long x 0.5 mm wide lymphohistiocytic aggregate and interstitial fibrosis with effacement of a small portion of parenchyma (subclinical infarct). There also is mild diffuse membranoproliferative change of glomeruli.

Stomach, small intestine and large intestine have mild to moderate lamina propria infiltrate of/increase in eosinophils, lymphocytes, plasma cells and macrophages. The small intestine has moderate villar blunting and fusion, scattered tortuous crypts, and one section has extensive goblet cell hyperplasia. Large and small intestine have mild to moderate increase in mucosal cell turnover (apoptosis). Large intestine has diffuse, moderate to extensive, superficial mucosal, adherent prolifertation of curved to colled bacterial organisms (spirochetosis). Fundic stomach has extensive diffuse spiral bacteria infection. Esophagus is unremarkable. GALT is unremarkable and mildly to moderately active.

Sections of brain, pituitary gland, eye, lymph nodes (low follicular activity), spleen (low to moderate follicular activity and areas of mild capsular reactive fibrosis secondary to previous biopsies, reactive endothelium, and a minute focus on the capsule with granulomatous and fibrosing inflammation surrounding macrophages and giant cells with a central microscopic focus of plant material – likely a surgical gauze sponge fragment), thymus (moderately active/partly involuted), liver (minimal lobular collapse and lymphhistiocytic aggregates, and Ito cell vacuolation), gall bladder, urinary bladder, heart, aorta, lungs (mild perivascular, peribronchial and peribronchiolar lymphohistiocytic aggregates), trachea (minimal submucosal lymphohistiocytic aggregate), pancreas (mild chronic serositis), salivary gland (solitary small lymphohisticcytic aggregate), thyroid glands, parathyroid gland, adrenal gland (mild multifocal regions of calcification of corticomedullary junction and mild nodular cortical hyperplasia), tongue, skeletal muscle, oviducts, uterus, bone with marrow, and skin with mammary gland are unremarkable besides stated minor changes.

Final Principal Diagnosis(es):

- 1. Mild to moderate, multifocal, granulomatous interstitial nephritis
- Mild to moderate, diffuse, eosinophilic, lymphoplasmacytic and histiocytic gastro-entero-colitis with enteric villar blunting and fusion, and with extensive, diffuse, large intestinal spirochetosis and gastric-fundic spiral bacterial infection

### Histology Comments:

The renal lesions were subclinical and have numerous potential possible causes, including consequences of experimental manipulations.

The inflammatory component of diagnosis #2, which can cause diarrhea and potentially other sequelae thereof, represents typical changes in this species in this colony, and they have been previously discussed. Inflammatory changes present are consistent with food allergy/hypersensitivity/dietary intolerance/IBD. The bacterial organisms diagnosed should be considered commensals in my opinion. Please contact me if you wish to discuss these changes further.

Adrenal calcification (not diagnosed in this case as the lesions were mild) is a common, idiopathic, incidental, progressive process in rhesus.

Please contact me with any questions, comments, concerns or desired changes/additions.

Pathologist RM

ADDENDUM	12 MAR 21	RM

Deeper levels of the inguinal lymph node block do not identify lymph node. Additional levels will not be done to preserve the tissue in the event special procedures are desired on this node.

### DIAGNOSTIC LABORATORY NECROPSY REPORT

Requester Species	GW Mn	Requester'	estigator <u>G</u> s Phone	W Animal I	D# <u>Z1310</u>	8	
Date of Death	1 Feb	21 Dai	te of Necropsy	1 Feb 21	_Time_1030	_Pathologist _	RM
Nutritional Cor	ndition:	🛛 Adequa	ate 🗆 Margin	al 🛛 🗆 Poor	Obese		
Other Tests R	equired;	🗇 Sero	Micro	Parasit	Other		
Other Diagnos	stic Sampl	es					

Clinical History:

This animal was assigned to the project "Optimizing a model of *Mycoplasma genitalium* reproductive tract infection in female Mn". The animal was inoculated multiple times with the agent intravaginally. The animal has remained clinically normal with recently unremarkable bloodwork.

Gross Description:

A 7 year old, 9.1 kg, intact female with active reproductive tract, pig-tailed macaque is presented euthanized in good nutritional and postmortem condition. There is moderate tartar deposition on the teeth. Otherwise, there are no significant external lesions and the integumentary and musculoskeletal systems (including hip, stiffe, shoulder and elbow joints) are grossly unremarkable.

The dorsal cranial bladder wall has a large, approximately 2 cm diameter, round, mural mass that is on section tan white with central necrosis. Otherwise, the urogenital, nervous, respiratory, cardiovascular, digestive, endocrine and hemic-lymphatic systems are grossly unremarkable.

Gross Diagnosis(es):

1. Mural mass - urinary bladder - suspect leiomyoma

Gross Comments:

The urinary bladder mass was clinically silent currently, and is a suspect leiomyoma, although other lesions are possible. Samples acquired as per research protocol (copy of protocol in case folder). Limited histology of reproductive tissue, iliac lymph nodes, and the urinary bladder are pending.

Histological Findings:

Accession # 21-017 Submission Date 1 Feb 21 Sections/blocks are as follows:

- is left oviduct ampulla
   s right oviduct ampulla
   is left oviduct fimbria
   s right oviduct fimbria
   s left oviduct isthmus
   is right oviduct isthmus
   is left ovary
   s right ovary
   s right ovary
   s illosacral lymph node
   is uterus
   is cervix and distal vagina
   is proximal to mid vagina and labia
- 13 is the urinary bladder and associated mass

The urinary bladder wall mass centrally consists of necrotic debris, degenerate neutrophils and abundant monomorphic plant material (surgical gauze sponge). This is in turn surrounded by granulomatous and fibrosing inflammation with abundant similar plant material with numerous giant cells, and there is an outer wall of thick, dense, mature collagen (gossypiboma). The mass is adhered by fibrous tissue to the bladder wall, and the bladder is otherwise unremarkable besides a solitary, small lymphohistiocytic aggregate in the mid wall.

The endocervix (uterine cervix) is unremarkable, whereas the ectocervix (vaginal cervix) and distal vagina have mild to moderate, submucosal and also sometimes perivascular aggregates of lymphocytes and macrophages with fewer plasma cells, and with epithelial infiltration (exocytosis) multifocally.

Sections of the left and right ampulla (very rare round cell – lymphocyte and/or macrophage - in the submucosa), left and right fimbria (the submucosa and the wall have a minute, perivascular lymphohistiocytic aggregate, and very rare round cells elsewhere), left and right isthmus, left and right ovary (active), uterus (the mid wall has a plant fragment consistent with a fragment of gauze associated with macrophages and the serosa has mild to moderate granulomatous and fibrosing serositis – both likely from previous C-section), vagina and labia (very rare round cells including some gold-brown pigment-laden macrophages, the latter likely from past menses, and the serosa adjacent to the gossypiboma has moderate sclerosing and histiocytic to granulomatous serositis with some gold-brown pigment-laden macrophages, and these serosal changes are secondary to the presence of the gossypiboma), and illosacral lymph node (moderate follicular activity) are unremarkable besides stated changes.

Final Principal Diagnosis(es):

- 1. Urinary bladder-associated gossypiboma
- MId to moderate, multifocal, granulomatous (lymphocytic, histiocytic and plasmacytic) ectocervicitis and vaginitis

### Histology Comments:

The gossypiborna was due to a surgical gauze sponge left likely during the C-section. The lesion notably was incidental.

There are no clinically significant changes in other tissues/organs examined. There however was a subclinical cervicitis and vaginitis; although some lymphohistiocytic aggregates are typically present in adult female macaques at these sites, they were in my opinion slightly increased beyond baseline. The cause is suspect as being the experimental infection.

Please contact me with any questions, comments or concerns.

-	RM	Pathologist

Accession # 18-124 Submission Date 7 Jun 18

University of Washington National Primate Research Center

### DIAGNOSTIC LABORATORY NECROPSY REPORT

Requester Species	DF Mm	Requester	estigator_ s Phone_		Animal	ID #	A16144		
Date of Death	_	18Da ⊠Adequ			7 Jun 18		0930 Pi Obese	athologist _	RM
Other Tests F		C Sero		icro 🗆			ther		
Other Diagno	stic Sampl	es		_					

Clinical History:

Eight year old male rhesus macaque assigned to the project "Immunogenicity and protective efficacy of therapeutic SIV vaccines in NHP's". The animal was inoculated with SIV Delta B670 in Sep '16. The animal has remained clinically normal however there is marked, chronic elevation of BUN and creatinine, thrombocytopenia, anemia and hypophosphatemia. Euthanized at end of project.

Gross Description:

A 8 year old, approximately 8.5 kg, intact male with active reproductive tract, rhesus macaque is presented euthanized in good postmortem and nutritional (adequate muscling and adipose stores) condition. There is multifocal, moderate alopecia of the legs, some missing fingertips healed over, slight tooth wear and tartar deposition, and the integumentary and musculoskeletal systems are otherwise grossly unremarkable besides scars from previous experimental surgeries.

Kidneys are diffusely pale with scattered cysts. Otherwise the urogenital system is grossly unremarkable.

The spleen is greatly enlarged with military white nodules throughout. Lymph nodes throughout the body are moderate to large size. The hemic-lymphatic system is otherwise grossly unremarkable (besides adhesions noted below).

There are moderate, multifocal adhesions of bowel to mestenery and body wall, and the jejuncectomy site is well-healed though firmly adhered to adjacent jejunum and adhered to jejunal mesenteric nodes. The nervous, cardiovascular, respiratory, digestive, and endocrine systems are otherwise grossly unremarkable.

Gross Diagnosis(es):

- 1. Marked splenomegaly suspect lymphoid hyperplasia
- 2. Marked, diffuse nephropathy with moderate cystic change
- 3. Moderate, multifocal, fibrous abdominal adhesions

### Gross Comments:

Renal changes suggest chronic interstitial nephritis (likely secondary to Tenofovir administration). The splenomegaly is interpreted as being due to lymphoid hyperplasia from antigenic stimulation. The adhesions from past jejunectomies and other surgeries were currently clinically insignificant. Samples acquired as per research protocol (copy of protocol in case folder). Histology is pending on representative tissues/organs preserved in formalin.

Histological Findings:

Slides/blocks are as follows:

- 1 is pulmonary hilar lymph node
- 7 is axillary lymph node
- 8 is iliac node
- 9 is inguinal node
- 10 is mesenteric node
- 11 is retropharyngeal node
- 12 is duodenum
- 13 is ileum
- 14 is leocecal lymph node
- 15 is rectum
- 16 is bone marrow

Kidneys have moderate to extensive, diffuse, interstitial reactive and mature fibrosis with granulomatous infiltrate including lymphofollicular formation multifocally, and there is moderate to moderately extensive effacement of parenchyma. Glomeruli have moderate to extensive enlargement with membranoproliferative change and scattered sclerotic/effaced glomeruli. There is mulfocal Bowman's capsule sclerosis, hyperplasia of parietal Bowman's epithelium, and occasional glomerular synechiae. Tubules have moderate to large numbers of small to moderately large cysts with flattened epithelium, and other tubules have multifocal extensive cytoplasmic protein deposition, there is multifocal tubular degeneration and regeneration, and scattered proteinaceous casts. Urinary bladder is unremarkable.

A lymph node adjacent to the pancreas has focal, malignant transformation of lymphocytes: There is loss/effacement of lymphoid architecture by a monotonous population of medium to large lymphocytes with moderate to high mitotic index and with moderate infiltration of adjacent pancreas and adipose. Pancreas is otherwise unremarkable.

Lymph nodes have moderate to more often marked lymphofollicular reactivity, mesenteric node has peripheral sclerosing and granulomatous serositis (secondary to jejunectomies), and spleen also has marked lymphofollicular reactivity and mild, multifocal pigment deposition.

Stomach, small intestine and large intestine have mild to moderate lamina propria infiltrate of/increase in eosinophils, lymphocytes, plasma cells, and macrophages. Fundic stomach has multifocal, extensive spiral bacteria infection. The small intestine has moderate villar blunting and fusion, scattered tortuous crypts, and increase in mucosal cell turnover (apoptosis). Large intestine has multifocal, extensive, superficial, adherent proliferations of curved to coiled bacteria (spirochetosis), mild increase in mucosal cell turnover, and scattered crypt loss. There also is scattered moderate sclerosing and granulomatous serositis of the GI tract (secondary to past jejunectomies). Esophagus is unremarkable. GALT is unremarkable.

Sections of brain, pituitary gland, eye, liver (mild lobular collapse and lymphohistiocytic aggregates), gall bladder, heart (septum has a focal, moderate aggregate of lymphocytes, plasma cells and macrophages, and there are minimal similar aggregates elsewhere), aorta, lungs (mild perivascular, peribronchial and peribronchiolar lymphohistiocytic aggregates and pneumoconiosis), trachea, salivary gland (mild multifocal lymphohistiocytic aggregates), adrenal glands (mild multifocal nodular cortical hyperplasia), thyroid glands, tongue, skeletal muscle, skin with mammary gland, testis, epididymis, serminal vesicle, prostate gland and bone marrow are unremarkable.

Final Principal Diagnosis(es):

- 1. Severe, diffuse, fibrosing and granulomatous interstitial nephritis with membranoproliferative glomerulonephritis and tubular cyst formation
- 2. Lymphosarcoma "in-situ", pancreatic lymph node
- 3. Marked lymphoid hyperplasia: lymph nodes and spleen
- Mild to moderate, diffuse, eosinophilic, lymphoplasmacytic and histiocytic gastro-entero-colitis
  with enteric villar blunting and fusion, and with extensive fundic spiral bacteria infection and
- multifocal large intestinal spirochetosis

Histology Comments:

The chronic interstitial nephritis was likely due to Tenofovir administration. Moderately extensive renal compromise would have been predicted which is consistent with antemortem bloodwork.

The lymphosarcoma "in-situ" (very early and localized lymphoma) was likely due to malignant transformation of lymphocytes from reactivation of a latent herpesvirus infection (macaque homologs of EBV and KSHV) secondary to the SIV infection. This has occurred in a number of animals on this study (see 18-146 and 148; A16234 and A16149). The marked lymphoid hyperplasia present systemically (diagnosis #3) often precedes this transformation, and the lymphoid reactivity itself indicates profound antigenic stimulation likely from a variety of sources including the SIV infection and reactivation of a latent herpesvirus infection(s).

Diagnosis #4, which can cause diarrhea and potentially other sequelae thereof, represents typical changes in this species in this colony, and they have been previously discussed. Changes present are consistent with food allergy/hypersensitivity/dietary intolerance/IBD. The organisms diagnosed should be considered commensals that are potentially opportunistic pathogens. Please contact me if you wish to discuss these changes further.

Please contact me with any questions, comments, concerns or desired changes/additions.

Pathologist RM

Accession # 20-083 Submission Date 1 May 20

University of Washington National Primate Research Center

### DIAGNOSTIC LABORATORY NECROPSY REPORT

Requester Species	DF Mm	Requester	estigator_ 's Phone_	DF	Animal	10 # <u> </u>	19139	
Date of Death_	_1 May 2	20 De	ate of Neci	ropsy <u>1</u>	<u>May 20_</u> T	ime_0930	Patholog	ist <u>RM</u>
Nutritional Con	dition;	🛛 Adequ	iate 🗆 Ma	arginal		ar 🗆 Of	bese	
Other Tests Re	quired:	🗆 Sero	D M	icro 🗆	Parasit	🗆 Othe	r	
Other Diagnost	tic Sampl	es						

Clinical History:

This rhesus macaque was assigned to the project "Prophylactic SIV Vaccines and Optimization of different Adjuvant combinations in NHP". The animal was vaccinated multiple times and then chailenged IR twice with SIV in Jan '20. The animal has remained clinically normal with unremarkable bloodwork.

### Gross Description:

A 5 year old, 7.7 kg, intact male with active reproductive tract, rhesus macaque is presented euthanized in good postmortem and nutritional (adequate muscling and adipose stores) condition. Both pinnae are missing and healed over, and multiple digits are missing as well and healed over. There is mild tartar deposition on the teeth. Otherwise, there are are no significant external lesions and the integumentary system is grossly unremarkable.

The musculoskeletal, nervous, cardiovascular, respiratory, digestive, urogenital, endocrine and hemiclymphatic (lymph nodes moderate to moderately large sized) are grossly unremarkable.

Gross Diagnosis(es):

1 Unremarkable tissues/organs

Gross Comments:

Changes of significance are not identified at gross exam. Tissues/organs harvested as per research protocol (copy of protocol in case folder). Histology is not requested.

Pathologist \_\_\_\_\_RM\_\_\_\_

### DIAGNOSTIC LABORATORY NECROPSY REPORT

Requester Species	DF Mm	_ Requester	estigator 's Phone	DF	_Animal	ID # <u>A1</u>	9118	
Date of Death_	_13 May	20 <u> </u>	ate of Nec	ropsy_1	3 May 20	_Time_093	<u>Pathologist</u>	RM
Nutritional Con	dition	🛛 Adequ	ate 🗆 Mar	ginal	D Poo	or 🗆 Obe	se	
Other Tests Re	quired:	🗆 Sero	D Mic	ro 🗆	Parasit	D Other_		
Other Diagnost	tic Sampl	es						

Clinical History:

This rhesus macaque was assigned to the project "Prophylactic SIV Vaccines and Optimization of different Adjuvant combinations in NHP". The animal was vaccinated multiple times and then challenged IR 2X with SIV in Feb '20. The animal has remained clinically normal with unremarkable bloodwork.

### Gross Description:

A 5 year old, 7.7 kg, intact female with active reproductive tract, rhesus macaque is presented euthanized in good postmortem and nutritional (adequate muscling and adipose stores) condition. There is minimal tartar deposition on the teeth, numerous digits are missing and healed over, and both pinnae are mostly missing and healed over. There are are no other significant external lesions and the integumentary system is otherwise grossly unremarkable.

The musculoskeletal, nervous, cardiovascular, respiratory, digestive, urogenital, endocrine (adrenal glands have multifocal moderate calcification) and hemic-lymphatic (lymph nodes moderate to large sized) are grossly unremarkable.

Gross Diagnosis(es):

1. Unremarkable tissues/organs

### Gross Comments;

Changes of significance are not identified at gross exam. Tissues/organs harvested as per research protocol (copy of protocol in case folder). Histology is not requested.

Accession # 20-095 Submission Date 13 May 20

Palhologist	RM

### DIAGNOSTIC LABORATORY NECROPSY REPORT

Requester Species	DF Mm	Inv Requester	estigator 's Phone	DF	_Animal	ID #	A19138		
Date of Death	_14 May	20C	ate of Necr	opsy_1	4 May 20	_Time_(	0930	Pathologist _	RM
Nutritional Co	ndition	🛛 Adequ	ate 🗆 Mar	ginal	Poo	r 🗆 (	Obese		
Other Tests R	equired:	🗆 Sero	D Mic	ro 🗆	Parasit	□ Ot	her		
Other Diagnos	stic Samp	es							

**Clinical History:** 

This rhesus macaque was assigned to the project "Prophylactic SIV Vaccines and Optimization of different Adjuvant combinations in NHP". The animal was vaccinated multiple times and then challenged IR 4X with SIV beginning in Jan 20. The animal has remained clinically normal with unremarkable bloodwork besides intermittent mild thrombocytopenia.

### Gross Description:

A 5 year old, 9.1 kg, intact male with active reproductive tract, rhesus macaque is presented euthanized in good postmortem and nutritional (adequate muscling and adipose stores) condition. There is mild tartar deposition on the teeth, multiple missing digits that are healed over, and the left pinnae is partially missing and healed over. There are are no other significant external lesions and the integumentary system is otherwise grossly unremarkable.

The musculoskeletal, nervous, cardiovascular, respiratory, digestive, urogenital, endocrine and hemiclymphatic (lymph nodes moderate to very large sized – submandibular nodes are very large) are grossly unremarkable.

Gross Diagnosis(es):

1 Unremarkable tissues/organs

Gross Comments:

Changes of significance are not identified at gross exam. Tissues/organs harvested as per research protocol (copy of protocol in case folder). Histology is not requested.

Accession # 20-097 Submission Date 14 May 20

Pathologist\_ RM

### DIAGNOSTIC LABORATORY NECROPSY REPORT

Requester Species	DF Mm	Investigator <u>DF</u> Animal ID # <u>A19135</u> Requester's Phone	
Date of Death	2		1
Nutritional Cor	dition	🛛 Adequate 🗆 Marginal 🔅 🗆 Poor 🔅 Obese	
Other Tests R	equired:	□ Sero □ Micro □ Parasit □ Other	
Other Diagnos	tic Sample	es	

Clinical History:

This rhesus macaque was assigned to the project "Prophylactic SIV Vaccines and Optimization of different Adjuvant combinations in NHP". The animal was vaccinated multiple times and then challenged IR 6X with SIV starting in Feb '20. The animal has remained clinically normal with unremarkable bloodwork besides thrombocytopenia and monocytosis.

### Gross Description:

A 6 year old, 11.0 kg, intact male with active reproductive tract, rhesus macaque is presented euthanized in good postmortem and nutritional (adequate muscling and adipose stores) condition. There is minimal tartar deposition on the teeth, and the left pinnae is mostly missing and healed over. Otherwise, there are are no significant external lesions and the integumentary system is otherwise grossly unremarkable.

The caudal-distal-mid regions of both caudal lung lobes each have an approximately 2x1x1 cm deep purple, firm focus (infarcts). A large artery in the middle of the right caudal lung lobe has a suspect partially occlusive thrombus. The respiratory system is otherwise grossly unremarkable.

The musculoskeletal, nervous, cardiovascular, digestive, urogenital, endocrine and hemic-lymphatic (lymph nodes generally moderate sized) are grossly unremarkable.

Gross Diagnosis(es):

 Moderate, chronic, bilateral pulmonary infarcts: bilateral caudal lung lobes; with suspect pulmonary thrombus

Gross Comments:

Accession # 20-108 Submission Date 4 Jun 20 The pulmonary changes suggest the syndrome of "proliferative-occlusive pulmonary arteriopathy with thrombosis and infarction". Histology is required to confirm/further elucidate; please inform me if histology is desired.

Otherwise, changes of significance are not identified at gross exam. Tissues/organs harvested as per research protocol (copy of protocol in case folder). Histology is not requested.

### Histological Findings:

Multiple sections of lungs and large airways reveal moderate numbers of medium sized to large arteries and arterioles with partial to complete luminal occlusion by irregular nodules of mixed smooth muscle and fibrous to occasionally mucinous connective tissue; the connective tissue is mostly mature but also reactive. These lesions contain mild granulomatous infiltrate with some macrophages containing goldbrown pigment (hemosiderin from past hemorrhage), and occluded vessels have small areas of luminal recanalization. A moderate sized peripheral alveolar infarct has interstitial to effacing fibrosis that is mixed reactive and mature/long-standing, there is moderate granulomatous infiltrate with moderate numbers of pigment laden macrophages in remaining alveoli, moderate multifocal regions of type II pneumocyte hyperplasia, and the pleura has moderate fibrosis and proliferation of reactive granulation tissue with mesothelial hyperplasia.

There also is minimal peribronchial, peribronchiolar, and perivascular lymphohistiocytic aggregates and pneumoconiosis.

### Final Principal Diagnosis(es):

 Moderate to occlusive, multifocal, arteriolar and arterial, nodular, smooth muscle and connective tissue proliferations with chronic infarction and vascular recanalization: "Proliferative-occlusive pulmonary arteriopathy with infarction"

### Histology Comments:

As suspected at gross exam, the pulmonary lesions are consistent with the syndrome "Proliferativeocclusive pulmonary arteriopathy with thrombosis and infarction". This syndrome is secondary to the SIV infection, the syndrome is virus strain-related with some strains having very high incidence though others have moderate to low incidence, and the pathogenesis is poorly understood. The most common clinicopathologic abnormality associated with the syndrome is chronic thrombocytopenia, which this animal had. Sudden death can occur with large, acute infarcts. Overall, lesions in this animal were moderate and clinically silent.

Please contact me with any questions, comments or concerns.

Pathologist \_\_\_\_ RM\_\_\_\_

### DIAGNOSTIC LABORATORY NECROPSY REPORT

Requester Species	DF Mm	Requester	estigator s Phone	DF	Animal	ID #	A19130		
Date of Death	2				J <u>un 20_</u> Tin		<u>30</u> Path clogis	stR	М
Other Tests R		Sero	ate 🗆 Ma				Obese ther		
Other Diagno	stic Sampl	es		-					
Type of re	port I F	nal 4 Jun	20	DP	reliminary		D Am	ended	

**Clinical History:** 

This rhesus macaque was assigned to the project "Prophylactic SIV Vaccines and Optimization of different Adjuvant combinations in NHP". The animal was vaccinated multiple times and then challenged IR 8X with SIV starting in Jan '20. The animal has remained clinically normal with unremarkable bloodwork.

### Gross Description:

A 4 year old, 6.3 kg, intact female with active reproductive tract, rhesus macaque is presented euthanized in good postmortem and nutritional (adequate muscling and adipose stores) condition. There is minimal tartar deposition on the teeth, most of the left pinnae is missing and healed over, and there are multiple missing digits that are healed over. Otherwise, there are are no significant external lesions and the integumentary system is otherwise grossly unremarkable.

The musculoskeletal, nervous, cardiovascular, respiratory, digestive, urogenital, endocrine and hemiclymphatic (lymph nodes generally moderate sized) are grossly unremarkable.

Gross Diagnosis(es):

1. Unremarkable tissues/organs

### Gross Comments;

Changes of significance are not identified at gross exam. Tissues/organs harvested as per research protocol (copy of protocol in case folder). Histology is not requested.

Accession # 20-107 Submission Date 4 Jun 20

Pathologist	RM

### DIAGNOSTIC LABORATORY NECROPSY REPORT

Requester Species	CP Mm	Requester	estigator_ 's Phone_	нк	Anima	i id #	A15108	3	
Date of Death				A 9	2 Jun 20	_Time_	0930	_Pathologist _	RM
Nutritional Con	dition;	🛛 Adequ	ate 🗆 Ma	arginal	D Po	or 🗆	Obese		
Other Tests Re	equired:	🗆 Sero		cro 🗌	Parasit		ther		_
Other Diagnos	tic Samp	es		_					

**Clinical History:** 

This animal was assigned to the project "Kean SHIV Reservoir". The animal was challenged with SHIV 1157ipd3N4 in Nov '17 and has recently been clinically normal with mostly unremarkable bloodwork (slight decrease in CD4+ lymphocytes).

### Gross Description:

A 10 year cld, ~9 kg, intact female with active reproductive tract rhesus macaque is presented euthanized in good postmortem and nutritional (adequate muscling and overly abundant adipose stores) condition. There are no significant external lesions besides mild tartar deposition on teeth, 3 distal portions of digits on the right hand that are healed over, and partially missing pinnae that are healed over, and the integumentary and musculoskeletal systems are otherwise unremarkable.

There are mild to moderate, multifocal, firm, while (fibrous) adhesions of visceral pleura of lungs to parietal pleura of the chest wall. The respiratory system is otherwise grossly unremarkable.

The nervous, cardiovascular, digestive, urogenital, endocrine and hemic-lymphatic (lymph nodes small to very small sized, and the spleen is also small and has multifocal capsular irregular indentations and fibrosis with mild adhesions to omentum secondary to laparoscopic biopsies) systems are unremarkable besides stated changes.

Gross Diagnosis(es):

1. Mild, multifocal, fibrous pleural adhesions

Gross Comments:

Accession # 20-125 Submission Date 25 Jun 20 The fibrous pleural adhesions were clinically insignificant, and likely from past lung mite infection while in the country of origin. Samples acquired as per research protocol (copy of protocol in case folder) and representative samples of all remaining available organs acquired for histology.

### Histological Findings:

Sections/blocks of lymph nodes are as follows: 5 is axillary, 6 is pulmonary hilar, 7 is iliac, 8 is inguinal, 9 is mesenteric, and 10 is submandibular. Lymph nodes have slight activity, hilar nodes have moderate pigment deposition, and mesenteric and submandibular nodes are very small fragments.

Stomach, small intestine and large intestine have mild to moderate lamina propria infiltrate of/increase in eosinophils, lymphocytes, plasma cells, and macrophages. The small intestine has moderate villar blunting and fusion and scattered tortuous crypts, and areas of extensive goblet cell hyperplasia. Large and small intestine have mild increase in mucosal cell tumover (apoptosis). Large intestine has multifocal, extensive, superficial mucosal, adherent prolifertation of curved to coiled bacterial organisms (spirochetosis). Fundic stomach has extensive spiral bacteria infection. GALT is unremarkable.

Sections of brain, pituitary gland (focal small lymphohistiocytic aggregate), eye, spleen (slight to moderate follicular activity and mild multifocal capsular chronic inflammation secondary to previous biopsies), liver (diffuse Ito cell vacuolation, minimal lobular collapse and lymphohistiocytic aggregates), kidneys (mild to moderate diffuse membranoproliferative change of glomeruli), urinary bladder, heart (mild steatosis and minimal megalo- and dyskaryosis), aorta, lungs (mild perivascular, peribronchial and peribronchiolar lymphohistiocytic aggregates and pneumoconiosis), trachea (focal submucosal lymphohistiocytic aggregate), pancreas, salivary gland (focal mild lymphohistiocytic aggregate), thyroid glands, adrenal gland (moderate, multifocal calcification of corticomedullary region), tongue, skeletal muscle, oviducts, uterus, bone with marrow, and skin with mammary gland are unremarkable besides stated minor changes.

Final Principal Diagnosis(es):

- Mild to moderate, diffuse, eosinophilic, lymphoplasmacytic and histiocytic gastro-entero-colitis with enteric villar blunting and fusion, and with extensive, multifocal large intestinal spirochetosis and diffuse-fundic gastric spiral bacteria infection
- 2. Moderate, multifocal calcification of corticomedullary junction: adrenal gland

### Histology Comments:

The inflammatory component of diagnosis #1, which can cause diarrhea and potentially other sequelae thereof, represents typical changes in this species in this colony, and they have been previously discussed. Inflammatory changes present are consistent with food allergy/hypersensitivity/dietary intolerance/IBD. The organisms diagnosed should be considered commensals although they are potential pathogens. Please contact me if you wish to discuss these changes further.

Adrenal conticomedullary calcification is a common, idiopathic, incidental lesion in rhesus macaques.

Please contact me with any questions, comments, concerns or desired changes/additions.

Pathologist RM

### DIAGNOSTIC LABORATORY NECROPSY REPORT

Requester Species	CP Mm	_ Requester	esligator_ s Phone_	нк	Anima	ID #	A15106	3	
	_			A 75				_Pathologist _	RM
Nutritional Col	ndition:	🛛 Adequ	ate 🗆 Ma	arginal	D Po	or 🗆	Obese		
Other Tests R	equired:	🗆 Sero	D M	icro 🗌	Parasit		ther		
Other Diagnos	tic Sampl	es							

Clinical History:

This animal was assigned to the project "Kean SHIV Reservoir". The animal was challenged with SHIV 1157ipd3N4 in Nov 17 and has recently been clinically normal with unremarkable bloodwork.

### Gross Description:

A 11 year cld, ~7.4 kg, intact female with active reproductive tract rhesus macaque is presented euthanized in good postmortem and nutritional (adequate muscling and adipose stores) condition. There are no significant external lesions (mild tartar deposition on teeth, and portions of both pinnae are missing and healed over) and the integumentary and musculoskeletal systems are unremarkable.

There are mild to moderate, multifocal, firm, white (fibrous) adhesions of visceral pleura of lungs to parietal pleura of the chest wall. The respiratory system is otherwise grossly unremarkable.

The nervous, cardiovascular, digestive, urogenital, endocrine and hemic-lymphatic (lymph nodes small sized, and the spleen has multifocal capsular irregular indentations and fibrosis with mild adhesions to omentum secondary to laparoscopic biopsies) systems are unremarkable besides stated changes.

Gross Diagnosis(es):

1. Mild to moderate, multifocal, fibrous pleural adhesions

### Gross Comments:

The fibrous pleural adhesions were clinically insignificant, and likely from past lung mite infection while in the country of origin. Samples acquired as per research protocol (copy of protocol in case folder) and representative samples of all remaining available organs acquired for histology.

Accession # 20-121 Submission Date 22 Jun 20

### Histological Findings:

Sections/blocks of lymph nodes are as follows: 5 is axillary, 6 is pulmonary hilar, 7 is iliac, 8 is inguinal, 9 is mesenteric, and 10 is submandibular.

Stomach, small intestine and large intestine have mild to moderate lamina propria infiltrate of/increase in eosinophils, lymphocytes, plasma cells, and macrophages. The small intestine has moderate villar blunting and fusion and scattered tortuous crypts, and areas of extensive goblet cell hyperplasia. Large and small intestine have mild to moderate increase in mucosal cell turnover (apoptosis). Large intestine has multifocal, extensive, superficial mucosal, adherent prolifertation of curved to coiled bacterial organisms (spirochetosis). GALT is unremarkable.

An axillary lymph node has 3 microgranulomas. Lymph nodes have slight to moderate activity, the hilar nodes have moderate pigment deposition, and a iliac node has moderate hemosiderosis (secondary to femoral blood draws).

Liver has mild to moderate, diffuse deposition of gold-brown pigment in Kuppfer cells (hemosiderosis). There also are minimal, multifocal lymphohistiocytic aggregates. Gall bladder is unremarkable.

Uterus has mild, multifocal aggregates of endometrial glands in the superficial to mid muscularis (adenomyosis). Oviducts are unremarkable.

Sections of brain, pituitary gland, eye, spleen (slight follicular activity and mild follicular amyloidosis), thymus (residual), kidneys (mild diffuse membranoproliferative change of glomeruli and rare interstitital lymphohistiocytic aggregates), urinary bladder, heart (mild steatosis, megalo- and dyskaryosis, and rare small lymphohistiocytic aggregates), aorta, lungs (mild perivascular, peribronchial and peribronchiolar lymphohistiocytic aggregates and pneumoconiosis, and regions of agoal congestion), trachea, pancreas, salivary gland (multifocal minimal lymphohistiocytic aggregates), thyroid glands, adrenal gland (mild, multifocal calcification of corticomedullary region), tongue, skeletal muscle, bone with marrow, and skin with mammary gland are unremarkable besides stated minor changes.

### Final Principal Diagnosis(es):

- Mild to moderate, diffuse, eosinophilic, lymphoplasmacytic and histiocytic gastro-entero-colitis with enteric villar blunting and fusion, and with extensive, multifocal large intestinal spirochetosis
- 2. Mild, multiple, microgranulomas: axillary lymph node
- 3. Mild to moderate, diffuse, hepatic hemosiderosis
- 4. Mild, multifocal adenomyosis

### Histology Comments:

The inflammatory component of diagnosis #1, which can cause diarrhea and potentially other sequelae thereof, represents typical changes in this species in this colony, and they have been previously discussed. Inflammatory changes present are consistent with food allergy/hypersensitivity/dietary intolerance/IBD. The large intestinal organism diagnosed should be considered commensals although they are potential pathogens. Please contact me if you wish to discuss these changes further.

The axillary microgranulomas are idiopathic and have many possible causes including consequences of past node biopsies. The lesions were clinically insignificant. A special stain for mycobacteria is pending and an addendum will follow. The hepatic hemosiderosis also was clinically insignificant, and as in past similar cases likely secondary to iron supplementation.

Adenomyosis (and endometriosis) is very common in rhesus, the lesion can impede fertitility, and is a precursor lesion to endometriosis. Lesions in this animal were early.

Please contact me with any questions, comments, concerns or desired changes/additions.

Pathologist RM

ADDENDUM 11 DEC 20 RM

Fite's acid fast stain of the axillary microgranulomas is negative.

### DIAGNOSTIC LABORATORY NECROPSY REPORT

Requester Species	Colony Mn	Investigator <u>Colony</u> Animal ID # <u>Z18047</u> Requester's Phone	
Date of Deati	1_ 21 Feb 18	3 Date of Necropsy 21 Feb 18 Time Pathologi	stNIRC
Nutritional Co	andition:	Adequate 🗆 Marginal 🔅 Poor 🔅 Obese	
Other Tests F	Required:	🗇 Sero 🔲 Micro 🗇 Parasit 🖾 Other	_
Other Diagno	stic Sample	s	
	d, 600 gm, fe	s Findings: emale, from dam Z13123 from SPF colony at NIRC. Found dead god body condition, and severe, multicentric (head, chest, abdome	
Histological F	indings:		
Lungs have n	nassive, mul	ticentric, acute hemorrhage.	
		nodes, thymus. liver with gall bladder, heart, kidneys, Gi tract an emarkable besides autolysis.	d pancreas,

Final Principal Diagnosis(es):

1. Massive, multicentric, acute trauma/hemorrhage

Histology Comments:

Demise was due to conspecific trauma as per gross and histological findings.

Please contact me with any questions, comments or concerns.

Pathologist RM

Accession # <u>18-056</u> Submission Date <u>6 Mar 18</u>

Accession # <u>18-247</u> Submission Date <u>31 Oct 18</u>

University of Washington National Primate Research Center

### DIAGNOSTIC LABORATORY NECROPSY REPORT

 Requester
 Colony
 Investigator
 Colony
 Animal ID #
 Z18198

 Species
 MN
 Requester's Phone
 (206) 616-0501

Date of Death 10/30	18 Date of	Necropsy	10/30/18	Time	0900	Pathologist _	CMM

Nutritional Condition: 🛛 Adequate 🗆 Marginal 🔅 Poor 🖾 Obese

Other Tests Required: Sero Micro Parasit Other

Other Diagnostic Samples

Type of report: S Final 10 Dec 18 Preliminary Gross Amended

Clinical History:

1 day old male infant was discovered in group enclosure when Animal Husbandry and Veterinary Services staff arrived at the colony that morning. This was the fourth infant from this dam (K06192). All previous births (2014, 2015, 2016) were unremarkable and had viable births.

### Gross Description:

Examined is a 0.41kg, male pig-tail macaque in adequate body condition. On external examination there was an ~1 mm puncture wound in the medial canthus area of the left eye with bruising visibible in the right eyelid, over the nasal bridge and under both eyes. The left eye appeared dark in color and neither the iris nor pupil were visible. The right eye appeared cloudy. There were superficial scratches present on the right cheek. An ~0.5 mm puncture was present in the hard palate immediately caudal to the front middle incisor area. The left maxilla was freely moveable between middle left incisor area and the left canine tooth area. No other external abnormalities were detected.

The organs of the abdominal cavity were autolyzed. No digesta was present in the stomach. The lungs were a pale tan color with red mottling. All lung fields floated when placed in formalin.

There was extensive subcutaneous hemorrhage over the entire skull and all skull plates were freely moveable. There was an ~2 mm fracture in the right frontal plate running diagonally from the fontanele area towards the temple area. There was extensive hemorrhage over all areas of the brain and the brain was friable.

Gross Diagnosis(es):

1. Trauma

Gross Comments:

Histopathology is pending.

Histological Findings.

Besides moderate to extensive autolysis (as noted grossly) sections of brain, thymus, spleen, lymph node, liver, gall bladder, heart, adipose (adequate), kidneys, lungs (inflated and with moderate, multifocal, deep aspiration of amniotic cells and debris), skin, muscle, and GI tract are unremarkable.

Final Principal Diagnosis(es): 1. Acute, severe, cranial trauma

Histology Comments:

As per gross findings, death was due to cagemate trauma. The pulmonary aspiration suggests dystocia which could have resulted in a relatively weak infant. There was no other evidence of disease in sections examined although autolysis impedes microscopic evaluation.

Please contact either of us with any questions, comments or concerns.

Pathologist CMM (gross)/RM (histo)

### DIAGNOSTIC LABORATORY NECROPSY REPORT

Requester Species	Colony Mn	Requester	estigator <u>Col</u> s Phone	ony Anima	I ID # <u>Z182</u>	229	
Date of Death	1		Necropsy <u>25</u> ate 🗆 Margin		Time	Pathologist	NIRC
Other Tests R	Required:	Sero	D Micro	🗆 Parasit	□ Other_		_
Other Diagno	stic Sample	es .					

Clinical History and Gross Findings:

One day old, 350 gm, male, from dam Z13036 from SPF colony at NIRC. Found abandoned by dam 24 Dec, brought to nursery, and found dead the next day. Necropsy findings were puncture wound of right caudolateral thorax/cranial abdomen with moderate subcutaneous, peri-renal and abdominal hemorrhage.

Histological Findings:

One kidney (described above) has moderate peri-renal hemorrhage and fibrin deposition with large numbers of mixed bacteria, and also some plant material and a few white blood cells.

Sections of spleen, lymph nodes, thymus, liver, heart, lungs (mild deep aspiration of amniotic cells and debris), adipose (adequate), GI tract and pancreas, muscle, and skin with umbilicus are unremarkable.

Final Principal Diagnosis(es):

 Traumatic puncture wound of right caudolateral thorax (gross diagnosis) with peri-renal hemorrhage and fibrin containing mixed bacteria and plant material

Histology Comments:

Based upon history and gross and histological findings, proximal cause of demise is suspect as being due to inadequate nursing with resultant hypoglycemia. However, the (probable) bite wound with intraabdominal introduction of mixed bacteria would have resulted in serious clinical signs if the animal had not died.

Please contact me with any questions, comments or concerns.

Accession # 19-006 Submission Date 8 Jan 19

Pathologist BM.

Accession # 19-012 Submission Date 18 Jan 19

University of Washington National Primate Research Center

### DIAGNOSTIC LABORATORY NECROPSY REPORT

Requester Species	CMM Mn	Requester's	stigator_ Phone_	Colony 60501	_Animal	ID #	Z19005	
Date of Death_	1/12/19	Date	of Necro	psy <u>1/12/1</u>	19 Time_	1600	_Peth clogist	CMM
Nutritional Con	dition:	🗆 Adequa	ite X Mai	rginal		x 🗆	Obese	
Other Tests Re	quired:	Sero		cro 🗆	Parasit		ther	
Other Diagnost	ic Sample	s						

**Clinical History:** 

Infant was found dead in the enclosure. A moderate amount of blood was present, smeared on the perch and with numerous droplets beneath the perch.

Infant born 1/10/19 to Dam Z14320 in AA112. This is a new breeding group of young animals (5-6yo), and this was the first birth in the enclosure.

### Gross Description:

A 0.50 kg (BCS 2/5) 3-day old male Pigtail macaque is presented for necropsy. Externally there are signs of trauma to the right skull. There are 2 side-by-side round (~2.5 cm diameter) areas of full-thickness skin missing from the right side of the head with a thin isthmus of skin between them. Bone underlying the most rostral lesion is missing in an abstract jagged shape (~1.5 cm in diameter at largest area). The brain is visible through the hole and parts of it seem to be missing.

Upon internal examination, the lungs float and appear subjectively to be a yellowish color. The sagittal suture line and the right coronal suture line are fractured. The underlying meninges are mildly hemorrhagic. The right mid-cerebrum in severely indented (possibly missing). The brain stem appeared hemorrhagic. When the brain was removed from the skull, the right cerebral hemisphere fell apart and broke into pieces.

Gross Diagnosis(es):

1. Trauma to the right skull/brain

Histological Findings:

Brain has moderate, multifocal, acute meningeal hemorrhage,

Sections of liver, gall bladder, thymus, spleen, lymph nodes, adipose (adequate), pancreas, heart, kidneys, lungs (focal small discrete alveolar pyogranulomatous infiltrate), and skin and deeper tissue at umbilicus (moderate, focal, regional, discrete chronic-active and ulcerative dermatitis, cellulitis and omphalitis with peripheral tissue having no lesions) are unremarkable besides stated minor changes.

Final Principal Diagnosis(es):

 Severe, acute, cranial trauma (gross diagnosis) with histologic multifocal, moderate, acute meningeal hemorrhage

Histology Comments:

As per history, gross findings and histology, demise was due to severe, acute, cranial trauma from a cagemate. For clarity, the umbilical inflammation was typical/within normal limits for a neonate.

Please contact either of us with any questions, comments or concerns.

Pathologist CMM (gross)/RM (histo)

Accession # <u>19-132</u> Submission Date <u>21 Jun 19</u>

University of Washington National Primate Research Center

### DIAGNOSTIC LABORATORY NECROPSY REPORT

Requester Species	Colony Mn	Requester		ony_Animal	ID #	
Date of Death	21 Jun	19 D	ate of Necropsy	21 Jun 1	19_Time_1130_Pathologist_	KG/CE
Nutritional Con	dition:	🗵 Adequ	iate 🗆 Marginal		r 🗋 Obese	
Other Tests Re	equired:	🗆 Sero	🗆 Micro	Parasit	Other	
Other Diagnos	tic Sample	s				

**Clinical History:** 

Z19169 (currently assigned to "Breeding") was born via natural birth on the evening of 6/16/2019 to a dam (A12255) that was previously assigned to the Adams project but was removed from study due to femoral catheter complications. The dam accepted the infant immediately and the infant was observed to be nursing and appeared healthy on cage side observation. On 6/17 and 6/18, the dam was noted to be intermittently laying down in the cage and on the afternoon of the 6/17, she pulled the infant off of her and refused to let the infant nurse. The dam was sedated for an exam and the infant was placed in the nursery. At that time it was suspected that the dam was uncomfortable due to a blocked mammary duct and possible non-infectious mastitis. Culture of the mammary milk was later confirmed to be negative for microorganisms. The blockage was resolved by stripping the teat and the dam was started on analgesia and antibiotics. The dam was still observed to be occasionally laying down on 6/19 and 6/20, but overall had improved. She was sedated on 6/20 for repeat exam and determined to have weakness and a small hernia of her body wall, which was subsequently repaired. On 6/21, the dam was recovering very well, so a reintroduction between the dam and infant was attempted. Upon placing the infant in the cage, the dam bit the infant's head several times before the infant could be removed from the dam.

The infant on initial veterinary exam was very pale with prolong CRT (~2-3 seconds). Heart rate was ~140 bpm and respiratory rate was >80 brpm. SPO2 varies from 75-95%. A large soft swelling was immediately identified on the cranium (right side > left side) and multiple skull bones appeared to be fractured on palpation of the skin on the cranium, which was intact. The swelling increased in size over the next 5 minutes and red bruising was noted to be forming on both upper eyelids. Intravenous catheter placement was attempted several times, but unsuccessful. Severe hypotension and hypovolemic shock was suspected. Due to grave prognosis, humane euthanasia was elected. The animal was deeply anesthetized with high dose ketamine and dexmeditomidine. Intracardiac administration of euthasol was attempted but unsuccessful, so intrathoracic euthasol was administered.

Gross Description:

A 5 day old, male, 620g pig-tailed macaque is presented euthanized for necropsy in adequate nutritional and good postmortem condition. There is severe, subcutaneous hemorrhage of the cranium (right side > left side), numerous complete skull fractures with several fractured bone pieces penetrating into the cerebral cortical tissue (right side > left) and cerebral cortical tissue protruding through various holes in the skull. There is approximately 5mm thick of the most superficial layers of the cerebral cortex partially transected away from the remaining deeper cerebral cortex, resulting in a macerated appearing flap. There also is severe diffuse subdural hemorrhage. There is a 1 cm deep laceration just distal to the right ischial callosity with muscle exposure and partial laceration of the muscle. There is a 2mm puncture wound on the left caudolateral chest that was full thickness through the skin but did not penetrate the muscle. Otherwise, the nervous, cardiovascular, respiratory, digestive, urogenital, endocrine, hemic-lymphatic, integumentary and musculoskeletal systems are grossly unremarkable.

### Gross Diagnosis(es):

1. Massive, multicentric, acute, dam-induced trauma/bite wounds with skull fractures and eviscerated and lacerated cerebrum

### Gross Comments:

Demise was due to dam-induced bite wounds. The entire body is preserved in formalin, although histology will not be performed. Please contact either of us with any questions, comments or concerns.

Pathologist KG/CE

University of Washington National Primate Research Center

### DIAGNOSTIC LABORATORY NECROPSY REPORT

Requester Species	Colony Mn	Investigator Colony Animal ID # Z19256 Requester's Phone
Date of Deati	n <u>6 Oct 19</u>	Date of Necropsy_6 Oct 19_TimePethologistNIRC
Nutritional Co	ondition:	☑ Adequate □ Marginal □ Poor □ Obese
Other Tests F	Required:	□ Sero □ Micro □ Parasit □ Other
Other Diagno	stic Sample	es
300 gm male	from unkno	own dam (dam not listed in ARMS) found dead with a crushed skull.
Histological F	indings:	
Sections of ly	mph node, unremarkal	spleen, thymus, adipose (adequate), liver, gall bladder, kidneys, heart and lungs ble.
(initaled) are		

Histology Comments:

Inflated lungs indicate a live birth, and the gross findings are consistent with cagemate trauma resulting in demise.

Please contact me with any questions, comments or concerns.

Pathologist RM

Accession # 19-230 Submission Date 4 Nov 19

University of Washington National Primate Research Center

### DIAGNOSTIC LABORATORY NECROPSY REPORT

Requester Species	DJ Mn	Requester	estigator_ s Phone_	Colony	_Anima	al ID #	Z19278	
Date of Death	27 Jan2	020 Date of N	ecropsy	27 Jan	2020	_Time_	2:30pm Pathologist	AB
Nutritional Co	ndition;	🖾 Adequ	ate 🗆 Ma	rginal		or 🗆	Obese	
Other Tests R	Required:	🗇 Sero		⊡ ore	Parasit		ther	
Other Diagno	stic Same	les						

Clinical History: this animal was assigned to the "breeding colony". She was euthanized due to trauma.

Gross Description: a .75 kg, 1.5 month old female pig tail macaque in good nutritional and post mortem condition is submitted. There is an open approximately 3 cm linear dorsal head wound, with penetration of skull bone fragments into the brain at the rostral aspect of the wound. Upon opening the skull, there is hemorrhage along the entire right frontal and prefrontal lobes, with mild extension across mid line into the left surface of the frontal lobe. Hemorrhage extends into the brain parenchyma approximately 1 cm along the right frontal lobe. There is mild retrobulbar hemorrhage and mild edema of the right periorbital tissues. Other organs systems are unremarkable.

### Gross Diagnosis(es):

Dorsal skull laceration and fractures with moderate meningeal, frontal lobe and mild retrobulbar hemorrhage and brain injury.

Gross Comments: injuries were severe and involved the brain parenchyma.

Final Principal Diagnosis(es):

 Dorsal skull laceration and fractures with moderate meningeal, frontal lobe and mild retrobulbar hemorrhage and mild periorbital edema.

Comments: post mortem examination is consistent with clinical interpretation of severe head trauma with brain injury.

Accession # 20-023 Submission Date 27 Jan 2020



Accession # 20-184 Submission Date 19 Oct 20

University of Washington National Primate Research Center

### DIAGNOSTIC LABORATORY NECROPSY REPORT

Date of Death_1	0/14/2020	Date of Ne	cropsy_10/14/2	020_Time	1328	_Pathologist _	AF	_
Nutritional Condit	ion:	Adequate	🗵 Marginal	D Poor	🗆 Obese			

Other Tests Required: Sero Micro Parasit Other\_

Other Diagnostic Samples

Type of report: S Final \_11 Dec 20 Preliminary Gross Gross Amended

### **Clinical History:**

Z20176 (ear tattoos "R-Y") was found deceased on dam (Z13067) in enclosure at ~0930 of 14Oct2020. Infant was immediately removed from dam and placed into refrigerator prior to necropsy. Infant is 2 weeks old and was clinically WNL at time of new infant exam 09Oct2020. This is the dam's second infantthe previous was euthanized due to poor condition at almost 10 months of age. PE of the dam at time of infant removal was unremarkable aside from mildly swollen mammary glands.

### Gross Description:

Examined is a 0.41 kg, intact, 12-day-old, male pig-tail macaque in marginal body condition (BCS 2/5). Externally, there is moderate green-purple-grey discoloration of the integument over the thorax and abdomen. The right occipital bone has ~4x1.5 cm defect palpable under the skin. There is severe bruising of the brow above the eyes and severe peri-ocular bruising OD. There is ~1.5 cm, linear, full-thickness wound on the left side of the face ventral to the eye with black margins- suspect post-mortem trauma. There is ~3x1.5 cm full-thickness wound on the ventral neck with severe soft tissue damage (including portions of the trachea missing) and with black, dry margins- suspect post-mortem trauma. The tip of the tongue is clamped between the jaws and the tip is contused. The right and left hands and forearms are moderately covered in dried blood. The left testicle is hemiated through the left inguinal region with no bruising of surrounding tissue- suspect post-mortem trauma. There is mild fecal staining around the perineum. There is moderate to severe autolysis present.

Thoracic cavity: No free fluid is found in the thoracic cavity and the diaphragm is intact. The lungs appear WNL and all sections of collected lung float in formalin. The heart appears normal in size and no clotted blood present within the chambers. No abnormalities are noted of the valves within the heart.

Abdominal cavity: No free fluid is present in the abdominal cavity. The liver appears normal in size and is normal in coloration; the texture is mildly friable. The galibladder is minimally distended and intact. The spleen is mildly friable in texture but normal in color and size. Both kidneys are normal in size and color and are moderately friable. The adrenal glands are difficult to visualize due to the severity of autolysis present- cassette is labeled with suspect portions of each adrenal. The urinary bladder is completely

empty of urine. The GI tract is moderately to severely friable and gas distended diffusely. The stomach is adequately sized and contains minimal amounts digesta. There is minimal digesta present throughout the length of the GI tract. The intestinal mucosa coloration ranges from pink to dark grey intermittently along the entire length- suspect coloration abnormalities are due to post-mortem changes. The left testicle is black and dry due to being herniated post-mortem, the remainder of the reproductive tract appears grossly normal.

Skull: A section of skull from the right cranium defect is found in the SQ space over the left hemisphere of the cranium. The parietal bone is completely separated at the sagittal suture line. The brain has a diffuse, severe hematoma present within the cranial space and through the meninges bilaterally. The right hemisphere of the cerebrum is severely damaged and separated from the left side prior to removal. There is a hematoma present over the left hemisphere of the cerebrum but the tissues otherwise appear undamaged. The cerebellum is collected separately due to the severity of brain damage and appears grossly normal. The pituitary appears WNL.

Gross Diagnosis(es):

1. Skull fracture with cerebral damage and subdural hematoma

### Gross Comments:

The severity of autolysis may affect the histologic assessment of tissues. Suspect pre-mortern, blunt trauma as cause for the skull fracture and demise.

### Histological Findings:

Tissues/organs have moderate to extensive autolysis impeding evaluation and identification. Brain notably is relatively well preserved and has moderate, multifocal, acute meningeal and parenchymal hemorrhage.

Sections of lymph node, spleen, adipose (adequate), GI tract, liver, gall bladder, lungs, kidneys, heart and skin with muscle are unremarkable besides moderate to extensive autolysis.

### Final Principal Diagnosis(es):

 Skull fracture with cerebral damage and subdural hemorrhage (gross diagnosis) and with histologic moderate, multifocal, cerebral, meningeal to parenchymal hemorrhage

Histology Comments:

Although autolysis precludes accurate evaluation and sometimes even identification of many tissues/organs, histology provides further support of cranial trauma as cause of death.

Please contact either of us with any questions, comments or concerns.

Pathologist AF (gross)/RM (histo)

Accession # 21-110 Submission Date 2 Jul 21

University of Washington National Primate Research Center

### DIAGNOSTIC LABORATORY NECROPSY REPORT

Requester Species	Colony MN		stigator <u>Colo</u> Phone <u>(</u> 2	ny Animal 06) 606-0501		
Date of Death	06/30/2	021 Date of M	vecropsy_06/	30/2021_Time	1300 Pathologis	stCMM
Nutritional Con	ndition:	Adequate	Marginal	X Poor	🗆 Obese	
Other Tests R	equired:	C Sero	□ Micro	Parasit	Other	
Other Diagnos	stic Samp	es_Swab of v	entricle for b	acterial culture		-
Type of repo	nt: 🗆 Fina	al _13 Jul 21	[] Preli	minary Gr	ross 🛛 🖾 Ame	ended 27 Jul 21

### **Clinical History:**

Z20164 was reported on the evening of 6/29 for being slow and uncoordinated in the group enclosure. The animal was immediately moved to the hospital and TX commenced (fluids, steroids, antibiotics, nutritional support). The following morning, the animal was hunched with moderate dehydrated and labored respirations in the hospital cage; clinical treatment commenced with SQ fluids and additional antibiotics. No abnormalities were detected in thoracic auscultation. An hour later, the animal was noted for lateral recumbency in the hospital cage with pale mucous membranes. Emergency treatment commenced with IV fluids/steroids/potassium, IM iron, PO glucose, gavaged nutrition, and active warming. The animal remained in lateral recumbency with an elevated respiratory rate (~60bpm) and mid harsh lung sounds that were attributed to the respiratory pattern. Heart rate and rhythm were WNL. Monitoring/warming commenced for ~2 hours during which mucous membrane color improved and the animal was responsive to stimuli. At ~1145 the animal stopped breathing and the heart stopped beating.

### Gross Description:

Examined is a 1.63 kg, 0.8 year old, intact female pigtail macaque in poor body condition (BCS 2/5). Externally there is an IV catheter present in the right saphenous vein.

Thoracic cavity: No free fluid is found in the thoracic cavity and the diaphragm is intact. The lungs appear grossly normal. There is a small amount of free slightly hemorrhagic fluid present in the pericardial sac. There is an ~1-1.5 cm dark lesion at the apex of the heart.

Abdominal cavity. There is no free fluid in the abdominal cavity. The surface of the spleen has sporadic pitting with a small pale <2mm nodular lesion at the free edge. There is a moderately hemorrhagic area present at the junction of the pylorus and the duodenum. There are pale rib imprints present on the surface of multiple liver lobes. There is moderate gas distension of the cecum and jejunum. The digestive tract is full of liquid digesta (yellow in cranial part, greenish in caudal tract). The reproductive tract appears grossly normal.

Skull: The brain and pituitary appear grossly normal; remainder of the tissues in the head and skull appear grossly normal.

### Gross Diagnosis(es).

1. Hepatic edema

### Histological Findings:

Brain has severe, multifocal fibrinosuppurative to pyogranulomatous infiltrate of leptomeninges with multifocal, copious, cocci bacterial proliferation; bacteria are in clusters and chains.

One section of stomach has moderate numbers of occlusive to near-occlusive, submucosal fibrinosuppurative thrombi with early organization. Another section of stomach has areas of florid cocci bacterial proliferation in crypts. Other sections of stomach, and sections of small and large intestine are unremarkable besides autolysis and mild to moderate, typical, lamina propria infiltrate of/increase in lymphocytes, plasma cells, macrophages and eosinophils.

Liver has moderate numbers of partially occlusive fibrinous thrombi with early organization in medium sized veins. Liver also has mild, multifocal, periportal lymphohisticcytic aggregates, and gall bladder is unremarkable besides autolysis. Sections of lung have few thrombi as per liver.

The heart interventricular septum has a focal, small region of myocellular necrosis with infiltrate of neutrophils, macrophages and lymphocytes. Other sections of heart are unremarkable.

Sections of lymph nodes and spleen (low follicular activity and spleen has reactive endothelium). pancreas, thyroid gland, skin with mammary gland, and muscle are unremarkable.

Final Principal Diagnosis(es):

- Severe, multifocal, fibrinosuppurative to pyogranulomatous leptomeningitis associate with copious cocci bacteria
- Severe, multifocal, submucosal, fibrinosuppurative (septic), venous thrombosis with early organization, and associated with regional, copious, crypt, cocci bacterial proliferation: stomach
- Moderate, multifocal, partially occlusive, hepatic and pulmonary, venous thrombosis with early organization
- 4. Focal, moderate, necrotizing and pyogranulomatous myocarditis
- 5. Low follicular activity: lymph nodes and spleen

### Histology Comments:

Microbiology of heart blood swab sampled postmortem revealed heavy growth (4+) of Staphylococcus aureus and moderate growth (2+) of viridans group Streptococcus sp.

This case is similar to 21-098 (J06251). Preliminary report distributed to veterinarians 9 Jul 21.

Demise was due to the cocci bacterial meningitis, which likely originated from the stomach, with *S. aureus* being the suspect primary pathogen as per culture. Typically, the viridans group of *Streptococcus* sp are commensals, supporting this interpretation. The hepatic and pulmonary thrombosis and myocarditis were also due to the same process. The low lymphoid follicular activity suggests the possibility of immunosuppression as a predisposing factor.

A gram stain of brain is pending and an addendum will follow; confirmation of gram positive cocci is expected.

Please contact either of us with any questions, comments or concerns.

Pathologist: CMM(gross)/RM (histo)

ADDENDUM

27 JUL 21

RM

Gram stain of brain confirms the organisms are gram positive cocci in chains and clusters.

Accession # 21-066 Submission Date 11 May 21

University of Washington National Primate Research Center

### DIAGNOSTIC LABORATORY NECROPSY REPORT

Date of Death 05/07/2021	Date of Necropsy	05/07/2021_T	ime_0830	Pathologist	AF
--------------------------	------------------	--------------	----------	-------------	----

Nutritional Condition: X Adequate 🗆 Marginal Poor 🗆 Obese

Other Tests Required: Sero Micro Parasit Other\_

Other Diagnostic Samples

Type of report: S Final 18 May 21 Preliminary Gross Amended

**Clinical History:** 

Z21065 was found in the enclosure with the male grabbing the infant from the dam and biting the infant. Upon immediate removal from group, the infant was noted with skull fracture and euthanasia was elected via heavy sedation and intracardiac injection. Necropsy was performed immediately following euthanasia.

Gross Description:

Examined is a 315g, 20 day old, intact, female pigtail macaque in good body condition (BCS 3/5). Externally, the skull plates are highly mobile and deformed on the dorsal aspect of the skull, slightly more pronounced on the left side of midline. There is moderate bruising on the brow and over the eyelids OU. There is a single abrasion present of the right side of the nose. Mild autolysis present.

Thoracic cevity: The diaphragm is intact and there is no free fluid in the thoracic cevity. The cranial aspects of the left and right lung fields have focal hematomas present from the intracardiac injection. All sections of collected lung float in formalin. The remainder of the respiratory system is otherwise grossly unremarkable. The heart appears normal in size.

Abdominal cavity: No free fluid is present in the abdominal cavity. The reproductive tract appears grossly normal. The stomach and intestinal tract have adequate amounts of normal digesta present. Liver, kidney, spleen, and remainder of abdominal organs all appear grossly WNL.

Skull. The skull plates are deformed into a concave shape and are highly mobile. There is a hematoma and brain tissue present subcutaneously. There are fractures present bilaterally at the temporal lobe areas that extend through the frontal and parietal skull plates. There is an intracranial hematoma present within the fracture site. There is complete destruction of the left cerebral hemisphere and partial destruction of the right cerebral hemisphere. There is minimal identifiable cerebellum tissue present. The intact portion of right cerebral hemisphere and pituitary gland are collected. The entire skull bones are collected (2 sections).

Gross Diagnosis(es):

1 Acute, severe, skull fractures with hemorrhage and brain avuision

Gross Comments:

Demise was due to cranial trauma. Histology pending

Histological Findings:

Sections of brain have moderate to extensive, multifocal, acute hemorrhage with regions of disruption/fragmentation of parenchyma.

Sections of lymph nodes, thymus, spleen, adipose (adequate), liver, gall bladder, heart, kidneys, lungs, skin, skeletal muscle, GI tract and pancreas are unremarkable.

Final Principal Diagnosis(es):

 Acute, severe, skull fractures with hemorrhage and brain avulsion (gross diagnosis) and with histologic, moderate to extensive, multifocal, acute brain hemorrhage with parenchymal disruption

Histology Comments:

Histology supports gross interpretations.

Please contact either of us with any questions, comments or concerns.

Pathologist AF (cross)/RM (histo)

Accession # 21-109 Submission Date 29 Jun 21

University of Washington National Primate Research Center

### DIAGNOSTIC LABORATORY NECROPSY REPORT

Date of Death,	06/29/2021	Date of	Necropsy	06/29/2021	Time 1100	Pathologist	CMM
					3 C C C C C C C C C C C C C C C C C C C		

Nutritional Condition: Adequate X Marginal Poor 

Obese

Other Tests Required: Sero Micro Parasit Other\_

Other Diagnostic Samples \_

Type of report: I Final \_7 Jul 21\_\_\_ I Preliminary \_\_\_ Gross\_\_\_ I Amended

**Clinical History:** 

Z21111 was born overnight/early morning on 6/28-29. The infant was noted as deceased during morning checks (~630AM). This was the Dam's (Z16008) first pregnancy/birth.

Gross Description:

Examined is a 380g, intact male pigtail macaque in marginal condition (BCS 2-2.5/5). Externally, there is moderate bruising to the genitals (penis/scrotum) with superficial scratches scattered sporadically in the area. There is a full thickness puncture to the right inguinal area. The majority of the tail is missing and there is a strip of desiccated hard tissue ~5cm in length remaining. There are several full thickness lacerations/punctures to the perianal area. D1 of the left foot is missing with severe bruising of D2-5 present over the metatarsals. The right foot is missing D2-5 with bite marks on the plants surface of the foot, the ankle and the caudal lower leg. There is moderate edema of the remaining right foot. There are small superficial abrasions to the right cheek and nose.

Thoracic cavity: The diaphragm is intact and there is no free fluid in the thoracic cavity. The lungs were a lite pink color with diffuse mottling and all sections floated in formalin. The heart appears normal in size.

Abdominal cavity: No free fluid is present in the abdominal cavity. The reproductive tract appears grossly normal. The stomach is empty with no evidence of nursing and the upper small intestine has moderate gas distension and is pale in coloration. The remainder of abdominal organs all appear grossly WNL.

Gross Diagnosis(es):

1. Perimortem trauma

Histological Findings:

Sections of spleen (congested), lymph nodes, liver (congested), gall bladder, heart, kidneys, lungs (inflated), GI tract and pancreas, skin with umbilicus, muscle, testicle, and epididymis (extensive acute hemorrhage) are histologically unremarkable besides autolysis and stated changes.

Final Principal Diagnosis(es):

 Neonatal death: hemorrhage, edema, abrasions and bite wounds (gross and histology) indicating trauma, empty stomach (gross) indicating hypoalimentation with hypoglycemia

Histology Comments:

Gross and histologic findings indicate cage mate induced trauma as cause of death. Lack of nursing (empty stomach) with resultant hypoglycemia could have predisposed via infant being weak or alternatively could have been the primary problem.

Please contact either of us with any questions, comments or concerns.

Pathologist CMM (gross)/RM (histo)

University of Washington National Primate Research Center

### DIAGNOSTIC LABORATORY NECROPSY REPORT

Requester Species	Colony Mn	Investigator Requester's Phone	Colony Animal I	D #	
Date of Death	1_29 Nov 2	21_ Date of Necropsy_	30 Nov 21_Time	1000 Pethologist	RM
Nutritional Co	ndition:	🛛 Adequate 🗆 Ma	rginal 📃 Poor	Obese	
Other Tests F	Required:	🗆 Sero 🔲 Mic	ro 🗆 Parasit	Other	
Other Diagno culture	stic Sample	esMicrobiology swa 	bs of heart blood ar	nd stomach fluid be	eing held for possible

Type of report: I Final \_30 Nov 21 \_\_\_ I Preliminary \_\_\_ I Amended

Clinical History

Neonate born 29 Nov from dam Z16020 found DIC 30 Nov.

Gross Description:

A neonatal, female, 483 gm pig-tailed macaque is presented dead in good postmortem and adequate nutritional condition. There are numerous puncture wounds to the dorsum of the head and face with fracture of the frontal bone and mild hemorrhage in/around the frontal cortex, and a puncture wound through a fractured mandible. Eyes are missing. There are no other significant external lesions and the integumentary and muculoskeletal systems are otherwise grossly unremarkable.

Lungs float in formalin and the stomach contains blood tinged fluid. Otherwise, the nervous, cardiovascular, respiratory, digestive, urogenital, endocrine and hemic-lymphatic systems are grossly unremarkable.

Gross Diagnosis(es):

1. Extensive, multicentric-cranial, acute maternal-induced trauma

Gross Comments:

This neonate was a live birth as per lung aeration, and demise was due to maternal trauma. Appropriate tissues/organs preserved in formalin. Histology will not be performed as the dam is clinically normal and unless the dam has health issues. Likewise swabs for possible microbiology are being held refrigerated.

Please contact me with any questions, comments or concerns.

Accession # 21-168 Submission Date 30 Nov 21

Pathologist\_\_\_RM\_



### Inspection Report

University Of Washington Box 357160 Seattle, WA 98195

Customer ID: 1016

Certificate: 91-R-0001

Site: 002 UNIVERSITY OF WASHINGTON

Type ROUTINE INSPECTION Date Aug 01-2014

### 2,33 (b) (2)

### ATTENDING VETERINARIAN AND ADEQUATE VETERINARY CARE.

\*\*\*On May 2, 2013, a 1-month old male pig-tailed macaque (ID #213068) along with its mother, were introduced to their assigned breeding group following a 2 day protected contact period when the infant was attacked. Approximately 15-20 minutes after open contact was established, the single adult male of the group attacked the infant. The infant sustained extensive trauma and was euthanized by the veterinarian.

In a separate breeding group, on May 30, 2013, a 6-month old male pig-tailed macaque (ID #Z13090), was attacked by the adult male in its group. That animal (ID #Z13080), subsequently died from its injuries. In another separate incident on June 12, 2013, a 9-month old lemale pig-tailed macaque (ID #Z12341) was attacked by an adult male, through mash contact and was euthanized by the vetorinarian.

Following the May 2nd attack, the veterinarian notified the facility behavioral management group of the incident. The veterinarian and the behavioral group also discussed the temperament and behavioral history of the male that was involved in the May 2nd attack. There were no subsequent dam/infant pairs placed with the male involved in the May 2nd attack. Following the May 30th attack, all males were removed from breeding groups until new group assignments and behavioral assessments were complete. Mesh contact remained following the May 30th attack, as to not completely disrupt the groups.

It is common for males, including male primates, to attack and kill young offspring of their species (known as infanticide). Knowing this behavior (as stated by the facility) and that it was occurring at the facility, it is the veterinarian's and the facility's responsibility to prevent this behavior and any subsequent injuries. Preventative action should have been taken following the May 2nd attack, before the attacks on May 30th and June 12th. The facility has implemented changes in their group housing policy. After June 12, 2013, young primates are no longer housed with adult males, in order to prevent future attacks.

An inspection was started on 7/14/14 and finished on 8/1/14 to review animal enclosures and animal medical records.

Prepared By:	AARON RHY		
an to and manyabeling a set	AARON RHYNER, VMO	USDA, APHIS, Animal Care	Date:
Title:	VETERINARY MEDICAL OFFI	CER Inspector 6077	Feb-11-2015
Received By:	(b)(6),(	Date:	
Title: 22-04155_	_000227	Page 1 of 2	Feb-11-2015 Obtained by Rise for Animals

Inspection Report Explanation: http://www.aphis.usda.gov/animal\_welfare/downloads/IR\_Explanation.pdf



### Inspection Report

Etill interview was conducted on-etile with the valeringrian on 8/7/14.

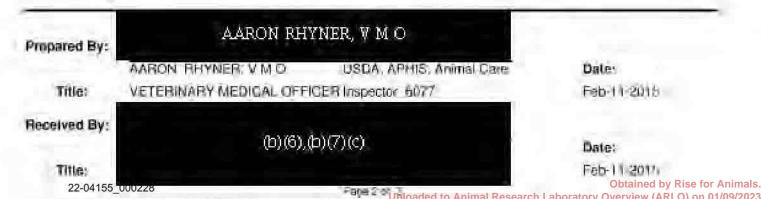

Inspection Report Explanation: http://www.aphis.usda.gov/animal\_welfare/downloads/IR\_Explanation.pdf